have significantly shortened the duration of the symptoms is not known.

## Stewart Siu-Wa Chan\* and King Cheung Ng\*

\*The Chinese University of Hong Kong, Hong Kong

#### References

- Vila J, Ruiz J, Gallardo F, Vargas M, Soler L, Figueras MJ, et al. *Aeromonas* spp. and traveler's diarrhea: clinical features and antimicrobial resistance. Emerg Infect Dis [serial online]. 2003 May [accessed on July 3, 2003]. Available from: http://www.cdc. govncidod/EID/vol9no5/02-0451.htm
- Chan SSW, Ng KC, Lyon DJ, Cheung WL, Cheng AFB, Rainer TH. Acute bacterial gastroenteritis: a study of adult patients with positive stool cultures treated in the emergency department. Emerg Med J. 2003;20:335–8.
- Ng KC, Chan SSW, Lyon DJ, Cheung WL, Cheng FB, Rainer TH. Acute bacterial gastroenteritis in adult patients treated in the emergency department of a regional hospital. The Fifth Annual Scientific Meeting of the Hong Kong Society for Infectious Diseases, March 31, 2001; Hong Kong. Abstract (Free Papers): 23.
- Chan SSW, Ng KC, Lyon DJ, Cheung WL, Rainer TH. Empiric antibiotics for acute infectious diarrhoea. The Hong Kong Practitioner. 2001; 23:430–7.
- Murray PR, Baron EJ, Jorgensen JH, Pfaller MA, Yolken RH. Manual of clinical microbiology. 8th ed. Washington: ASM Press; 2003.

Address for correspondence: Stewart Chan, Accident and Emergency Department, Prince of Wales Hospital, 30-32 Ngan Shing Street, Shatin NT, Hong Kong; fax: 852-2337-3226; email: saukau@netvigator.com

# Trichinella papuae in Saltwater Crocodiles (Crocodylus porosus) of Papua New Guinea

To the Editor: Until 1995, reptiles

were not known to be hosts of *Trichinella*; however, in that year *Trichinella* was detected in 40% of farm-raised crocodiles (*Crocodylus niloticus*) in Zimbabwe. These crocodiles were infected with a new species, *T. zimbabwensis*, which was experimentally infective in mammals, including primates (1).

The infection of reptiles with *Trichinella* species that are potentially infective for humans has become more important since demand for the meat of crocodiles, caimans, and alligators has increased in many areas of the world. This trend has resulted in the development of national breeding programs in more than 30 countries in North, Central, and South America; Africa; Asia; and Australia (2), which generated an income of approximately \$60 million in 1998 (3).

In 1999 in Papua New Guinea, wild and domestic pigs infected with a new species, *T. papuae*, were found (4,5); this new species was capable of completing its life cycle in reptiles that were infected experimentally (6). *Trichinella* infection has also been found in farm-raised saltwater crocodiles (*C. porosus*) in Papua New Guinea, where a national program for crocodile meat and skin products exists.

Papua New Guinea has one crocodile breeding farm that processes approximately 6,000 animals per year. Following the discovery of Trichinella-infected crocodiles in Zimbabwe, the Australian government requested that Papua New Guinea conduct Trichinella testing on the crocodile meat exported to Australia. Muscle samples from crocodiles were digested by pepsin and HCl solution according to the standard technique (7). When available, approximately 100 larvae from each infected crocodile were given by mouth to laboratory rats, and 10-20 larvae were stored in 90% ethyl alcohol for molecular identification. Multiplex polymerase chain reaction

(PCR) was used to characterize the larvae, according to a published protocol (8). The primer set oTsr1 and oTsr4 was used to amplify the expansion segment V of the large subunit ribosomal RNA (9). The larvae of all Trichinella reference strains were used as controls. PCR products were gel-purified and directly sequenced by using the same primers as those used for PCR amplification. All sequences were aligned by using the Clustal W program from OMIGA 2.0 (Accelrys, San Diego, CA). Final alignment of the expansion segment V sequences was performed manually so microsatellites could be compared.

Muscle samples from 118 saltwater crocodiles (46 farm-born, 71 wildborn and farm-raised, and 1 killed in the wild near the Bensbach River) were tested. All samples from the farm-born crocodiles were negative for Trichinella. Of the samples from the 72 wild-born crocodiles (including the 1 killed in the wild), 16 (22.2%) were positive for Trichinella larvae, with an average of 7 larvae/g in the biceps. All of the infected crocodiles originated in the Kikori area (Figure). The prevalence of Trichinella infection in crocodiles from this area was 32.0% (16/50). Samples from the remaining 21 wildborn and farm-raised crocodiles, and the 1 killed in the wild, were negative for Trichinella. These crocodiles originated in nine different locations (Figure).

PCR analysis showed that the parasites belonged to T. papuae. However, the crocodile isolates differed from the reference strain of this species by the deletion of a TG dinucleotide and by a single base mutation (G vs. A) in the expansion segment V sequence. Testing for Trichinella in crocodile been conducted meat has in Zimbabwe and Papua New Guinea only, and infected crocodiles have been found in both countries. Crocodiles in other parts of the world are also likely to be infected. Since

### LETTERS

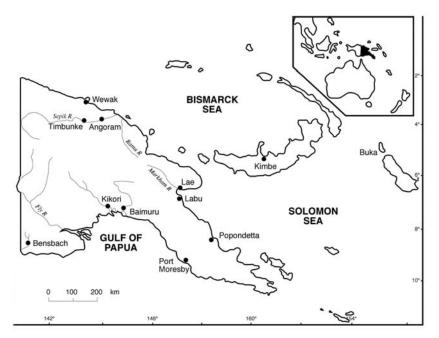

Figure. Papua New Guinea showing the areas of origin of the 72 wild-born saltwater crocodiles (*Crocodylus porosus*): 1 each from Baimuru, Angoram, Timbunke, Kimbe, Bensbach River, and Buka; 2 from Labu; 7 from Wewak; 7 from Popondetta; and 50 from Kikori.

both T. zimbabwensis and T. papuae infection can develop in reptiles and mammals, eating crocodile meat is a risk. In one region of Papua New Guinea, a high percentage of the local human population had anti-Trichinella antibodies (10). Moreover, the risk for human infection may be rising, given the increased marketing of meat from crocodiles, caimans, and alligators in many parts of the world (2). The meat of other carnivorous reptiles, although consumed in very few areas, may also represent a source of infection, as suggested by the large number of larvae of both T. papuae and T. zimbabwensis in the muscles of experimentally infected monitor lizards (6).

The presence of a TG dinucleotide in the expansion segment V sequence could be a useful marker for tracing the region of origin of infected meat. The infected crocodiles, all of which were born in the wild, likely acquired infection before they arrived on the farm, since none of the farm-born crocodiles was infected. In Zimbabwe, the source of infection was the *Trichinella*-infected crocodile meat that had been fed to the other crocodiles; the farm in Papua New Guinea does not engage in this practice, which would explain why none of its farm-born animals was infected.

This study shows the importance of implementing measures to prevent the spread of Trichinella infection. For instance, since both T. papuae and T. zimbabwensis can be easily transmitted from crocodiles to mammals, the discarded parts of crocodiles should be properly destroyed to avoid transmission to synanthropic animals, and the waste products should not be fed to domestic animals, unless the products are frozen or cooked before use. Crocodile-breeding farms should adopt the artificial digestion method used in many countries to screen pigs for Trichinella infection (7). Freezing crocodile meat, as practiced in Papua New Guinea, can also prevent infection because freezing destroys T. papuae and T. zimbabwensis larvae in muscles (1,4). By contrast, salting, drying, smoking, or preserving crocodile meat in brine will not destroy trichinellae; these curing methods are not standardized, and the survival of *Trichinella* larvae can depend on factors such as salt concentration, moisture, and temperature (7). Similarly, crocodile meat is frequently vacuum sealed, and the *Trichinella* larvae can retain their infectivity for several months in this environment (7).

## Acknowledgments

We thank Marco Amati and Columba Awui for their technical support and the staff of the Mainland Holdings Crocodile Farm for their cooperation.

The work in Rome was funded in part by the European Union and, in part by the Italian Ministry of Health. The work in Papua New Guinea was supported through the National Agriculture Quarantine and Inspection Authority.

# Edoardo Pozio,\* Ifor L. Owen,† Gianluca Marucci,\* and Giuseppe La Rosa\*

\*Istituto Superiore di Sanità, Rome, Italy; and †National Agriculture Quarantine and Inspection Authority, Port Moresby, Papua New Guinea

### References

- Pozio E, Foggin CM, Marucci G, La Rosa G, Sacchi L, Corona S, et al. *Trichinella zimbabwensis* n.sp. (Nematoda), a new non-encapsulated species from crocodiles (*Crocodylus niloticus*) in Zimbabwe also infecting mammals. Int J Parasitol. 2002;32:1787–99.
- Hutton J, Webb G. Crocodiles: legal trade snaps back. In: Oldfield S, editor. The trade in wildlife. Regulation for conservation. London: Earthscan Publications Ltd; 2003. p. 108–20.
- Love G, Langenkamp D. Other species, crocodiles. In: Australian aquaculture. Industry profiles for selected species. Abare eReport 03.8, Abareconomics 2003. p. 122–125. Available from: www.abare. gov.au/research/fisheries/aquaculture/ Crocodiles.pdf
- Pozio E, Owen IL, La Rosa G, Sacchi L, Rossi P, Corona S. *Trichinella papuae* n. sp. (Nematoda), a new non-encapsulated species from domestic and sylvatic swine of Papua New Guinea. Int J Parasitol. 1999;29:1825–39.

- Owen IL, Sims LD, Wigglesworth MC, Puana I. Trichinellosis in Papua New Guinea. Aust Vet J. 2000;78:698–701.
- Pozio E, Marucci G, Casulli A, Sacchi L, Mukaratirwa S, Foggin CM, et al. *Trichinella papuae* and *Trichinella zimbabwensis* induce infection in experimentally infected varans, caimans, pythons and turtles. Parasitology. 2004;128:333–42.
- Gamble HR, Bessonov AS, Cuperlovic K, Gajadhar AA, van Knapen F, Noeckler K, et al. International Commission on Trichinellosis: recommendations on methods for the control of *Trichinella* in domestic and wild animals intended for human consumption. Vet Parasitol. 2000;93: 393–408.
- Pozio E, La Rosa G. PCR-derived methods for the identification of *Trichinella* parasites from animal and human samples. Methods Mol Biol. 2003;216:299–309.
- 9. Zarlenga DS, Dame JB. The identification and characterization of a break within the large subunit ribosomal RNA of *Trichinella spiralis*: comparison of gap sequences within the genus. Mol Biochem Parasitol. 1992;51:281–90.
- Owen IL, Pozio E, Tamburrini A, Danaya RT, Bruschi F, Gomez Morales MA. Focus of human trichinellosis in Papua New Guinea. Am J Trop Med Hyg. 2001;65: 553–7.

Address for correspondence: Edoardo Pozio, Department of Infectious, Parasitic and Immunomediated Diseases, Istituto Superiore di Sanità, viale Regina Elena 299, 00161 Rome, Italy; fax: +39-06-4938-7065; email: pozio@ iss.it

# Panton-Valentine Leukocidin-positive Staphylococcus aureus, Singapore

**To the Editor:** Necrotizing community-acquired pneumonia attributable to Panton-Valentine leukocidinproducing strains of *Staphylococcus aureus* has been described as a distinct clinical syndrome with a high death rate in young, immunocompetent patients (1,2). This letter details the first reported case of necrotizing pneumonia caused by Panton-Valentine leukocidin-positive *S. aureus* in a southeastern Asian country, Singapore.

An 18-year-old girl of Chinese ethnicity with a 4-day history of fever, cough, hemoptysis, and dyspnea treatment at Singapore sought General Hospital in October 2003. This episode had immediately followed an influenza-like prodromal illness for which a general practitioner had prescribed oral erythromycin ethinylsuccinate and medications for symptomatic relief. Her medical history showed an intrauterine Toxoplasma gondii infection that had resulted in developmental delay and slight mental retardation. She had never traveled outside Singapore.

On admission, the patient's temperature was 38.4°C, blood pressure was 130/70 mm Hg, and her pulse rate was 108 per min. Bibasal crackles were heard on auscultation of her lung fields, and her respiratory rate was 30 per min despite the use of supplemental oxygen. The results of physical examination were otherwise unremarkable. Initial chest x-ray showed air-space shadowing of the right upper and middle lobes of the lung, as well as blunting of the right costophrenic angle. Blood tests gave the following results: leukocyte count 7.42 x 10<sup>9</sup>/L, neutrophil count 6.53 x 109/L, platelet count 287 x 109/L, hemoglobin level 8.6 g/dL, prothrombin time 15.3 s, and activated partial thromboplastin time 28.7 s. She was experiencing acute renal failure with a serum creatinine level of 783 µmol/L. Liver biochemistry was abnormal with the following values: alkaline phosphatase 513 U/L, alanine aminotransferase 38 U/L, and aspartate aminotransferase 65 U/L. Serum bilirubin level was within the normal range.

The patient was prescribed intravenous ceftriaxone and azithromycin, and hemodialysis was initiated. Within 6 hours of hospitalization, the patient became hypotensive and hypoxemic and required inotropic support and mechanical ventilation. Intravenous ceftazidime and highdose cloxacillin were substituted for ceftriaxone at that time. Blood cultures obtained on admission were sterile, but penicillin-resistant S. aureus grew from cultures of aspirated endotracheal tube secretions. Results of immunofluorescent tests conducted on bronchial washings for viral antigens of influenza virus A and B, parainfluenza virus, respiratory syncytial virus, and adenovirus were negative. Computed tomographic scan of the thorax on day 3 of hospitalization showed widespread confluent consolidation of the right lung with right pleural effusion and patchy consolidation of the lingular lobe of the left lung. The total leukocyte count increased to 26.3 x 109/L, and disseminated intravascular coagulopathy developed. Results of repeated blood and endotracheal cultures were positive for S. aureus, and intravenous gentamicin and rifampicin were added to her antimicrobial cocktail. A transthoracic echocardiogram showed a normal heart with no evidence of endocarditis.

Despite aggressive support, the patient's condition continued to deteriorate. A hemopyopneumothorax developed on the right side on day 4 of hospitalization, which required chest tube insertion. Hemoptysis persisted, and inotropic and ventilatory requirements progressively increased. The patient died on day 20 of hospitalization.

The severity of the patient's infection and the clinical symptoms suggested the presence of Panton-Valentine leukocidin genes in the causative *S. aureus*; tests confirmed the suspicion. *S. aureus* was identified on the basis of colony morphologic characteristics, the coagulation of citrated rabbit plasma (bioMérieux, Marcy l'Etoile, France), and production of a clumping factor (Staphyslide