References

- Vijaikumar M, Thappa DM, Karthikeyan K. Cutaneous anthrax: an endemic outbreak in south India. J Trop Pediatr. 2002;48:225–6. DOI: 10.1093/ tropej/48.4.225
- Bhat P, Mohan DN, Srinivasa H. Intestinal anthrax with bacteriological investigations. J Infect Dis. 1985;152:1357–8.
- Chandramukhi A, Shankar P, Rao TV, Sundararajan S, Swamy HS. Acute leptomeningitis due to *Bacillus anthracis*. A case report. Trop Geogr Med. 1983;35:79–82.
- Rao GR, Padmaja J, Lalitha MK, Rao PV, Kumar HK, Gopal KV, et al. Cutaneous anthrax in a remote tribal area—Araku Valley, Visakhapatnam district, Andhra Pradesh, southern India. Int J Dermatol. 2007;46:55–8. DOI: 10.1111/j.1365-4632 .2006.03043.x
- Rao GR, Padmaja J, Lalitha MK, Rao PV, Gopal KV, Kumar HK, et al. An outbreak of cutaneous anthrax in a non-endemic district—Visakhapatnam in Andhra Pradesh. Indian J Dermatol Venereol Leprol. 2005;71:102–5.
- Sekhar PC, Singh RS, Sridhar MS, Bhaskar CJ, Rao YS. Outbreak of human anthrax in Ramabhadrapuram Village of Chittor District of Andhara Pradesh. Indian J Med Res. 1990:91:448–52.
- Thappa DM, Karthikeyan K. Anthrax: an overview within the Indian subcontinent. Int J Dermatol. 2001;40:216–22. DOI: 10.1046/j.1365-4362.2001.01174.x

Address for correspondence: Manoj V. Murhekar, R-127, Tamilnadu Housing Board, Ayapakkam, Chennai-600 077, Tamilnadu, India; email: directorne@dataone.in

Letters

Letters commenting on recent articles as well as letters reporting cases, outbreaks, or original research are welcome. Letters commenting on articles should contain no more than 300 words and 5 references; they are more likely to be published if submitted within 4 weeks of the original article's publication. Letters reporting cases, outbreaks, or original research should contain no more than 800 words and 10 references. They may have 1 Figure or Table and should not be divided into sections. All letters should contain material not previously published and include a word count.

Cat-to-Human Orthopoxvirus Transmission, Northeastern Italy

To the Editor: Kurth et al (1) recently described a cowpoxvirus chain of transmission from rat to human through an elephant in Germany. Zoonotic cowpoxvirus infections are well known in Europe (2,3). This virus can infect many animal species; serologic evidence of infection may approach 10% in cats in western Europe (4,5). Zoonotic orthopoxvirus (OPV) infection has been reported in several European countries, but it is rare south of the Alps, and no extensive description of cases is available for Italy. We describe 2 cases of zoonotic OPV in Friuli, northeastern Italy, in veterinary personnel scratched by cats.

In December 2005, a male veterinary student (patient A) who had been scratched by a cat with multiple cutaneous ulcerated lesions sought care at a local hospital; he had a lesion on his right hand, moderate fever, and malaise. Histopathologic findings from the cat indicated feline poxvirus infection. In July 2007, a female veterinarian (patient B) who lived in a different area of the same region and also had been scratched by a cat, sought care at the same hospital; she had a lesion close to the right sternoclavicular joint.

On the basis of patients' history of exposure and clinical presentation of the animals' disease, zoonotic transmission of OPV infection was suspected. Vesicle fluid and, subsequently, crusts from the patients' lesions, were sent to the virology laboratory of the reference center for poxvirus infections at National Institute for Infectious Diseases in Rome, where OPV diagnosis was based on electron microscopy, virus isolation, and detection of viral nucleic acid. In addition, serial blood samples were sent to the same laboratory for analysis of specific antibodies and cellular immune response.

The viruses were almost identical, according to the partial sequence of the crmB gene (EF612710 and FJ445748) and on the complete sequence of the hemagglutinin gene (EF612709 and FJ445747). The hemagglutinin (Figure) and the partial crmB (not shown) sequences from each isolate formed a distinct cluster within the OPV genus; similar results were obtained from concatenated analysis of both genes (not shown). The identity/similarity scores of the complete nucleotide sequences of crmB and hemagglutinin genes from patient A, in relation to other OPVs, were, respectively, Ectromelia (AF012825), 0.598 and 0.841; cowpox (X94355), 0.933 and 0.927; vaccinia (AY678276), 0.844 and 0.934; camelpox (AY009086), 0.941 and 0.940; monkeypox (DQ011153), 0.909 and 0.914; and variola (DQ437588), 0.922 and 0.906. On the basis of these results, species assignment of the isolated OPVs was not possible. Preliminary sequence data on additional genes (ATI, A27L, and CBP) from patient A's isolate supported the segregation of these OPVs in Italy from the other known OPV species. However, the available information is still not enough to infer whether the isolates from Italy belong to a novel or known OPV species. More extensive biologic and molecular characterization is in progress.

The 2 cases reported here, occurring >1 year apart, indicate that OPV is circulating in domestic, and possibly wild, local fauna; they underscore the need for physicians and veterinarians to become aware of the risk for OPV zoonoses. A surveillance program has been launched among local veterinary clinics to identify nonvaccinated veterinarians who have been exposed to OPV. A surveillance plan for cats at these clinics has also been started.

LETTERS

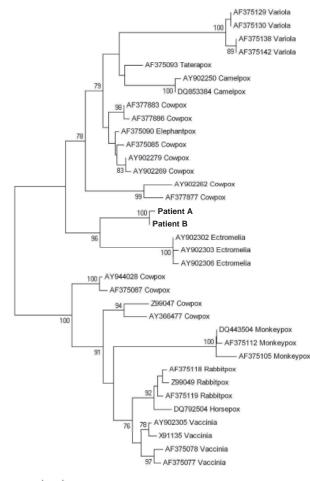

0.005

Figure. Phylogenetic tree of nucleotide sequences of the complete hemagglutinin open reading frame (930 bp) of orthopoxviruses (OPVs) isolated from the 2 patients described in this report and additional poxviruses available in GenBank (cowpox: AY902279, AY902269, AF375085, AF377883, AF377886, AY902262, AY944028, Z99047, AY366477, AF377877, AF375087; taterapox: AF375093; camelpox: AY902250, DQ853384; horsepox: DQ792504; elephantpox: AF375090; vaccinia: AY902305, X91135, AF375078, AF375077; rabbitpox: AF375119, AF375118, Z99049; variola: AF375129, AF375130, AF375138, AF375142; ectromelia: AY902302, AY902303, AY902306; monkeypox: DQ443504, AF375105, AF375112). Multiple alignment was generated with ClustalW 1.7 software in BioEdit (www.mbio.ncsu.edu/BioEdit/BioEdit.html), and the phylogenetic tree was constructed by using maximum-likelihood and neighbor-joining algorithms implemented in Mega 4.0 software (www.megasoftware.net). Bootstrap values >75 are shown at nodes. Location of sequences from the patients form a distinct cluster separated from other OPV sequences. Scale bar indicates genetic distance.

Acknowledgments

We warmly acknowledge H. Mayer for providing kind advice and unpublished information.

This work was supported by grants from Italian Ministry of Health, Fondi Ricerca Corrente, and from the European Community RiViGene project (SSPE-CT-2005-022639). Fabrizio Carletti, Licia Bordi, Concetta Castilletti, Antonino Di Caro, Laura Falasca, Cristiana Gioia, Giuseppe Ippolito, Stefania Zaniratti, Anna Beltrame, Pierluigi Viale, and Maria Rosaria Capobianchi Author affiliations: National Institute for Infectious Diseases "L. Spallanzani," Rome, Italy (F. Carletti, L. Bordi, C. Castilletti, A. Di Caro, L. Falasca, C. Gioia, G. Ippolito, S. Zaniratti, M.R. Capobianchi); and University of Udine, Udine, Italy (A. Beltrame, P. Viale)

DOI: 10.3201/eid1503.080813

References

- Kurth A, Wibbelt G, Gerber HP, Petschaelis A, Pauli G, Nitsche A. Rat-to-elephantto-human transmission of cowpoxvirus. Emerg Infect Dis. 2008;14:670–1.
- Schulze C, Alex M, Schirrmeier H, Hlinak A, Engelhardt A, Koschinski B, et al. Generalized fatal cowpox virus infection in a cat with transmission to a human contact case. Zoonoses Public Health. 2007;54:31–7. DOI: 10.1111/j.1863-2378 .2007.00995.x
- Blackford S, Roberts DL, Thomas PD. Cowpox infection causing a generalized eruption in a patient with atopic dermatitis. Br J Dermatol. 1993;129:628–9. DOI: 10.1111/j.1365-2133.1993.tb00500.x
- Tryland M, Sandvik T, Holtet L, Nilsen H, Olsvik O, Traavik T. Antibodies to orthopoxvirus in domestic cats in Norway. Vet Rec. 1998;143:105–9.
- Chantrey J, Meyer H, Baxby D, Begon M, Bown KJ, Hazel SM, et al. Cowpox: reservoir hosts and geographic range. Epidemiol Infect. 1999;122:455–60. DOI: 10.1017/S0950268899002423

Address for correspondence: Maria Rosaria Capobianchi, Laboratory of Virology, Padiglione Baglivi, National Institute for Infectious Diseases, INMI "L. Spallanzani," Via Portuense 292, 00149 Rome, Italy; email: capobianchi@ inmi.it

The opinions expressed by authors contributing to this journal do not necessarily reflect the opinions of the Centers for Disease Control and Prevention or the institutions with which the authors are affiliated.