#### LETTERS

was identified in 1 sample. These results enabled us to compare DHPS genotypes for 6 pairs of samples. A full match was found for these 6 pairs. DHPS and ITS genotype matches were found for 4 pairs.

Several lines of evidence suggest that P. jirovecii is exhaled by infected patients and transmitted by the airborne route to susceptible persons (4). In the study reported here, ITS or DHPS genotype matches between pairs of pulmonary and air samples are consistent with the possibility that P. jirovecii organisms in the air originated from patients. DHPS mutants were detected in 6 (40%) of the 15 pulmonary samples; none of the15 patients had received sulfonamide treatment at the time of PCP diagnosis. These results were not unexpected because frequency of finding DHPS mutants in PCP patients in Paris who had no prior sulfonamide treatment is high (8). The exhalation of DHPS mutants from infected patients can spread potentially sulfonamideresistant organisms.

Matches of *P. jirovecii* genotypes in pairs of pulmonary and room air samples argue in favor of *P. jirovecii* exhalation by infected patients. The exhalation of *P. jirovecii* organisms emphasizes the risk for their nosocomial transmission. Our data provide additional arguments in favor of the application of measures to prevent the airborne transmission of *P. jirovecii* in hospitals.

This study was supported by the Agence Française de la Sécurité Sanitaire de l'Environnement et du Travail (grant no. EST/2006/1/41).

### Céline Damiani, Firas Choukri, Solène Le Gal, Jean Menotti, Claudine Sarfati, Gilles Nevez, Francis Derouin, and Anne Totet

Author affiliations: Centre Hospitalier Universitaire d'Amiens, Amiens, France (C. Damiani, A. Totet); Université de Picardie-Jules Verne, Amiens (C. Damiani, A. Totet); Hôpital Saint Louis, Paris, France (F. Choukri, J. Menotti, C. Sarfati, F. Derouin); Université Paris Diderot, Paris (F. Choukri, J. Menotti, C. Sarfati, F. Derouin); Centre Hospitalier Universitaire de Brest, Brest, France (S. Le Gal, G. Nevez); and Université de Brest, Brest (S. Le Gal, G. Nevez)

DOI: http://dx.doi.org/10.3201/eid1805.111432

#### References

- Beard CB, Roux P, Nevez G, Hauser PM, Kovacs JA, Unnasch TR, et al. Strain typing methods and molecular epidemiology of *Pneumocystis* pneumonia. Emerg Infect Dis. 2004;10:1729–35.
- Lee CH, Helweg-Larsen J, Tang X, Jin S, Li B, Bartlett MS, et al. Update on *Pneumocystis carinii* f. sp. *hominis* typing based on nucleotide sequence variations in internal transcribed spacer regions of rRNA genes. J Clin Microbiol. 1998;36:734–41.
- Iliades P, Meshnick SR, Macreadie IG. Mutations in the *Pneumocystis jirovecii* DHPS gene confer cross-resistance to sulfa drugs. Antimicrob Agents Chemother. 2005;49:741–8. http://dx.doi.org/10.1128/ AAC.49.2.741-748.2005
- Nevez G, Chabe M, Rabodonirina M, Virmaux M, Dei-Cas E, Hauser PM, et al. Nosocomial *Pneumocystis jirovecii* infections. Parasite. 2008;15:359–65.
- de Boer MG, de Fijter JW, Kroon FP. Outbreaks and clustering of *Pneumocystis* pneumonia in kidney transplant recipients: a systematic review. Med Mycol. 2011;49:673–80.
- Choukri F, Menotti J, Sarfati C, Lucet JC, Nevez G, Garin YJ, et al. Quantification and spread of *Pneumocystis jirovecii* in the surrounding air of patients with *Pneumocystis* pneumonia. Clin Infect Dis. 2010;51:259–65. http://dx.doi. org/10.1086/653933
- Totet A, Pautard JC, Raccurt C, Roux P, Nevez G. Genotypes at the internal transcribed spacers of the nuclear rRNA operon of *Pneumocystis jiroveci* in nonimmunosuppressed infants without severe pneumonia. J Clin Microbiol. 2003;41:1173–80. http://dx.doi. org/10.1128/JCM.41.3.1173-1180.2003
- Totet A, Latouche S, Lacube P, Pautard JC, Jounieaux V, Raccurt C, et al. *Pneumocystis jirovecii* dihydropteroate synthase genotypes in immunocompetent infants and immunosuppressed adults, Amiens, France. Emerg Infect Dis. 2004;10:667–73.

Address for correspondence: Anne Totet, Service de Parasitologie et Mycologie Médicales CHU, Centre Hospitalier Sud, 1 Ave René Laennec, 80054 Amiens, France; email: totet.anne@chu-amiens.fr

# Fatal Human Co-infection with *Leptospira* spp. and Dengue Virus, Puerto Rico, 2010

To the Editor: Leptospirosis, caused by *Leptospira* spp. bacteria, and dengue, caused by dengue viruses (DENVs), are potentially fatal acute febrile illnesses (AFI) endemic to the tropics (1,2). Because their clinical manifestations are similar (3), leptospirosis may be misidentified as dengue (4). We report a fatal case of co-infection with *Leptospira* spp. and DENV-1 in a man in Puerto Rico.

On May 23, 2010, a 42-year-old unemployed male carpenter came to an outpatient clinic in Puerto Rico reporting a 4-day history of fever, headache, generalized myalgia, anorexia, nausea, and vomiting. He was being treated for chronic hypertension and had been released from jail 2 weeks before illness onset. On evaluation, he was febrile, hypertensive, and tachycardic; laboratory results showed thrombocytopenia and leukocytosis with a predominance of neutrophils. Viral syndrome was diagnosed, and the patient was given acetaminophen, solumedrol, and ketoprofen.

The patient returned to the clinic on May 25 with continued fever, myalgia, worsening headache, and bilateral calf pain; he was afebrile and tachycardic and appeared acutely ill. He had no rash, jaundice, icteric sclera, cardiac murmurs, or organomegaly, and his

#### LETTERS

lungs were clear on auscultation. He was given intravenous (IV) saline, and results of laboratory tests performed afterward showed leukocytosis with a predominance of neutrophils, thrombocytopenia, increased blood urea nitrogen (BUN)to-creatinine ratio, hyponatremia, hyperglycemia, and elevated aspartate aminotransferase. He was given IV ampicillin, meperidine, and promethazine and was transferred to a local hospital for admission, with a presumptive diagnosis of pre-renal azotemia and leptospirosis.

On arrival at the emergency department on the same day, the patient was febrile, tachycardic, and hypotensive, with cold, clammy skin. Results of an electrocardiogram showed sinus tachycardia; cardiac enzymes were not elevated. He was given repeat IV saline and piperacillin/tazobactam. New laboratory findings included anemia, prolonged prothrombin time, elevated creatinine kinase, hematuria, and a further increase in BUN-tocreatine ratio. Chest radiograph showed cardiomegaly with increased pulmonary vascularity and perihilar alveolar densities. Arterial blood gas (ABG) results showed compensated metabolic acidosis, with low oxygen partial pressure (pO<sub>2</sub>). He was given IV saline again, and vancomycin and ceftriaxone were added to his medication regimen.

On admission to the intensive care unit, the patient continued to be hypotensive and was again given IV saline. Although ABG results on the morning of May 26 were somewhat improved, the patient was started on respiratory treatments for new-onset cough and increasing respiratory rate. Laboratory test results showed a large drop in hematocrit, worsening thrombocytopenia and leukocytosis, hypocalcemia, and hypoalbuminemia; he was given an infusion of 25% albumin.

The patient's condition continued to worsen, with ABG results showing

further decline in  $pO_2$ . Severe respiratory distress developed, and he was placed on mechanical ventilation and given IV saline. Repeat ABG results showed severe respiratory acidosis and metabolic acidosis. Soon after, generalized edema developed, and the patient became cyanotic, with no measurable pulse; despite aggressive resuscitation efforts, he died on March 26.

All results of bacterial cultures were negative, as was detection of anti-Leptospira IgM. Postmortem examination showed rash and pleural effusion, and blood and tissue specimens were taken for diagnostic testing. Liver sections showed bile stasis, dilated sinusoidal space, and pericentral hepatocellular necrosis (Figure, panel A); lung sections showed intraalveolar hemorrhage, and focal inflammatory edema, infiltrates (Figure, panel B). Heart sections showed perivascular edema, and kidney sections showed evidence of interstitial inflammatory infiltrates

and acute tubular necrosis (Figure, panel C). Immunohistochemical analysis of kidney (Figure, panel D), liver, lung, and heart sections showed *Leptospira* antigen. Dengue virus nonstructural (NS) protein 1 was detected in whole blood, and flavivirus NS5 gene was amplified from RNA extracted from the liver; sequencing showed 98% homology with DENV-1.

This case report demonstrates the need for antigen-based rapid diagnostic tests (RDT) for AFI patients. All available leptospirosis RDTs detect anti-Leptospira IgM (5), which was not detectable in this patient's blood on the seventh day of illness, although Leptospira antigen was detected in postmortem analysis. Therefore, it is unlikely that any available leptospirosis RDT would have been clinically useful when leptospirosis signs first were recorded on the fourth day of illness. Because the incidence of both dengue and leptospirosis is increasing worldwide (6,7), physicians should have access

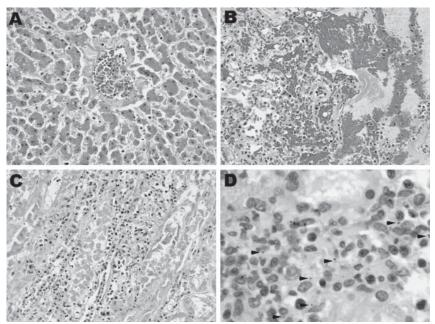

Figure. Histopathologic evaluation of tissue samples collected postmortem from a person co-infected with *Leptospira* spp. and dengue virus 1. Tissue specimens were taken from the liver (A), lung (B) and kidney (C and D) and stained with hemotoxylin-eosin (A, B, C; original magnification x20) or probed with polyclonal anti-*Leptospira* antibody for immunohistochemical detection of *Leptospira* antigen (D; arrowheads indicate antigen; original magnification x63). A color figure of this figure is available online (wwwnc.cdc.gov/EID/article/18/5/11-1555-F1.htm).

#### LETTERS

to antigen-based RDT to make timely and thorough diagnoses.

Nonetheless, even if leptospirosis had been diagnosed in this patient, dengue virus infection would likely still have been overlooked. Therefore, clinicians in areas where both Leptospira spp. and DENVs are endemic should include both pathogens in the differential diagnosis when evaluating AFI patients and should consider the possibility of co-infection. Early administration of doxycycline and penicillin G to treat mild and severe leptospirosis, respectively, may reduce the duration and severity of illness (8). For cases of severe dengue, packed red blood cells should be given in response to severe anemia. For patients with either dengue or leptospirosis, intravenous fluid administration should be closely monitored to prevent fluid overload.

### Tyler M. Sharp, Julio Bracero, Aidsa Rivera, Wun-Ju Shieh, Julu Bhatnagar, Irma Rivera-Diez, Elizabeth Hunsperger, Jorge Munoz-Jordan, Sherif R. Zaki, and Kay M. Tomashek

Author affiliations: Centers for Disease Control and Prevention, Atlanta, Georgia, USA (T.M. Sharp, W.-J. Shieh, J. Bhatnagar, S.R. Zaki); Centers For Disease Control and Prevention, San Juan, Puerto Rico (T.M. Sharp, A. Rivera, E. Hunsperger, J. Munoz-Jordan, K.M. Tomashek); Hospital Episcopal San Lucas, Ponce, Puerto Rico (J. Barcero); and Instituto de Ciencias Forenses Departamento de Patología, San Juan (I. Rivera-Diez)

DOI: http://dx.doi.org/10.3201/eid1805.111555

#### References

 Koppisch ER, Suerez RN, Hohlschutter E, Hernandez-Moralez F. Weil's disease in Puerto Rico: report of five cases, one of them with post-mortem findings. PR J Public Health Trop Med. 1942;17:305–31.

- Bruce MG, Sanders EJ, Leake JA, Zaidel O, Bragg SL, Aye T, et al. Leptospirosis among patients presenting with dengue-like illness in Puerto Rico. Acta Trop. 2005;96:36–46. http://dx.doi. org/10.1016/j.actatropica.2005.07.001
- Libraty DH, Myint KS, Murray CK, Gibbons RV, Mammen MP, Endy TP, et al. A comparative study of leptospirosis and dengue in Thai children. PLoS Negl Trop Dis. 2007;1:e111. http://dx.doi. org/10.1371/journal.pntd.0000111
- Ellis T, Imrie A, Katz AR, Effler PV. Underrecognition of leptospirosis during a dengue fever outbreak in Hawaii, 2001–2002. Vector Borne Zoonotic Dis. 2008;8:541–7. http://dx.doi.org/10.1089/ vbz.2007.0241
- Bajani MD, Ashford DA, Bragg SL, Woods CW, Aye T, Spiegel RA, et al. Evaluation of four commercially available rapid serologic tests for diagnosis of leptospirosis. J Clin Microbiol. 2003;41:803–9. http://dx.doi.org/10.1128/JCM.41.2.803-809.2003
- Gubler DJ. Dengue/dengue haemorrhagic fever: history and current status. Novartis Found Symp. 2006;277:3–16; discussion 16–22, 71–3, 251–3.
- Hartskeerl RA, Collares-Pereira M, Ellis WA. Emergence, control and re-emerging leptospirosis: dynamics of infection in the changing world. Clin Microbiol Infect. 2011;17:494–501. http://dx.doi. org/10.1111/j.1469-0691.2011.03474.x
- Bharti AR, Nally JE, Ricaldi JN, Matthias MA, Diaz MM, Lovett MA, et al. Leptospirosis: a zoonotic disease of global importance. Lancet Infect Dis. 2003;3:757–71. http://dx.doi.org/10.1016/ S1473-3099(03)00830-2

Address for correspondence: Kay M. Tomashek, Centers for Disease Control and Prevention, 1324 Calle Cañada, San Juan 00920-3860, Puerto Rico; email: kct9@cdc.gov



## Serologic Evidence of West Nile Virus Infection among Humans, Morocco

To the Editor: West Nile virus (WNV) infections were reported in horses in Morocco in 1996, 2003 (1), and 2010 (2). The isolates from 1996 and 2003 belong to WNV lineage 1, clade 1a (1). In 1996, WNV infection was reported in a human in Morocco (3), and in 2008, a serosurvey of wild birds confirmed the circulation of WNV in native birds (4). To our knowledge, there are no seroprevalence data for WNV antibodies in humans in Morocco. Thus, we evaluated the prevalence of WNV neutralizing bodies in serum samples collected during March-April 2011 from 499 healthy persons living in the vicinities of Meknes, Rabat, or Kenitra. All persons consented to study participation.

The participants were divided into 3 cohorts, A, B, and C. Cohort A consisted of 150 persons from the Meknes area, where no WNV infections among horses have been reported. The mean age of persons in cohort A was 52 years (SD  $\pm$  15 years), and 31% were male. Cohort B consisted of 200 persons living in the region of Rabat (median age 49 years  $[SD \pm 12 \text{ years}]; 38\% \text{ male})$ , where the WNV outbreaks among horses were described in 1996 (3) and 2010 (2). Cohort C consisted of 149 participants living in the region of Kenitra (median age 48 years [SD  $\pm$  17 years]; 43% male), which was affected by the WNV outbreaks among horses in 1996, 2003, and 2010.

Serum was stored at  $-20^{\circ}$ C until tested. Just before testing, serum samples were heated at 56°C for 30 minutes. The samples were screened for neutralizing antibody against the equine WNV strain, Morocco 96–111 (3), by using a micro virusneutralization test in 96-well plates and