Avian Bornavirus in Free-Ranging Psittacine Birds, Brazil

Nuri Encinas-Nagel, Dirk Enderlein, Anne Piepenbring, Christiane Herden, Ursula Heffels-Redmann, Paulo A.N. Felippe, Clarice Arns, Hafez M. Hafez, and Michael Lierz

Avian bornavirus (ABV) has been identified as the cause of proventricular dilatation disease in birds, but the virus is also found in healthy birds. Most studies of ABV have focused on captive birds. We investigated 86 free-ranging psittacine birds in Brazil and found evidence for natural, long-term ABV infection.

Proventricular dilatation disease (PDD) is a fatal disease in birds worldwide, mainly affecting psittacines but also other species (1). This disease is characterized by gastrointestinal dysfunction with or without neurologic symptoms. In 2008, two independent research groups identified a novel virus in PDD-affected birds and named it avian bornavirus (ABV) (2,3); the researchers suggested ABV as the most likely cause of PDD. Subsequent studies have confirmed the association between ABV infection and PDD (2–7). However, ABV has also been found in healthy birds, indicating that additional factors may be required to cause clinical disease (4,7).

To date, 12 genotypes of ABV have been detected from birds in Africa, Europe, North America, Japan, and Australia (1-3,6,8-11). All recent studies have involved psittacine birds originating from captivity. Villanueva et al. used Western blot assays to test 8 free-ranging psittacine birds from the Peruvian Amazon for the presence of ABV antibodies, but all results were negative (12). A literature search yielded no reports of PDD or ABV infection in freeranging psittacine birds. In this study, we tested apparently healthy, free-ranging psittacine birds captured in Brazil to identify ABV infections or PDD.

The Study

During December 2009–January 2010, we collected samples from psittacine birds brought to rehabilitation

centers (Centro de Rehabilitação de Animais Silvestres [CRAS]) in the federal states of São Paulo (CRAS Parque ecológico Tietê–SP) and Mato Grosso do Sul (CRAS Campo Grande–MS) in Brazil. The birds had been rescued or confiscated from illegal animal trade or holding by environmental police. The 86 birds came from 7 species: *Amazona aestiva* (n = 29), *Aratinga leucophthalmus* (n = 22), *Arara ararauna* (n = 14), *Brotogeris tirica* (n = 10), *Amazona amazonica* (n = 8), *Amazona xanthops* (n = 2), and *Brotogeris chiriri* (n = 1).

The 49 birds from CRAS do Parque ecológico do Tietê–SP were euthanized for humanitarian reasons because of severe lesions that impeded reintroduction into the wild. The 37 birds from CRAS Campo Grande–MS were in good condition and were submitted for sampling purposes; however, 1 bird died suddenly. These birds had no signs of digestive or neurologic diseases and were anesthetized with inhalational isoflurane before organ sampling or euthanasia.

From dead birds (n = 50), we collected tissue samples from brain, eye, crop, proventriculus, ventriculus, adrenal gland, and heart. From live birds (n = 36), we collected crop biopsy samples from 30. Blood samples (n = 77) and tracheal (n = 78) and cloacal swab (n = 83) specimens were also collected. The collected tissue samples were rapidly embedded in RNALater RNA Stabilizations Reagent (QIAGEN, Hilden, Germany) for further molecular analysis. Real-time reverse transcription PCR (rRT-PCR) was used to detect ABV RNA from cloacal swab and crop biopsy specimens from live birds and from brain or proventriculus samples from dead birds (3). Cycle threshold (C_i) values >36 were considered negative. Genotyping was done according to the method described by Kistler et al. (2). Indirect immunofluorescence assay (IIFA) was performed to detect antibodies against ABV in serum samples (13). For histopathologic evaluation, collected tissue samples were fixed in 10% buffered formalin. Samples from brain, proventriculus, and ventriculus were embedded in paraffin wax, sectioned at 4 μ m, and stained with hematoxylin and eosin. The primary criteria used to diagnose PDD histologically were perivascular or periganglionar mononuclear infiltrates in crop, proventriculus, or both.

We detected ABV RNA in tissue samples or cloacal swab specimens from 26 (30.2%) sampled psittacine birds; all were identified as type ABV-4. Of these birds, 12 originated from CRAS Tietê and 14 from CRAS Campo Grande. Most (84.6%) of the infected birds were adults, but nestlings (15.4%) were also affected. Antibodies against ABV were found in 19 psittacine birds, but for 15 of them, titers were low (1:10–1:20) and thus the birds were classified as probably, but not clearly, positive. The remaining 4 birds had titers >1:40 and were classified as ABV-antibody positive.

By evaluating hematoxylin and eosin-stained sections from the crop, brain, and proventriculus of 50 birds and crop biopsy specimens from 30 birds, we determined that

DOI: http://dx.doi.org/10.3201/eid2012.140920

Author affiliations: Freie Universitaet Berlin, Berlin, Germany (N.M. Encinas-Nagel, H.M. Hafez); Justus Liebig Universitaet, Giessen, Germany (D. Enderlein, A. Piepenbring, U. Heffels-Redmann, C. Herden); and Universidade Estadual de Campinas, São Paulo, Brazil (P.A.N. Felippe, C. Arns)

DISPATCHES

11 (14%) birds had mononuclear infiltrates in the ganglia of the proventriculus or crop, which were diagnosed as suspected PDD (Figure). Seven of these birds also had ABV RNA in tissue samples or cloacal swab specimens or antibodies against ABV in blood samples.

Conclusions

Brazil is known for its variety in free-ranging psittacine birds and is the origin country of endangered species such as the critically endangered Spix's macaw (*Cyanopsitta spixii*) and the Lear's macaw (*Anodorhychus leari*). The spread of infectious pathogens such as ABV is a constant threat for the survival of these species in the wild and to species conservation projects. Hence, identification of disease agents and prevention of infection is critical.

In this surveillance study, we investigated 86 birds of the family Psittacidae originating from the wild from 2 regions of Brazil and found that 40 had signs of ABV infection, PDD, or both (Tables 1, 2). Four birds of 2 species (1 B. tirica, bird no. 12; and 3 A. leucophthalmus, birds no. 69, 70, and 71) had ABV antibodies in blood and ABV RNA in tissue samples (n = 2), cloacal swab specimens (n = 1), or both (n = 1). Other authors have reported ABV RNA and antibodies against ABV in birds without signs of disease (4,5,12,14), which suggests a persistent (5,14)or a subclinical (4,5,9) course of infection for an indefinite period (9,14). In our study, 50% of the ABV RNA-positive birds did not show antibodies against ABV by IIFA. Similar findings have also been observed by other authors (4,5,14), which suggests the infection might be at an early stage (5,12,13) or that the virus may escape the immune system (5,15). Because ABV is unstable in the environment or in fecal material, the virus does not seem to be highly contagious (14). Sampling for this study was conducted only once, and because ABV shedding in urofeces is intermittent (9), it is possible that some of the tested birds were undetected carriers of ABV and that the prevalence of ABV infection is even wider than supposed.

ABV RNA in cloacal swab specimens reinforces the suggestion of a gastrointestinal/urogenital location for the virus in the free-ranging psittacine bird population in these areas of Brazil. Unless infection during captivity in the rehabilitation centers can be proven, infection in the wild must be considered. We found ABV RNA by rRT-PCR in a white-eyed conure nestling (*Aratinga leucophthalmus*; bird no. 76) that was introduced into the CRAS Mato Grosso do Sul rehabilitation center 1 day before sampling. Likewise, 6 birds of 3 species (*B. tirica*, birds no. 5, 8, and 12; *A. leucophthalmus*, birds no. 50 and 55; and *A. ararauna*, bird no. 86) that arrived in the centers 2 months to 1 week before sampling showed either antibodies against ABV or ABV RNA (Table 1).

In summary, our findings indicate the apparent existence of ABV infection in the free-ranging psittacine bird

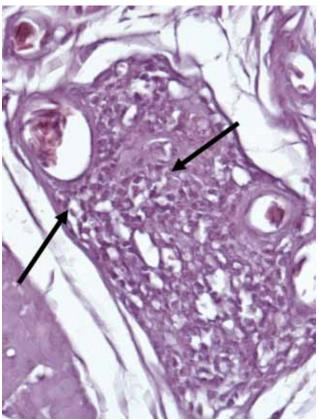

Figure. Section of the crop of a white-eyed conure (*Aratinga leucophthalmus*; bird no. 70 [Table 1]) from Brazil that was infected with avian bornavirus genotype 4. Stain shows mononuclear infiltration typical of proventricular dilatation disease (arrows). Hematoxylin and eosin stain; original magnification ×1,000.

population in 2 areas of Brazil. The presence of antibodies in the birds we tested may indicate long-term infection in which ABV viral shedding and transmission are not unusual. Our findings provide evidence of natural infection with ABV in free-ranging psittacine birds, the development of histopathologic lesions typical of PDD, and the occurrence of this disease in the natural habitat of these birds in South America.

Acknowledgments

We thank the teams from CRAS Tiete São Paulo and CRAS Campo Grande Mato Grosso do Sul who enabled this research study. We also are grateful to Marcela Saragiotto for support in field work.

The research was supported by the German Academic Exchange Service.

Mrs Encinas-Nagel is a veterinarian in a small animal practice and a doctoral student at the Institute for Poultry Diseases of the Freie Universitaet Berlin. During this research study, she worked in cooperation with the biology institute from the

Table 1. Results of testing of serum and tissue	e samples from 40 free-ranging psittacine birds that showed signs of ABV infection or
PDD disease, Brazil, December 2009–Januar	y 2010*

	, ,	J9–January 2010		ABV RNA in	ABV antibody	ABV RNA in	
Bird		CRAS	Sampling	tissue	titer in serum	cloacal swab	Histopathologic
no.	Species	admission date	date†	samples‡	sample§	specimens	signs of PDD¶
1	Aratinga leucophthalmus	2008 Dec 9	2009 Dec 17	-	1:10	-	Cr
2	Brotogeris tirica	2008 Oct 14	2009 Dec 17	-	1:10	_	_
4	A. leucophthalmus	2008 Aug 2	2009 Dec 17	-	-	_	Cr, Pr
5	B. tirica	2009 Oct 22	2009 Dec 17	-	1:20	_	_
6	B. tirica	2008 Aug 8	2009 Dec 17	-	-	_	Cr, Pr
8	B. tirica	2009 Nov 6	2009 Dec 17	-	1:20	_	-
12	B. tirica	2009 Oct 21	2009 Dec 17	33.72	1:160	-	-
18	Amazona aestiva	2009 May 15	2009 Dec 17	32.29	-	_	_
19	A. aestiva	2009 Jan 15	2009 Dec 17	38.38	-	_	-
16	Amazona amazonica	2009 Aug 20	2009 Dec 17	32.50	-	_	-
20	A. aestiva	2009 Aug 18	2009 Dec 17	31.22	1:20	-	-
21	A. aestiva	2009 Aug 13	2009 Dec 17	34.34	1:20	_	Cr, Br
14	Brotogeris chiriri	2009 Mar 6	2009 Dec 17	32.58	-	_	-
17	A. aestiva	2008 Dec 12	2009 Dec 17	32.25	-	_	Br
15	Ara ararauna	2008 Jun 17	2009 Dec 17	31.44	_	_	Pr
28	A. aestiva	2008 Jul 4	2010 Jan 19	33.77	-	_	_
29	A. aestiva	2008 Jun 17	2010 Jan 19	_	1:20	_	_
26	A. amazonica	2008 Jan 11	2010 Jan 19	33.49	-	_	_
50	Aratinga leucophthalmus	2010 Jan 12	2010 Feb 1	35.00	-	_	_
55	A. leucophthalmus	2010 Jan 25	2010 Feb 1	-	-	28.85	-
61	A. leucophthalmus	2010 Jan 25	2010 Feb 1	-	ND	ND	Pr
67	Amazona xanthops	2009 Sep 10	2010 Feb 2	-	-	34.16	-
68	A. leucophthalmus	2008 Sep 26	2010 Feb 3	-	1:10	_	_
69	A. leucophthalmus	2008 Aug 28	2010 Feb 3	33.44	1:160	-	-
70	A. leucophthalmus	2009 Nov 19	2010 Feb 3	34.00	1:160	32.72	Cr
71	A. leucophthalmus	2009 Feb 17	2010 Feb 3	-	1:40	34.99	_
73	A. leucophthalmus	2008 Mar 19	2010 Feb 3	-	-	34.55	-
75	A. amazonica	2009 Jun 19	2010 Feb 3	35.71	-	_	-
76	A. leucophthalmus	2010 Feb 2	2010 Feb 3	-	ND	34.17	-
78	A. aestiva	2009 Nov 17	2010 Feb 3	-	-	34.01	Cr
79	A. aestiva	2009 Jul 8	2010 Feb 3	-	-	34.16	-
80	A. amazonica	2008 Dec 5	2010 Feb 3	35.13	1:20	34.38	-
82	A. aestiva	NA	2010 Feb 3	-	-	_	Pr
44	Ara ararauna	2007 Aug 15	2010 Jan 19	-	1:10	-	-
47	A. ararauna	2008 Jun 17	2010 Jan 19	35.11	-	-	Cr, Br
37	A. aestiva	2008 Oct 23	2010 Jan 19	-	1:10	_	-
35	A. aestiva	2008 Aug 13	2010 Jan 19	-	1:10	-	-
83	A. aestiva	2009 Jun 19	2010 Feb 3	ND	1:10	_	ND
85	A. ararauna	2009 Oct 29	2010 Feb 4	ND	1:20	32.90	ND
86	A. ararauna	2010 Jan 4	2010 Feb 4	ND	1:10	34.59	ND

*-, negative; ABV, avian bornavirus; Br, brain; Cr, crop; CRAS, Centro de Rehabilitação de Animais Silvestres; PDD, proventricular dilatation disease; Pr, proventriculus; NA, not available; ND, not done.

+Birds sampled in December and January were from CRAS São Paulo, and birds sampled in February were from CRAS Mato Grosso do Sul. ‡If available, brain samples were used; otherwise crop samples or biopsy samples were tested. RNA from ABV detected by real-time reverse-transcription

PCR. Cycle threshold values <36 were considered positive. §Antibodies against ABV in serum sample, detected by indirect immunofluorescence assay. Titers >1:20 were considered positive; titers 1:10–1:20 were considered positive positive; titers 1:10–1:20 were

considered probably positive.

¶Hematoxylin and eosin staining was used to test all available organ samples from crop, brain, and proventriculus or crop biopsy samples. PDD was diagnosed in birds with ABV RNA, antibodies against ABV, or both and mononuclear infiltrates in or near the ganglia of the crop or proventriculus.

Universidade Estadual de Campinas, São Paulo, Brazil, and the Clinic for Birds, Reptiles, Amphibians and Fish from the Justus-Liebig Universitaet, Giessen, Germany.

References

- Delnatte P, Ojkic D, Delay J, Campbell D, Crawshaw G, Smith DA. Pathology and diagnosis of avian bornavirus infection in wild Canada geese (*Branta canadensis*), trumpeter swans (*Cygnus buccinator*) and mute swans (*Cygnus olor*) in Canada: a retrospective study. Avian Pathol. 2013;42:114–28. http://dx.doi.org/10.1080 /03079457.2013.769669
- Kistler AL, Gancz A, Clubb S, Skewes-Cox P, Fischer K, Sorber K, et al. Recovery of divergent avian bornaviruses from cases of proventricular dilatation disease: identification of a candidate etiologic agent. Virol J. 2008;5:88. http://dx.doi.org/10.1186/1743-422X-5-88
- Honkavuori KS, Shivaprasad HL, Williams BL, Quan PL, Hornig M, Street C, et al. Novel bornavirus in psittacine birds with proventricular dilatation disease. Emerg Infect Dis. 2008;14:1883– 6. http://dx.doi.org/10.3201/eid1412.080984
- Lierz M, Hafez HM, Honkavuori KS, Gruber AD, Olias P, Abdelwhab EM, et al. Anatomical distribution of avian bornavirus in parrots, its occurrence in clinically healthy birds and ABVantibody detection. Avian Pathol. 2009;38:491–6. http://dx.doi. org/10.1080/03079450903349238

DISPATCHES

		No. birds							
		With ABV RNA in	With ABV antibodies	With ABV RNA in	With suspected				
Species	Total	organ sample†	in serum sample	cloacal swab specimen†	PDD lesions‡				
Amazona aestiva	29	6	0	2	4				
Aratinga leucophthalmus	22	3	3	5	4				
Ara ararauna	14	2	0	2	2				
Brotogeris tirica	10	1	1	0	1				
Amazona amazonica	8	4	0	1	0				
Amazona xanthops	2	0	0	1	0				
Brotogeris chiriri	1	1	0	0	0				
Total	86	17	4	11	11				
*ABV, avian bornavirus; PDD, prove	ntricular dilatatio	n disease.							
By real-time reverse transcription F	PCR.								
By hematoxylin and eosin stain.									

Table 2. Detection of ABV RNA, antibodies against ABV, and PDD lesions among free-ranging psittacine birds, by species, Brazil, December 2009–January 2010*

- Heffels-Redmann U, Enderlein D, Herzog S, Herden C, Piepen-bring A, Neumann D, et al. Occurrence of avian bornavirus infection in captive psittacines in various European countries and its association with proventricular dilatation disease. Avian Pathol. 2011;40:419–26. http://dx.doi.org/10.1080/03079457.2011.589825
- Weissenböck H, Bakonyi T, Sekulin K, Ehrensperger F, Doneley RJ, Dürrwald R, et al. Avian bornaviruses in psittacine birds from Europe and Australia with proventricular dilatation disease. Emerg Infect Dis. 2009;15:1453–9. http://dx.doi.org/10.3201/eid1509.090353
- Piepenbring AK, Enderlein D, Herzog S, Kaleta EF, Heffels-Redmann U, Ressmeyer S, et al. Pathogenesis of avian bornavirus in experimentally infected cockatiels. Emerg Infect Dis. 2012;18:234– 41. http://dx.doi.org/10.3201/eid1802.111525
- Last RD, Weissenböck H, Nedorost N, Shivaprasad HL. Avian bornavirus genotype 4 recovered from naturally infected psittacine birds with proventricular dilatation disease in South Africa. J S Afr Vet Assoc. 2012;83:938. http://dx.doi.org/10.4102/jsava.v83i1.938
- Payne S, Shivaprasad HL, Mirhosseini N, Gray P, Hoppes S, Weissenbock H, et al. Unusual and severe lesions of proventricular dilatation disease in cockatiels (*Nymphicus hollandicus*) acting as healthy carriers of avian bornavirus (ABV) and subsequently infected with a virulent strain of ABV. Avian Pathol. 2011;40:15–22. http://dx.doi.org/10.1080/03079457.2010.536978
- Rubbenstroth D, Schmidt V, Rinder M, Legler M, Corman VM, Staeheli P. Discovery of a new avian bornavirus genotype in estrildid finches (*Estrildidae*) in Germany. Vet Microbiol. 2014;168:318–23. http://dx.doi.org/10.1016/j.vetmic.2013.11.032

- Sassa Y, Horie M, Fujino K, Nishiura N, Okazaki S, Furuya T, et al. Molecular epidemiology of avian bornavirus from pet birds in Japan. Virus Genes. 2013;47:173–7. http://dx.doi.org/10.1007/ s11262-013-0913-3
- Villanueva I, Gray P, Mirhosseini N, Payne S, Hoppes S, Honkavuori KS, et al. The diagnosis of proventricular dilatation disease: use of a Western blot assay to detect antibodies against avian Borna virus. Vet Microbiol. 2010;143:196–201. http://dx.doi. org/10.1016/j.vetmic.2009.11.041
- Herzog S, Enderlein D, Heffels-Redmann U, Piepenbring A, Neumann D, Kaleta EF, et al. Indirect immunofluorescence assay for intra vitam diagnosis of avian bornavirus infection in psittacine birds. J Clin Microbiol. 2010;48:2282–4. http://dx.doi.org/10.1128/ JCM.00145-10
- De Kloet SR, Dorrestein GM. Presence of avian bornavirus RNA and anti-avian bornavirus antibodies in apparently healthy macaws. Avian Dis. 2009;53:568–73. http://dx.doi.org/10.1637/8828-040209-Reg.1
- Reuter A, Ackermann A, Kothlow S, Rinder M, Kaspers B, Staeheli P. Avian bornaviruses escape recognition by the innate immune system. Viruses. 2010;2:927–38. http://dx.doi.org/10.3390/v2040927

Address for correspondence: Michael Lierz, Clinic for Birds, Reptiles, Amphibians and Fish, Justus-Liebig-University Giessen, Frankfurter Str 91-93, 35392 Giessen, Germany; email: michael.lierz@vetmed. unigiessen.de

PODCASTS

Carbapenem-Resistant *Enterobacteriaceae*

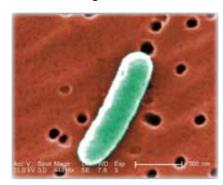

Dr. Mike Miller reads an abridged version of the article, Deaths Attributable to Carbapenem-Resistant Enterobacteriaceae Infections

http://www2c.cdc.gov/podcasts/player.asp?f=8633574