References

- World Health Organization. Eighth Meeting of the WHO Advisory Group on the EVD Response; 2015 Mar 20; Geneva. Geneva: The Organization; 2015 [cited 2015 Mar 25]. http://www.who.int/csr/disease/ebola/advisory-groups/8th-meeting-report.pdf?ua=1
- World Health Organization. WHO Statement on the Meeting of the International Health Regulations Emergency Committee Regarding the 2014 Ebola Outbreak in West Africa; 2014 Aug 8; Geneva. Geneva: The Organization; 2014 [cited 2014 Nov 3]. http://www.who.int/mediacentre/news/statements/2014/ ebola-20140808/en/
- Osterholm MT, Moore KA, Kelley NS, Brosseau LM, Wong G, Murphy FA, et al. Transmission of Ebola viruses: what we know and what we do not know. mBiol. 2015;6 [cited 2016 Jan 19]. http://dx.doi: 10.1128/mBio.00137-15
- Bausch DG, Towner JS, Dowell SF, Kaducu F, Lukwiya M, Sanchez A, et al. Assessment of the risk of Ebola virus transmission from bodily fluids and fomites. J Infect Dis. 2007;196(Suppl 2):S142

 –7. http://dx.doi.org/10.1086/520545
- Rodriguez LL, De Roo A, Guimard Y, Trappier SG, Sanchez A, Bressler D, et al. Persistence and genetic stability of Ebola virus during the outbreak in Kikwit, Democratic Republic of the Congo, 1995. J Infect Dis. 1999;179(Suppl 1):S170–6. http://dx.doi.org/ 10.1086/514291
- ProMEDmail. Ebola virus disease—ex Africa (39): India, worldwide susp. or quarantined. 2014 Nov 18 [cited 2015 Dec 23]. http://www.promedmail.org, archive no. 20141118.2966874.
- Towner JS, Sealy TK, Ksiazek TG, Nichol ST. High-throughput molecular detection of hemorrhagic fever virus threats with applications for outbreak settings. J Infect Dis. 2007;196(Suppl 2):S205–12. http://dx.doi.org/10.1086/520601
- Ksiazek TG, Rollin PE, Williams AJ, Bressler DS, Martin ML, Swanepoel M, et al. Clinical virology of Ebola hemorrhagic fever (EHF): virus, virus antigen, and IgG and IgM antibody findings among EHF patients in Kikwit, Democratic Republic of the Congo, 1995. J Infect Dis. 1999;179(Suppl 1):S177–87. http://dx.doi.org/ 10.1086/514321
- Drosten C, Göttig S, Schilling S, Asper M, Panning M, Schmitz H, et al. Rapid detection and quantification of RNA of Ebola and Marburg viruses, Lassa virus, Crimean-Congo hemorrhagic fever virus, Rift Valley fever virus, dengue virus, and yellow fever virus by real-time reverse transcription-PCR. J Clin Microbiol. 2002;40:2323–30. http://dx.doi.org/10.1128/ JCM.40.7.2323-2330.2002
- O'Dempsey T, Khan SH, Bausch DG. Rethinking the discharge policy for Ebola convalescents in an accelerating epidemic. Am J Trop Med Hyg. 2015;92:238–9. http://dx.doi.org/10.4269/ ajtmh.14-0719
- Deen GF, Knust B, Broutet N, Sesay FR, Formenty P. Ross C et al. Ebola RNA persistence in semen of Ebola virus disease survivors—preliminary report. N Engl J Med. 2015 Oct 14 [cited 2015 Oct 20]. http://dx.doi.org/10.1056/NEJMoa1511410

Address for correspondence: Devendra T. Mourya, National Institute of Virology, Pune, 20-A, Dr. Ambedkar Rd, Pune (Maharashtra), Pin 411001, India; email: dtmourya@gmail.com, directorniv@gmail.com

Sustained Elevated Cytokine Levels during Recovery Phase of Mayaro Virus Infection

Dennis Tappe, José Vicente Pérez-Girón, Gudrun Just-Nübling, Gernot Schuster, Sergio Gómez-Medina, Stephan Günther, César Muñoz-Fontela, Jonas Schmidt-Chanasit

Author affiliations: Bernhard Nocht Institute for Tropical Medicine, Hamburg, Germany (D. Tappe, S. Günther, C. Muñoz-Fontela, J. Schmidt-Chanasit); German Centre for Infection Research, Hamburg (D. Tappe, S. Günther, C. Muñoz-Fontela, J. Schmidt-Chanasit); Leibniz Institute for Experimental Virology, Hamburg (J. Vicente Pérez-Girón, S. Gómez-Medina, C. Muñoz-Fontela); J.W. Goethe University Center for Infectious and Tropical Diseases, Frankfurt, Germany (G. Just-Nübling); Praxis Schuster, Reinhardshagen, Germany (G. Schuster)

DOI: http://dx.doi.org/10.3201/eid2204.151502

To the Editor: Mayaro virus (MAYV), a mosquitoborne alphavirus endemic to South America, causes a selflimiting febrile arthralgia syndrome closely resembling Chikungunya fever (1). MAYV has been detected increasingly as imported infections in international travelers returning to Europe and North America (2–9). Joint pain, the most prominent symptom, is often long-lasting (several months), sometimes incapacitating (4,6,7,9), and may recur (8). Arthralgia develops during the acute phase and symmetrically affects the wrists, ankles, and small joints of hands and feet. Joint swelling may occur initially, but permanent joint damage has not been described (5). The clinical disease and diagnostic procedures have been described (1-9), but immunologic parameters and their possible role in the clinical follow-up of patients (i.e., during the postacute long-lasting arthralgia period) remain to be investigated.

To further our knowledge of MAYV infection, we analyzed cytokine levels in serum samples from 6 travelers to South America who returned to Europe with Mayaro fever (MF). Two of the cases occurred during 2014; 4 occurred during 2011–2013 (2–5).

The 6 travelers comprised 2 men and 4 women who were 20–54 (median 36) years of age (online Technical Appendix Table, http://wwwnc.cdc.gov/EID/article/22/4/15-1502-Techapp1.pdf). The 2 most recent cases occurred in spring 2014 in a 28-year-old female student and a 54-year-old male physician. Serologic testing was performed for both patients at the Bernhard Nocht Institute and confirmed by virus neutralization testing (4).

The student had traveled for 3 weeks in Ecuador, visiting rainforest villages and hiking in the jungle. During her

stay, she had experienced myalgia of the forearms, arthralgia of fingers and toes, subfebrile but elevated body temperatures, and maculopapular exanthema. On examination in Germany, the student had no clinical signs of disease, but she reported arthralgia of the ankles and hands. Laboratory test results showed a slightly increased C-reactive protein level (6.2 mg/L, reference value <5 mg/L); liver and kidney values and blood count were within reference ranges. MAYV indirect immunofluorescence assay showed positive

IgM and IgG titers (1:320 and 1:2,560, respectively; cutoff for both was <1:20) (3). Acute MF was diagnosed. Two weeks later, follow-up serologic testing showed negative IgM but unchanged IgG titers. Arthralgia with stiffness lasted for 6 weeks.

The physician had traveled for 3 weeks through the jungle in Bolivia, during which time headache, myalgia, shivers, and fatigue developed, followed by foot arthralgia and maculopapular exanthema. On his return to Germany,

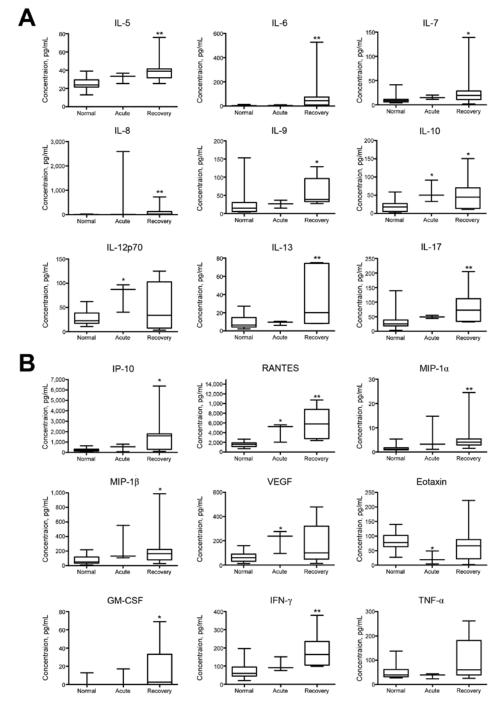

Figure. Changes in cytokine and growth factor levels in the acute and recovery phase of Mayaro fever. Box-and-whisker plots show median, upper and lower quartile, minimum, and maximum values. A) During the prolonged recovery phase, serum levels of interleukin (IL) 5-10, IL-13, and IL-17 were significantly elevated compared with levels for healthy controls. IL-10 levels were also significantly increased during the acute phase, as were IL-12p70 levels. B) Significantly increased serum concentrations of interferon-γ (IFN-γ)–induced protein 10 (IP-10), regulated on activation, normal T cell expressed and secreted (RANTES), macrophage inflammatory proteins (MIP) -1α and -1β , granulocytemacrophage colony-stimulating factor (GM-CSF), and IFN-y were detected in the prolonged recovery phase; significant elevations were also seen in the acute phase for RANTES and vascular endothelial growth factor (VEGF). Tumor necrosis factor α (TNF- α) concentrations showed a nonsignificant median decrease during the acute phase, whereas eotaxin levels were significantly decreased at that time. *p<0.05 and **p<0.01, versus values for healthy controls (Kruskal-Wallis test).

LETTERS

he was seen in an outpatient practice for persisting (2 months) bilateral foot pain. Laboratory test results showed C-reactive protein levels, and liver and kidney function values, and full blood count within reference ranges. MAYV indirect immunofluorescence assay was negative for IgM but positive for IgG (1:20,480). Postacute MAYV infection was diagnosed. Two months later, follow-up serologic testing showed unchanged titers. Arthralgia with pronounced morning stiffness lasted for 6 months.

After obtaining written consent from all patients, we subjected their serum samples to multiplex cytokine serum analyses (Bio-Rad Laboratories, Munich, Germany). Blood was drawn at different times after symptom onset (15–117 days). Serum samples were classified as acute (<30 days after symptom onset, n = 3) or postacute (>30days after symptom onset, with arthralgia, n = 8). Twenty serum samples from healthy blood donors were run in parallel. During the acute phase of MF, interleukin (IL) 10, IL-12p70, RANTES (regulated on activation, normal T cell expressed and secreted), and vascular endothelial growth factor concentrations for patients were significantly elevated compared with those for healthy controls (Figure). Furthermore, a significant decrease was noted for eotaxin levels during the acute phase of disease. In the postacute arthralgic recovery phase, concentrations of IL-5–10, IL-13, IL-17, IP-10 (interferon-γ-induced protein 10), RANTES, macrophage inflammatory proteins 1α and 1β, granulocytemacrophage colony-stimulating factor, and interferon-γ were significantly higher than those for healthy controls. TNF-α concentrations showed a nonsignificant median decrease during the acute phase (Figure). No significant changes in either phase were demonstrated for IL-1b, IL-2, IL-4, basic fibroblast growth factor, granulocyte colonystimulating factor, monocyte chemotactic protein 1, and platelet-derived growth factor β polypeptide levels (data not shown). Cytokine levels measured in the acute phase did not differ significantly from those measured in the recovery phase.

The most striking clinical feature of MF is long-lasting arthralgia, similar to that seen in chikungunya fever, which develops in the acute phase and persists thereafter. In the travel-associated cases, arthralgia lasted for 2 to >12 months. In the examined patients, the prolonged arthralgia recovery phase was paralleled by significantly increased proinflammatory cytokine levels, indicating ongoing inflammation, probably related to arthritis. Elevated levels of RANTES and IP-10 suggest T-cell recruitment, possibly reflecting virus persistence and replication, as described for the related Chikungunya virus (10). Thus, cytokine measurements may be helpful for monitoring patient symptoms, especially when signs of arthritis (swellings and redness) and elevated standard serum inflammatory parameters are no longer present. In our study, the picture of MF cytokine

elevations paralleled those described for Chikungunya virus infection (10); these elevated levels may help to elucidate the pathogenesis of MAYV-induced arthralgia. More immunology data are required to complete this evolving picture of viral arthralgia syndromes.

Acknowledgments

We thank Birgit Hüsing, Corinna Thomé, and Alexander Schlaphof for excellent technical assistance.

References

- Azevedo RS, Silva EV, Carvalho VL, Rodrigues SG, Nunes-Neto JP, Monteiro H, et al. Mayaro fever virus, Brazilian Amazon. Emerg Infect Dis. 2009;15:1830–2. http://dx.doi.org/ 10.3201/eid1511.090461
- Slegers CA, Keuter M, Günther S, Schmidt-Chanasit J, van der Ven AJ, de Mast Q. Persisting arthralgia due to Mayaro virus infection in a traveler from Brazil: is there a risk for attendants to the 2014 FIFA World Cup? J Clin Virol. 2014;60:317–9. http://dx.doi.org/10.1016/j.jev.2014.04.020
- Friedrich-Jänicke B, Emmerich P, Tappe D, Günther S, Cadar D, Schmidt-Chanasit J. Genome analysis of Mayaro virus imported to Germany from French Guiana. Emerg Infect Dis. 2014;20:1255–7. http://dx.doi.org/10.3201/eid2007.140043
- Theilacker C, Held J, Allering L, Emmerich P, Schmidt-Chanasit J, Kern WV, et al. Prolonged polyarthralgia in a German traveller with Mayaro virus infection without inflammatory correlates. BMC Infect Dis. 2013;13:369. http://dx.doi.org/10.1186/ 1471-2334-13-369
- Neumayr A, Gabriel M, Fritz J, Günther S, Hatz C, Schmidt-Chanasit J, et al. Mayaro virus infection in traveler returning from Amazon Basin, northern Peru. Emerg Infect Dis. 2012;18:695–6. http://dx.doi.org/10.3201/eid1804.111717
- Receveur MC, Grandadam M, Pistone T, Malvy D. Infection with Mayaro virus in a French traveller returning from the Amazon region, Brazil, January, 2010. Euro Surveill. 2010;15:19563.
- Hassing RJ, Leparc-Goffart I, Blank SN, Thevarayan S, Tolou H, van Doornum G, et al. Imported Mayaro virus infection in the Netherlands. J Infect. 2010;61:343–5. http://dx.doi.org/10.1016/j.jinf.2010.06.009
- Taylor SF, Patel PR, Herold TJ. Recurrent arthralgias in a patient with previous Mayaro fever infection. South Med J. 2005;98:484– 5. http://dx.doi.org/10.1097/01.SMJ.0000145879.14102.F4
- Tesh RB, Watts DM, Russell KL, Damodaran C, Calampa C, Cabezas C, et al. Mayaro virus disease: an emerging mosquitoborne zoonosis in tropical South America. Clin Infect Dis. 1999;28:67–73. http://dx.doi.org/10.1086/515070
- Rougeron V, Sam IC, Caron M, Nkoghe D, Leroy E, Roques P. Chikungunya, a paradigm of neglected tropical disease that emerged to be a new health global risk. J Clin Virol. 2015;64:144–52. http://dx.doi.org/10.1016/j.jcv.2014.08.032

Address for correspondence: Dennis Tappe, Bernhard Nocht Institute for Tropical Medicine, Bernhard-Nocht-Str. 74, 20359 Hamburg, Germany; email: tappe@bnitm.de