The Swedish Research Council provided financial support for this study, and it was also supported by the European Foundation Initiative into Neglected Tropical Diseases.

#### References

- 1. Amarasinghe A, Kuritsk JN, Letson GW, Margolis HS. Dengue virus infection in Africa. Emerg Infect Dis. 2011;17:1349–54.
- Leparc-Goffart I, Nougairede A, Cassadou S, Prat C, de Lamballerie X. Chikungunya in the Americas. Lancet. 2014;383:514. http://dx.doi.org/10.1016/S0140-6736(14)60185-9
- Weaver SC, Reisen WK. Present and future arboviral threats. Antiviral Res. 2010;85:328–45. http://dx.doi.org/10.1016/ j.antiviral.2009.10.008
- Crump JA, Morrissey AB, Nicholson WL, Massung RF, Stoddard RA, Galloway RL, et al. Etiology of severe non-malaria febrile illness in northern Tanzania: a prospective cohort study. PLoS Negl Trop Dis. 2013;7:e2324. http://dx.doi.org/10.1371/ journal.pntd.0002324
- Gubler DJ, Sather GE, Kuno G, Cabral JR. Dengue 3 virus transmission in Africa. Am J Trop Med Hyg. 1986;35:1280–4.
- Niklasson B, Liljestrand J, Bergstrom S, Peters CJ. Rift Valley fever: a sero-epidemiological survey among pregnant women in Mozambique. Epidemiol Infect. 1987;99:517–22. http://dx.doi.org/ 10.1017/S0950268800068011
- Lagerqvist N, Moiane B, Mapaco L, Fafetine J, Vene S, Falk KI. Antibodies against Rift Valley fever virus in cattle, Mozambique. Emerg Infect Dis. 2013;19:1177–9. http://dx.doi.org/10.3201/ eid1907.130332
- Vene S, Mangiafico J, Niklasson B. Indirect immunofluorescence for serological diagnosis of dengue virus infections in Swedish patients. Clin Diagn Virol. 1995;4:43–50. http://dx.doi.org/10.1016/ 0928-0197(94)00060-8
- Alm E, Lesko B, Lindegren G, Ahlm C, Soderholm S, Falk KI, et al. Universal single-probe RT-PCR assay for diagnosis of dengue virus infections. PLoS Negl Trop Dis. 2014;8:e3416. http://dx.doi.org/10.1371/journal.pntd.0003416
- Stiasny K, Kiermayr S, Holzmann H, Heinz FX. Cryptic properties of a cluster of dominant flavivirus cross-reactive antigenic sites. J Virol. 2006;80:9557–68. http://dx.doi.org/10.1128/JVI.00080-06

Address for correspondence: Birgitta Lesko, Public Health Agency of Sweden, Nobelsväg 18, SE-171 82 Solna, Sweden; email: Birgitta.Lesko@ki.se

# Hemorrhagic Diathesis in *Borrelia recurrentis* Infection Imported to Germany

## Christian Keller, Malte Zumblick, Katrin Streubel, Markus Eickmann, Daniela Müller, Martina Kerwat, Stephan Becker, Thomas Gress

Author affiliation: University Hospital Marburg, Marburg, Germany

#### DOI: http://dx.doi.org/10.32032/eid2205.151557

To the Editor: Relapsing fevers are paroxysmal bloodstream infections caused by spirochetes of the genus

*Borrelia*. Louseborne relapsing fever (LBRF; i.e., epidemic relapsing fever) is caused by *B. recurrentis* and transmitted by the human body louse (*Pediculus humanus*). Soft ticks of the Argasidae family (e.g., *Ornithodorus moubata*) are vectors for tickborne relapsing fever (TBRF) borreliae, which encompass several human-pathogenic species. In Europe, LBRF was epidemic in the early 20th century but is now rarely seen. We report an infection with *B. recurrentis* imported to Germany by a Somalian refugee who had high fever and hemoptysis and describe the process of molecular diagnosis.

In August 2015, an 18-year-old man sought asylum in Germany after travel through Somalia, Ethiopia, Sudan, Libva, and Italy. He reported general weakness and fever while in Libva,  $\approx 16$  days before seeking care, and started coughing up blood after arriving in Italy. At hospital admission in Germany, he had a temperature up to 40.4°C, cough, and hemoptysis; his suspected diagnosis was tuberculosis. No ectoparasites were reported or found on physical examination. Abnormal laboratory findings included relative neutrophilia (91% [reference 39%-77%]), thrombocytopenia (platelets  $112 \times 10^{3}$ /mL [reference 160–385 × 10<sup>3</sup>/mL]), and prolonged activated partial thromboplastin time (APTT) (Figure, panel A). Because of highly elevated levels of C-reactive protein (250 mg/L [reference <5 mg/L]) and procalcitonin (16.4  $\mu g/L$  [reference <0.5  $\mu g/L$ ]), the patient was treated with ceftriaxone (2g/d intravenously), metronidazole (500 mg/d intravenously), and paracetamol (acetaminophen). Repeated examinations of Giemsa-stained thick and thin blood slides were negative for malaria parasites. Blood cultures, tests for tuberculosis, and PCRs for Rift Valley fever, yellow fever, dengue, and chikungunya viruses also were negative. With antimicrobial therapy, the patient's fever declined within 12 hours, but platelet counts further decreased and APTT continued to increase (Figure, panel A).

The patient's symptoms and travel history raised suspicion of a spirochete infection. A plasma sample from his second day in the hospital tested positive for *Borrelia* spp. 16S DNA by real-time PCR (1). Retrospective microscopy revealed a low number of extracellular spirochetes in thin blood smears (Figure, panel B). The antimicrobial regimen was changed to doxycycline (100 mg  $2\times/d$ ) on day 7 after admission and, because species identification had not been completed, continued for 10 days. No signs of a Jarisch-Herxheimer reaction were seen. During days 4–9 after admission, APTT, platelet counts (Figure, panel A), and C-reactive protein values returned to normal, and the patient was discharged.

For species identification, we amplified the entire coding sequence of *glpQ* (glycerophosphodiester phosphodiesterase) with newly designed primers (online Technical Appendix, http://wwwnc.cdc.gov/EID/article/22/5/15-1557-Techapp1.pdf). The amplicon was 100% (1,002/1,002 bp)

# LETTERS

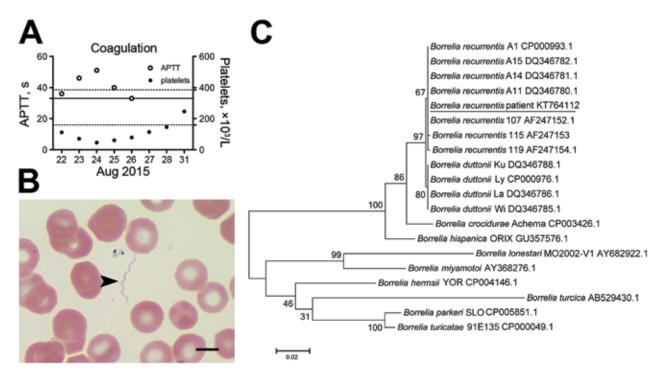

**Figure.** Laboratory findings of hemorrhagic diathesis in an 18-year-old Somalian refugee to Germany with *Borrelia recurrentis* infection, August 2015. A) Time course of coagulation parameters (thrombocytopenia and prolongation of activated partial thromboplastin time [APTT]). B) Extracellular spirochetes demonstrated by light microscopy (arrowhead). Representative image detail from thin blood smear, Giemsa stain. Scale bar indicates .5 mm. C) Molecular phylogenetic analysis of *B. recurrentis* detected in patient blood. Multiple alignment of complete *glpQ* sequence (1,002 bp) with published reference sequences was performed by using BioEdit 7.0.5.3 software (Ibis Biosciences, Carlsbad, CA, USA) and analyzed by MEGA6.06 (http://www.megasoftware.net). The evolutionary history was inferred by using maximum-likelihood method based on the Tamura-Nei model. Bootstrap values are shown at the node of branches (1,000 bootstrap replications). The complete *glpQ* sequence was deposited in GenBank under accession no. KT764112. Scale bar indicates nucleotide substitutions per site.

identical to *B. recurrentis* A1 (GenBank accession no. CP000993.1) and 99% identical (999/1,002 bp) to *B. duttonii* Ly (GenBank accession no. CP000976.1). A phylogenetic analysis that included 7 published *glpQ* sequences from *B. recurrentis* and 4 from *B. duttonii* suggested that the detected pathogen clustered with *B. recurrentis* and not *B. duttonii* (Figure, panel C).

Borreliae have been recognized as a frequent cause of febrile infections in West and East Africa (2). Data on the incidence in immigrants are not available, but the recent increase in asylum seekers from East Africa arriving in Central Europe has increased attention of *Borrelia* as a pathogen to be included in differential diagnoses of febrile infections (3,4). Because symptom onset in the patient we report occurred in Libya, he most likely acquired infection on the African continent, although local transmission in Europe can occur (4).

Blood slide examination, which would show spirochetes, is routinely requested to detect *Plasmodium* parasites, but its sensitivity in detecting borreliae is strikingly inferior to molecular tools (15%–56%, depending on laboratory conditions) (1). Pan-*Borrelia* real-time PCRs enable sensitive detection of DNA in blood samples, followed by sequencing (1) or confirmatory PCRs for relapsing fever Borrelia-specific genes (e.g., glpO) (5,6). B. recurrentis is genetically highly similar to B. duttonii, suggesting it might be a degraded subset of its tickborne counterpart rather than a distinct species (7). Yet, phylogeny of whole *glpQ* sequences enables separation of *B*. recurrentis from B. duttonii on the basis of distinct single-nucleotide variations. Alternatively, differentiation can be achieved by phylogenetic analysis of concatenated partial 16s, glpQ and flaB (flagellin) sequences (5). Differentiation between TBRF and LBRF is crucial for the correct clinical decision on therapy duration, independent of the antimicrobial substance chosen: at least 7 days of treatment is recommended for TBRF to prevent relapses after early invasion of spirochetes into the central nervous system (8), whereas a single-dose regimen is sufficient for LBRF (9), although longer treatment courses tend to be used.

In summary, our report emphasizes that LBRF can be complicated by pulmonary hemorrhages associated with impaired platelet and plasmatic coagulation (10), which can be mistaken for signs of tuberculosis. Considering the poor hygienic conditions among refugees, LBRF has become an important differential diagnosis in Europe in times of increasing migration.

## Acknowledgments

We thank the technician teams of the Institutes of Virology and Laboratory Medicine at the University Hospital Marburg for excellent technical assistance.

### References

- Parola P, Diatta G, Socolovschi C, Mediannikov O, Tall A, Bassene H, et al. Tick-borne relapsing fever borreliosis, rural Senegal. Emerg Infect Dis. 2011;17:883–5.
- Elbir H, Raoult D, Drancourt M. Relapsing fever borreliae in Africa. Am J Trop Med Hyg. 2013;89:288–92. http://dx.doi.org/ 10.4269/ajtmh.12-0691
- Wilting KR, Stienstra Y, Sinha B, Braks M, Cornish D, Grundmann H. Louse-borne relapsing fever (*Borrelia recurrentis*) in asylum seekers from Eritrea, the Netherlands, July 2015. Euro Surveill. 2015;20:pii: 21196. http://dx.doi.org/10.2807/1560-7917. ES2015.20.30.21196
- Lucchini A, Lipani F, Costa C, Scarvaglieri M, Balbiano R, Carosella S, et al. Louseborne relapsing fever among East African refugees, Italy, 2015. Emerg Infect Dis. 2016;22:298–301. http://dx.doi.org/10.3201/eid2202.151768
- Naddaf SR, Ghazinezhad B, Bahramali G, Cutler SJ. Phylogenetic analysis of the spirochete *Borrelia microti*, a potential agent of relapsing fever in Iran. J Clin Microbiol. 2012;50:2873–6. http://dx.doi.org/10.1128/JCM.00801-12
- Schwan TG, Battisti JM, Porcella SF, Raffel SJ, Schrumpf ME, Fischer ER, et al. Glycerol-3-phosphate acquisition in spirochetes: distribution and biological activity of glycerophosphodiester phosphodiesterase (GlpQ) among *Borrelia* species. J Bacteriol. 2003;185:1346–56. http://dx.doi.org/10.1128/ JB.185.4.1346-1356.2003
- Lescot M, Audic S, Robert C, Nguyen TT, Blanc G, Cutler SJ, et al. The genome of *Borrelia recurrentis*, the agent of deadly louse-borne relapsing fever, is a degraded subset of tick-borne *Borrelia duttonii*. PLoS Genet. 2008;4:e1000185. http://dx.doi.org/ 10.1371/journal.pgen.1000185
- Cadavid D, Barbour AG. Neuroborreliosis during relapsing fever: review of the clinical manifestations, pathology, and treatment of infections in humans and experimental animals. Clin Infect Dis. 1998;26:151–64. http://dx.doi.org/10.1086/516276
- Guerrier G, Doherty T. Comparison of antibiotic regimens for treating louse-borne relapsing fever: a meta-analysis. Trans R Soc Trop Med Hyg. 2011;105:483–90. http://dx.doi.org/10.1016/ j.trstmh.2011.04.004
- Bryceson AD, Parry EH, Perine PL, Warrell DA, Vukotich D, Leithead CS. Louse-borne relapsing fever. Q J Med. 1970;39: 129–70.

Address for correspondence: Christian Keller, Institute of Virology, University Hospital Marburg, Hans-Meerwein-Str 2, 35043 Marburg, Germany; email: christian.keller@staff.uni-marburg.de

# Crimean-Congo Hemorrhagic Fever Virus IgG in Goats, Bhutan

## Sonam Wangchuk, Sonam Pelden, Tenzin Dorji, Sangay Tenzin, Binay Thapa, Sangay Zangmo, Ratna Gurung, Kinzang Dukpa, Tenzin Tenzin

Author affiliations: Ministry of Health Public Health Laboratory, Thimphu, Bhutan (S. Wangchuk, S. Pelden, T. Dorji, B. Thapa, S. Zangmo); Ministry of Agriculture and Forests National Centre for Animal Health, Thimphu (S. Tenzin, R. Gurung, K. Dukpa, T. Tenzin)

### DOI: http://dx.doi.org/10.3201/eid2205.151777

To The Editor: Crimean-Congo hemorrhagic fever (CCHF) is a highly infectious tickborne disease caused by a high-risk group of viruses belonging to the family *Bunyaviridae* (1,2). In humans, the overall case-fatality rate of CCHF is  $\approx 30\%$ , but in severe and hospitalized patients, fatalities may be up to 80% (3,4). CCHF is widespread in various countries in Africa, Asia, and Europe; the virus had been identified in humans in China, Pakistan, and Afghanistan and has been recently reported for the first time in humans in India (4–7). Humans can be infected by bites from infected ticks, mainly of the *Hyalomma* genus; by unprotected contact with blood or tissue of viremic patients; or during slaughtering of infected animals. In addition, nosocomial infections are found in humans (1,4,8,9).

Fatal cases of CCHF in humans were confirmed in Ahmadabad in India in 2011, but a recent serosurvey in livestock showed that this disease has widespread serop-revalence in domestic animals across India (7-10). Bhutan shares a long, porous border with India, and animals and humans frequently cross the border. Comprehensive surveillance was needed to determine the presence of CCHF virus (CCHFV) in livestock in Bhutan and to assess risk for zoonotic infection in humans.

During October 2015, in collaboration with the National Centre for Animal Health Bhutan, we retrospectively tested serum samples collected during April–May 2015 from 81 goats and 92 cattle for CCHFV-specific IgG by using ELISA kits (Sheep/goat anti-CCHFV IgG ELISA kit and Cattle anti-CCHFV IgG ELISA kit; National Institute of Virology, Pune, India), as described (*10*). CCHFV IgG was detected in 31 (38.2%) goats; no cattle had positive results. The samples from goats, which were collected in early 2015 as part of surveillance of peste des petits ruminants, originated from the southern district of Sarpang, which shares a porous border with the state of Assam in India (Figure). The samples from cattle were collected