

Hemotropic *Mycoplasma* spp. in Aquatic Mammals, Amazon Basin, Brazil

Aricia Duarte-Benvenuto, Carlos Sacristán, Ana Carolina Ewbank, Irene Sacristán, Roberta Zamana-Ramblas, Waleska Gravena, Daniela M.D. Mello, Vera M. Ferreira da Silva, Miriam Marmontel, Vitor L. Carvalho, Juliana Marigo, José L. Catão-Dias

Author affiliations: University of São Paulo, São Paulo, Brazil (A. Duarte-Benvenuto, C. Sacristán, A.C. Ewbank, R. Zamana-Ramblas, J. Marigo, J.L. Catão-Dias); Centro de Investigación en Sanidad Animal, INIA-CSIC, Madrid, Spain (C. Sacristán, I. Sacristán); Universidade Federal do Amazonas, Coari, Brazil (W. Gravena); Instituto Nacional de Pesquisas da Amazônia, Manaus, Brazil (D.M.D. Mello, V.M. Ferreira da Silva); Instituto de Desenvolvimento Sustentável Mamirauá, Tefé, Brazil (M. Marmontel); Associação de Pesquisa e Preservação de Ecossistemas Aquáticos, Caucaia, Brazil (V.L. Carvalho)

DOI: <https://doi.org/10.3201/eid2812.220971>

Hemotropic *Mycoplasma* spp. (hemoplasmas) are uncultivable bacteria that infect mammals, including humans. We detected a potentially novel hemoplasma species in blood samples from wild river dolphins in the Amazon River Basin, Brazil. Further investigation could determine pathogenicity and zoonotic potential of the detected hemoplasma.

Hemotropic *Mycoplasma* spp. (hemoplasmas) are uncultivable, cell-wall-deficient, pleomorphic bacteria that infect mammals, including humans (1). Although previously linked to anemia, starvation, and death, especially among immunosuppressed humans and animals (2,3), most hemoplasma species have subclinical manifestations (1). Hemoplasmas are thought to be host specific, but some reports suggest interspecies transmission and zoonotic potential (3–5). In aquatic mammals, hemoplasmas have only been reported in California sea lions (*Zalophus californianus*) (6).

Amazon river dolphins (*Inia geoffrensis*), Bolivian river dolphins (*I. boliviensis*), and Amazonian manatees (*Trichechus inunguis*) are endemic to the Amazon Basin. Both dolphin species have been classified as endangered, and *T. inunguis* manatees are classified as vulnerable (7). Infectious disease studies in these species are scarce. We used 16S rRNA PCR to detect and characterize hemoplasmas among aquatic mammals from the Amazon Basin Region, Brazil.

We analyzed blood samples of 50 wild river dolphins, including 32 *I. geoffrensis* and 18 *I. boliviensis*

dolphins live captured in scientific expeditions (8), during 2015 in the Guaporé and Negro Rivers; 2017 in the Tapajós River; and 2020 near Balbina hydroelectric dam (Table). We performed field hematology on wild dolphins and also analyzed blood samples collected during health assessments of 25 *T. inunguis* manatees under human care in Manaus in February 2022 (Appendix Tables 1, 2, <https://wwwnc.cdc.gov/EID/article/28/12/22-0971-App1.pdf>).

We extracted DNA by using the DNeasy Blood & Tissue Kit (QIAGEN, <https://www.qiagen.com>), following manufacturer instructions. We screened samples for *Mycoplasma* spp. by 16S rRNA PCR targeting a 384-bp fragment (9). We subjected positive samples to PCR targeting a 1,400-bp fragment of 16S rRNA (10) and confirmed amplicons by sequencing in both directions.

We used GraphPad Prism version 5 (GraphPad Software, <https://www.graphpad.com>) to compare prevalence among host species, sampling sites, sampling year, age, and sex, and hematological values in infected and noninfected animals; we considered $p \leq 0.05$ statistically significant. We used the median joining method in PopART software (University of Otago, <https://www.popart.otago.ac.nz>) to generate a nucleotide sequence type network. We assessed phylogeographic structure among species and sampling sites by using pairwise fixation index tests (FSTs) in Arlequin (<http://cmpg.unibe.ch/software/arlequin3>), determining level of significance with 1,000 permutations, and using the nearest-neighbor statistic (S_{nn}) in DnaSP version 5 (Universitat de Barcelona, <http://www.ub.edu/dnasp>).

We detected *Mycoplasma* DNA in samples from 21 (65.6%, 95% CI 48.2%–83.0%) *I. geoffrensis* and 11 (61.1%, 95% CI 36.2%–86.1%) *I. boliviensis* dolphins. The percentage of *Inia* spp. dolphins testing hemoplasma-positive was higher than that reported for *Z. californianus* California sea lions (12.4%) (6). All manatees in our study tested PCR-negative for hemoplasma.

Mycoplasma nucleotide sequences from *Inia* spp. dolphins had <94.0% identity with the closest available sequence (GenBank accession no. CP003731), which was detected in alpacas (*Vicugna pacos*). We submitted 12 representative sequence types to GenBank (Table). Multilocus sequencing typing will be necessary to further characterize the *Mycoplasma* species we detected.

Among animals sampled, adult dolphins had significantly higher hemoplasma prevalence than did calves ($p = 0.0015$). We saw no statistically significant differences among remaining variables, including the hematologic parameters between hemoplasma-

positive and hemoplasma-negative dolphins; however, our sample size was small.

Network analyses differentiated the obtained nucleotide sequence types into 3 distinct groups: 1 comprises sequences of all *I. geoffrensis* dolphins samples from Balbina and Tapajós; the other 2, harbor sequences of all *I. boliviensis* dolphins samples from Guaporé, which are greatly divergent (Figure). Our analysis showed statistically significant differences among populations ($S_{nn} = 1.0$, $p = 0.0001$; $FST = 0.48$,

$p = 0.003$), confirming a geographic genetic structure. Haplotype diversity (Hd), average number of nucleotide differences (K), and nucleotide diversity (π) were higher among animals from Guaporé compared with the other 2 sites. For Guaporé, Hd was 0.82, K 43.6, and π 0.03; for Tapajós, Hd was 0.4, K 0.4, and π 0.0003; and for Balbina, Hd was 0.44, K 0.71, and π 0.0005. We also noted that *Mycoplasma* among host species shared genetic structure that differed between the 2 *Inia* species ($S_{nn} = 1.0$, $p = 0.0001$; $FST = 0.43$,

Table. Epidemiologic and molecular data of Hemotropic *Mycoplasma* spp. in aquatic mammals, Amazon Basin, Brazil*

| Sample no. | Species | Age class/sex | Capture date | River | Hemoplasma detection | GenBank accession no. |
|------------|-------------------------|---------------|--------------|---------|----------------------|-----------------------|
| 1 | <i>Inia geoffrensis</i> | Adult/F | 2017 Oct 6 | Tapajós | Y | ON711292 |
| 2 | <i>I. geoffrensis</i> | Calf/M | 2017 Oct 6 | Tapajós | N | NA |
| 3 | <i>I. geoffrensis</i> | Adult/M | 2017 Oct 7 | Tapajós | N | NA |
| 4 | <i>I. geoffrensis</i> | Juvenile/M | 2017 Oct 8 | Tapajós | N | NA |
| 5 | <i>I. geoffrensis</i> | Juvenile/F | 2017 Oct 10 | Tapajós | Y | ON721292 |
| 6 | <i>I. geoffrensis</i> | Adult/M | 2017 Oct 10 | Tapajós | Y | ON721292 |
| 7 | <i>I. geoffrensis</i> | Adult/M | 2017 Oct 10 | Tapajós | Y | ON721292 |
| 8 | <i>I. geoffrensis</i> | Adult/M | 2017 Oct 11 | Tapajós | Y | ON721300 |
| 9 | <i>I. geoffrensis</i> | Adult/M | 2017 Oct 11 | Tapajós | Y | ON721302 |
| 10 | <i>I. boliviensis</i> | Adult/M | 2015 Feb 6 | Guaporé | Y | ON721303 |
| 11 | <i>I. boliviensis</i> | Calf/M | 2015 Sept 22 | Guaporé | Y | ON721296 |
| 12 | <i>I. boliviensis</i> | Adult/M | 2015 Sept 22 | Guaporé | N | NA |
| 13 | <i>I. boliviensis</i> | Adult/F | 2015 Sept 22 | Guaporé | Y | ON721301 |
| 14 | <i>I. boliviensis</i> | Juvenile/F | 2015 Sept 22 | Guaporé | N | NA |
| 15 | <i>I. boliviensis</i> | Juvenile/M | 2015 Sept 22 | Guaporé | N | NA |
| 16 | <i>I. boliviensis</i> | Adult/F | 2015 Sept 23 | Guaporé | N | NA |
| 17 | <i>I. boliviensis</i> | Calf/M | 2015 Sept 23 | Guaporé | N | NA |
| 18 | <i>I. boliviensis</i> | Adult/F | 2015 Sept 23 | Guaporé | Y | ON721296 |
| 19 | <i>I. boliviensis</i> | Adult/M | 2015 Sept 23 | Guaporé | Y | ON721301 |
| 20 | <i>I. boliviensis</i> | Adult/M | 2015 Sept 24 | Guaporé | Y | ON721297 |
| 21 | <i>I. boliviensis</i> | Juvenile/M | 2015 Sept 24 | Guaporé | N | NA |
| 22 | <i>I. boliviensis</i> | Juvenile/M | 2015 Sept 25 | Guaporé | N | NA |
| 23 | <i>I. boliviensis</i> | Adult/M | 2015 Sept 26 | Guaporé | Y | ON121301 |
| 24 | <i>I. boliviensis</i> | Adult/F | 2015 Sept 27 | Guaporé | Y | ON721296 |
| 25 | <i>I. boliviensis</i> | Adult/M | 2015 Sept 27 | Guaporé | Y | ON121301 |
| 26 | <i>I. boliviensis</i> | Adult/M | 2015 Sept 27 | Guaporé | Y | ON711298 |
| 27 | <i>I. boliviensis</i> | Adult/M | 2015 Sept 27 | Guaporé | Y | ON721297 |
| 28 | <i>I. geoffrensis</i> | Calf/M | 2015 | Negro | N | NA |
| 29 | <i>I. geoffrensis</i> | Adult/F | 2020 Dec 2 | Balbina | Y | ON721299 |
| 30 | <i>I. geoffrensis</i> | Calf/F | 2020 Dec 2 | Balbina | N | NA |
| 31 | <i>I. geoffrensis</i> | Juvenile/M | 2020 Dec 2 | Balbina | N | NA |
| 32 | <i>I. geoffrensis</i> | Adult/M | 2020 Dec 2 | Balbina | Y | ON721299 |
| 33 | <i>I. geoffrensis</i> | Adult/M | 2020 Dec 2 | Balbina | N | NA |
| 34 | <i>I. geoffrensis</i> | Juvenile/M | 2020 Dec 3 | Balbina | Y | ON721299 |
| 35 | <i>I. geoffrensis</i> | Adult/M | 2020 Dec 3 | Balbina | N | NA |
| 36 | <i>I. geoffrensis</i> | Juvenile/M | 2020 Dec 3 | Balbina | Y | ON721299 |
| 37 | <i>I. geoffrensis</i> | Juvenile/M | 2020 Dec 4 | Balbina | N | NA |
| 38 | <i>I. geoffrensis</i> | Juvenile/M | 2020 Dec 4 | Balbina | N | NA |
| 39 | <i>I. geoffrensis</i> | Juvenile/F | 2020 Dec 4 | Balbina | Y | ON721299 |
| 40 | <i>I. geoffrensis</i> | Juvenile/M | 2020 Dec 4 | Balbina | Y | ON721299 |
| 41 | <i>I. geoffrensis</i> | Adult/M | 2020 Dec 4 | Balbina | Y | ON721299 |
| 42 | <i>I. geoffrensis</i> | Juvenile/M | 2020 Dec 4 | Balbina | Y | ON721295 |
| 43 | <i>I. geoffrensis</i> | Juvenile/M | 2020 Dec 5 | Balbina | Y | ON721299 |
| 44 | <i>I. geoffrensis</i> | Juvenile/M | 2020 Dec 5 | Balbina | Y | ON721299 |
| 45 | <i>I. geoffrensis</i> | Adult/M | 2020 Dec 5 | Balbina | Y | ON721293 |
| 46 | <i>I. geoffrensis</i> | Juvenile/M | 2020 Dec 5 | Balbina | Y | ON721293 |
| 47 | <i>I. geoffrensis</i> | Juvenile/M | 2020 Dec 5 | Balbina | Y | ON721299 |
| 48 | <i>I. geoffrensis</i> | Juvenile/M | 2020 Dec 5 | Balbina | Y | ON721299 |
| 49 | <i>I. geoffrensis</i> | Adult/M | 2020 Dec 6 | Balbina | Y | ON721294 |
| 50 | <i>I. geoffrensis</i> | Juvenile/M | 2020 Dec 6 | Balbina | N | NA |

*Amazon river dolphins (*I. geoffrensis*) and Bolivian river dolphins (*I. boliviensis*) were live captured in scientific expeditions in Guaporé, Tapajós, and Negro rivers, and at the Balbina hydroelectric dam. NA, not applicable.

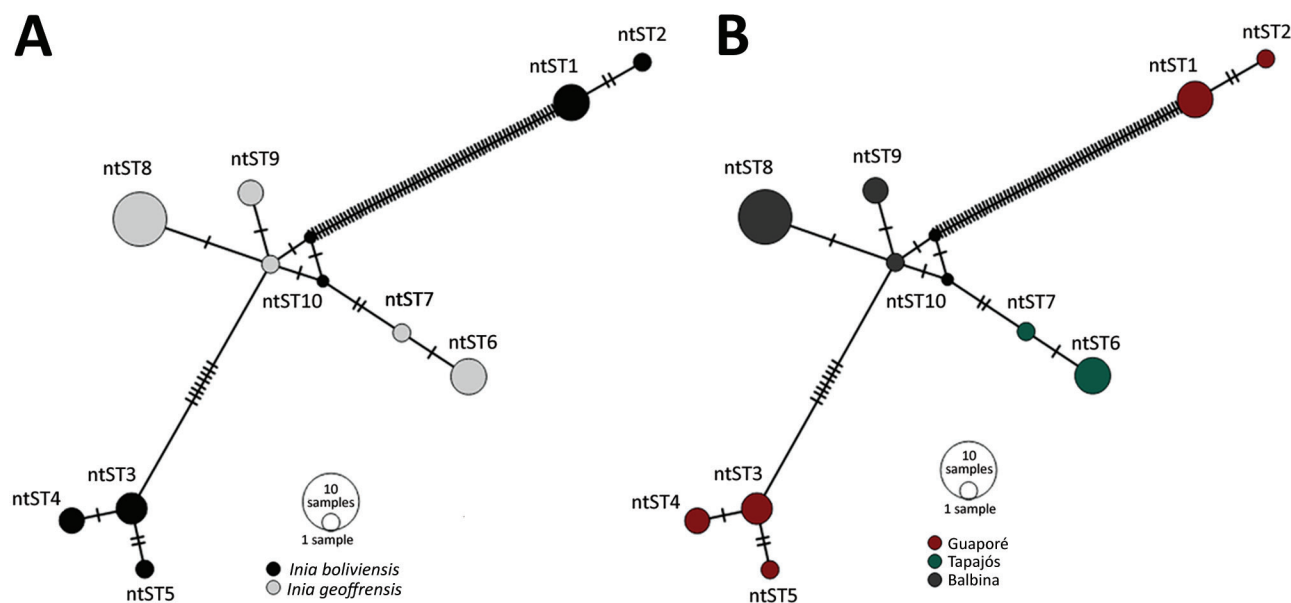

Figure. ntST network analyses of hemotropic *Mycoplasma* spp. (hemoplasmas) from aquatic mammals, Amazon Basin, Brazil. We noted hemoplasmas divergence between 2 dolphin species (A) and sampling sites (B). The analysis differentiated the retrieved hemoplasmas nucleotide sequence types in 3 distinct groups: 1 group comprised all sequences obtained from Amazon river dolphins (*Inia geoffrensis*) from the Balbina Dam and Tapajós River; the other 2 harbored all sequences from Bolivian river dolphins (*I. boliviensis*) from the Guaporé River. ntST, nucleotide sequence type.

$p = 0.000$). The genetic structure difference between the species and sites likely reflects geographic separation of the studied populations (Appendix Figure 1). However, geographic separation does not explain the hemoplasma divergence between the 2 sequence types collected from *I. boliviensis* dolphins. All retrieved sequences clustered together and with other hemoplasma sequences of unknown pathogenicity (Appendix Figure 2).

Our findings indicate that aquatic mammals can be infected by hemoplasmas, but epidemiology remains unknown. In terrestrial mammals, hematophagous vectors are the main proposed transmission route (1). *T. inunguis* manatees in our study tested hemoplasma-negative despite being housed in tanks close to the forest without vector protection. This finding suggests food could be a transmission route among aquatic mammals because river dolphins are piscivorous and manatees are herbivorous. Also, 5 female dolphins captured with calves tested positive, but the calves tested negative, which might exclude vertical transmission. Endoparasitism or direct contact are other possible transmission routes.

In conclusion, we detected hemoplasmas in *I. geoffrensis* and *I. boliviensis* river dolphins. Pathogenicity and zoonotic potential require further investigation, but the high hemoplasma prevalence in adult mammals and detection among animals over several

years suggest hemoplasma endemicity in these dolphin populations.

This study was funded by Brazilian National Council for Scientific and Technological Development (scholarship no. 141868/2019-8 and fellowship no. 304999-18), Fundação de Amparo à Pesquisa do Estado de São Paulo (scholarship no. 2016/20956-0 and grant no. 2018/25069-7), and by the Juan the la Cierva incorporación and formación fellowship nos. IJC2020-046019-I and FJC2020-046311-1, the Coordination for the Improvement of Higher Education Personnel (CAPES) and the Small Grant in Aid of Research from the Society for Marine Mammalogy.

The Amazon river dolphins from the Tapajós River were sampled as part of the South American River Dolphin (SARDI) integrated strategy for the conservation funded by the World Wildlife Fund. The Amazon river dolphins from Negro River were sampled as part of Projeto Mamíferos Aquáticos da Amazonia, sponsored by Ampa/Petrobras Socioambiental. All study samples were collected in full compliance with specific federal permits issued by the Brazil Ministry of Environment (MMA) and the Chico Mendes Institute for Biodiversity Conservation (ICMBio) and approved by the Biodiversity Information and Authorization System (SISBIO authorization nos. 31226-1/2, 47780-4, 49597-1, 60171-1, 72608-1, and 76904-3.), and ABIO no. 1169/2019, ICMBio/MMA (authorization no. 13157), and SISGEN authorization no. AAF009C.

About the Author

Dr. Duarte-Benvenuto is a veterinarian and a doctorate student at the Laboratory of Wildlife Comparative Pathology in University of São Paulo, Brazil. Her primary research interest is wildlife disease and conservation, especially of aquatic mammals.

References

1. Millán J, Di Cataldo S, Volokhov DV, Becker DJ. Worldwide occurrence of haemoplasmas in wildlife: Insights into the patterns of infection, transmission, pathology and zoonotic potential. *Transbound Emerg Dis*. 2020;68:3236–56.
2. Sykes JE, Tasker S. Hemoplasma infections. In: Sykes JE, editor. *Canine and feline infectious diseases*. St. Louis: Saunders; 2013. p. 390–398.
3. Descoux E, Mediannikov O, Gourinat A.C., Colot J, Chauvet M, Mermoud I, et al. Flying fox hemolytic fever, description of a new zoonosis caused by *Candidatus Mycoplasma haemohominis*. *Clin Infect Dis*. 2021;73:e1445–52. <https://doi.org/10.1093/cid/ciaa1648>
4. Pires dos Santos A, Pires dos Santos R, Biondo AW, Dora JM, Goldani LZ, Tostes de Oliveira S, et al. Hemoplasma infection in HIV-positive patient, Brazil. *Emerg Infect Dis*. 2008;14:1922–4. <https://doi.org/10.3201/eid1412.080964>
5. Sacristán I, Acuña F, Aguilar E, García S, López MJ, Cevidanes A, et al. Assessing cross-species transmission of hemoplasmas at the wild-domestic felid interface in Chile using genetic and landscape variables analysis. *Sci Rep*. 2019;9:16816. <https://doi.org/10.1038/s41598-019-53184-4>
6. Volokhov DV, Norris T, Rios C, Davidson MK, Messick JB, Gulland FM, et al. Novel Hemotrophic mycoplasma identified in naturally infected California sea lions (*Zalophus californianus*). *Vet Microbiol*. 2011;149:262–8. <https://doi.org/10.1016/j.vetmic.2010.10.026>
7. International Union for Conservation of Nature and Natural Resources. The IUCN red list of threatened species [cited 2021 Jun 18]. <https://www.iucnredlist.org>
8. da Silva VMF, Martin AR. A study of the Boto, or Amazon River Dolphin (*Inia geoffrensis*), in the Mamirauá Reserve, Brazil: operation and techniques. *Occas Pap IUCN Species Surviv Comm*. 2001;23:121–30.
9. Cabello J, Altet L, Napolitano C, Sastre N, Hidalgo E, Dávila JA, et al. Survey of infectious agents in the endangered Darwin's fox (*Lycalopex fulvipes*): high prevalence and diversity of Hemotrophic mycoplasmas. *Vet Microbiol*. 2013;167:448–54. <https://doi.org/10.1016/j.vetmic.2013.09.034>
10. Harasawa R, Orusa R, Giangaspero M. Molecular evidence for Hemotropic mycoplasma infection in a Japanese badger (*Meles meles anakuma*) and a raccoon dog (*Nyctereutes procyonoides viverrinus*). *J Wildl Dis*. 2014;50:412–5. <https://doi.org/10.7589/2013-09-229>

Address for correspondence: Aricia Duarte-Benvenuto, Laboratório de Patologia Experimental e Comparada, 87 Prof. Dr. Orlando Marques de Paiva Ave, São Paulo 05508270, Brazil; email address: aricia.benvenuto@gmail.com

Human Thelaziosis Caused by *Thelazia callipaeda* Eyeworm, Hungary

Hajnalka Juhász, Géza Thury, Mária Szécsényi, Edit Tóth-Molnár, Katalin Burián, Zoltán Deim, Gabriella Terhes

Author affiliation: University of Szeged, Szeged, Hungary\

DOI: <https://doi.org/10.3201/eid2812.220757>

Ocular infections with *Thelazia callipaeda* eyeworms in Europe have become more common. We report a case in Hungary caused by *T. callipaeda* eyeworms in a 45-year-old woman who had no travel history abroad.

Thelazia spp. (Spirurida, Thelaziidae) are vectorborne zoonotic nematodes that can parasitize conjunctiva and surrounding structures of wild and domestic animals as well as humans (1). Before 2022, a total of 16 species of *Thelazia* had been described; 3 species, *T. callipaeda*, *T. californiensis*, and *T. gulosa*, are known to infect humans. *T. callipaeda* nematodes, commonly known as eyeworms, cause autochthonous cases in Europe (2). The earliest reported endemic infection in Europe was detected in a dog in the Piedmont region of Italy in 1989. Since then, several animal and human cases have been documented throughout Europe (Appendix Table 1, <https://wwwnc.cdc.gov/EID/article/28/12/22-0757-App1.pdf>) (1–4). In Europe, under natural conditions, the only known vector and intermediate host of *T. callipaeda* eyeworms is the lachryphagous male *Phortica variegata* fly (1,5). The biologic activity of the fly is affected by temperature (20°C–25°C) and relative humidity (50%–75%) (1,6). The most common clinical manifestations of *T. callipaeda* infections are lacrimation, foreign body sensation, itchiness, conjunctivitis, and follicular hypertrophy of the conjunctiva; the affected eye may also show severe keratitis and corneal ulceration. Treatment of this infection in humans is primarily the mechanical removal of worms, which is more difficult in their immature stages (7).

In Hungary, *T. callipaeda* infection has been described in dogs (3). We report a case of conjunctivitis in a human caused by *T. callipaeda* eyeworms. Our goal is to draw the scientific community's attention to this spillover event.

A 45-year-old woman in Hungary was referred to an ophthalmologist in September 2020; she had a foreign-body sensation and redness in her left eye for a

Hemotropic *Mycoplasma* spp. in Aquatic Mammals, Amazon Basin, Brazil

Appendix

Appendix Table 1. Hematology of Amazon river dolphins (*Inia geoffrensis*) captured in Balbina in 2020 in a study of Hemotropic mycoplasma in Aquatic Mammals, Amazon Basin, Brazil*

| Sample no. | RBC, $\times 10^{12}/L$ | Hct, L/L | MVC, fL | Cells $\times 10^9/L$ | | | | | | | |
|------------|-------------------------|-----------|---------|-----------------------|-----------|--------------|----------------|-----------|----------------|----------------|----------|
| | | | | Platelets | Leuk | Monocyte (%) | Neutrophil (%) | Band (%) | Lymphocyte (%) | Eosinophil (%) | Baso (%) |
| 29 | 3.44 | 0.40 | 107.24 | ND | 8.45 | 0.34 (4) | 4.14 (49) | 0 | 3.21 (38) | 0.76 (9) | 0 |
| 30 | 3.67 | 0.36 | 104.65 | ND | 10.7 | 0.74 (7) | 7.28 (68) | 0 | 2.46 (23) | 0.21 (2) | 0 |
| 31 | 3.18 | 0.38 | 103.54 | ND | 8.9 | 0.27 (3) | 4.72 (53) | 0 | 2.85 (32) | 1.07 (12) | 0 |
| 32 | 3.99 | 0.36 | 113.21 | ND | 9.85 | 0.30 (3) | 6.30 (64) | 0 | 1.08 (11) | 2.17 (22) | 0 |
| 33 | 3.11 | 0.38 | 95.24 | ND | 13.85 | 0.55 (4) | 10.25 (74) | 0 | 1.39 (10) | 1.66 (12) | 0 |
| 34 | 3.31 | 0.38 | 122.19 | 300 | 10.65 | 0.11 (1) | 6.60 (62) | 0.11 (1) | 1.92 (18) | 1.92 (18) | 0 |
| 35 | 2.88 | 0.38 | 114.80 | 352 | 7.35 | 0.15 (2) | 4.19 (57) | 0 | 1.25 (17) | 1.76 (24) | 0 |
| 36 | 4.52 | 0.38 | 135.42 | 280 | 10 | 0.30 (3) | 7.60 (76) | 0.1 (1) | 1.60 (16) | 0.40 (4) | 0 |
| 37 | 3.47 | 0.39 | 88.50 | 190 | 10.05 | 0.20 (2) | 6.43 (64) | 0 | 1.91 (19) | 1.51 (15) | 0 |
| 38 | 3.49 | 0.40 | 109.51 | 60 | 6.5 | 0.13 (2) | 4.29 (66) | 0.07 (1) | 1.17 (18) | 0.91 (14) | 0 |
| 39 | 3.16 | 0.38 | 108.88 | 256 | 9.5 | 0.38 (4) | 6.75 (71) | 0 | 1.81 (19) | 0.57 (6) | 0 |
| 40 | 3.68 | 0.38 | 129.75 | 190 | 7.75 | 0.31 (4) | 3.49 (45) | 0 | 2.33 (30) | 1.63 (21) | 0 |
| 41 | 3.02 | 0.41 | 95.11 | 110 | 10.6 | 0.32 (3) | 7.53 (71) | 0 | 1.70 (16) | 1.06 (10) | 0 |
| 42 | 2.78 | 0.35 | 139.07 | 298 | 7.1 | 0.14 (2) | 4.69 (66) | 0 | 0.57 (8) | 1.70 (24) | 0 |
| 43 | 3.22 | 0.42 | 136.69 | 292 | 8.85 | 0.35 (4) | 5.31 (60) | 0 | 1.68 (19) | 1.50 (17) | 0 |
| 44 | 3.64 | 0.38 | 111.80 | 154 | 5.8 | 0.12 (2) | 3.48 (60) | 0 | 1.22 (21) | 0.99 (17) | 0 |
| 45 | 3.64 | 0.36 | 104.40 | 194 | 7.8 | 0.39 (5) | 4.29 (55) | 0 | 1.95 (25) | 1.17 (15) | 0 |
| 46 | 3.3 | 0.38 | 104.40 | 336 | 9.5 | 0.38 (4) | 5.80 (61) | 0 | 0.86 (9) | 2.47 (26) | 0 |
| 47 | 4.47 | 0.40 | 121.21 | 234 | 12.35 | 0.12 (1) | 6.92 (56) | 0 | 2.10 (17) | 3.21 (26) | 0 |
| 48 | 3.37 | 0.41 | 91.72 | 166 | 14.5 | 0.58 (9) | 10.44 (72) | 0 | 1.31 (9) | 2.18 (15) | 0 |
| 49 | 3.13 | 0.40 | 118.69 | 346 | 6.85 | 0.41 (18) | 4.11 (60) | 0 | 1.23 (18) | 1.10 (16) | 0 |
| 50 | 3.44 | 0.35 | 111.82 | 150 | 8.95 | 0.36 (11) | 6.62 (74) | 0 | 0.98 (11) | 0.98 (74) | 0 |
| Ref† | 3.77–4.01 | 0.39–0.40 | 101–107 | 277–317 | 15.8–17.4 | 0.35–1.04 | 7.64–8.91 | 0.14–0.24 | 5.68–6.91 | 2.04–2.79 | ND |
| | | | | | | 2.47–3.24 | 46.16–49.65 | 0.83–1.30 | 33.41–36.75 | 11.86–14.27 | |

*Hematology performed according to conventional techniques for manual cell counting in mammals. Baso, basophil; HCT, hematocrit; Leuk, leukocyte count; MVC, mean corpuscular volume; RBC, red blood cell count; Ref, reference range.

†Mello DMDd, da Silva VMF. Hematologic profile of Amazon river dolphins *Inia geoffrensis* and its variation during acute capture stress. PLoS ONE. 2019;14(12):e0226955.

Appendix Table 2. Epidemiologic data and outcome of Amazonian manatees (*Trichechus inunguis*) under human care in Manaus (Amazonas state, Brazil) in a study of Hemotropic mycoplasma in Aquatic Mammals, Amazon Basin, Brazil*

| Sample no. | Age class | Sex | Year of rescue | Outcome |
|------------|-----------|-----|----------------|----------------------|
| 1 | Calf | F | 2020 | Under rehabilitation |
| 2 | Juvenile | F | 2019 | Under rehabilitation |
| 3 | Juvenile | F | 2019 | Under rehabilitation |
| 4 | Juvenile | M | 2019 | Under rehabilitation |
| 5 | Adult | F | 1974 | Under rehabilitation |
| 6 | Juvenile | F | 2019 | Under rehabilitation |
| 7 | Juvenile | M | 2018 | Under rehabilitation |
| 8 | Juvenile | M | 2019 | Under rehabilitation |
| 9 | Adult | F | 2005 | Under rehabilitation |
| 10 | Adult | F | 2002 | Permanent resident |
| 11 | Juvenile | M | 2016 | Under rehabilitation |
| 12 | Calf | M | 2019 | Under rehabilitation |
| 13 | Juvenile | M | 2019 | Under rehabilitation |
| 14 | Calf | M | 2019 | Under rehabilitation |
| 15 | Adult | F | 1984 | Under rehabilitation |
| 16 | Juvenile | F | 2019 | Under rehabilitation |
| 17 | Adult | F | 1984 | Under rehabilitation |
| 18 | Calf | M | 2020 | Under rehabilitation |
| 19 | Calf | F | 2020 | Under rehabilitation |
| 20 | Juvenile | M | 2019 | Under rehabilitation |
| 21 | Adult | M | 2021 | Under rehabilitation |
| 22 | Adult | F | 2013 | Under rehabilitation |
| 23 | Juvenile | M | 2020 | Under rehabilitation |
| 24 | Juvenile | F | 2019 | Under rehabilitation |
| 25 | Juvenile | M | 2018 | Under rehabilitation |
| 26 | Adult | M | 2007 | Under rehabilitation |



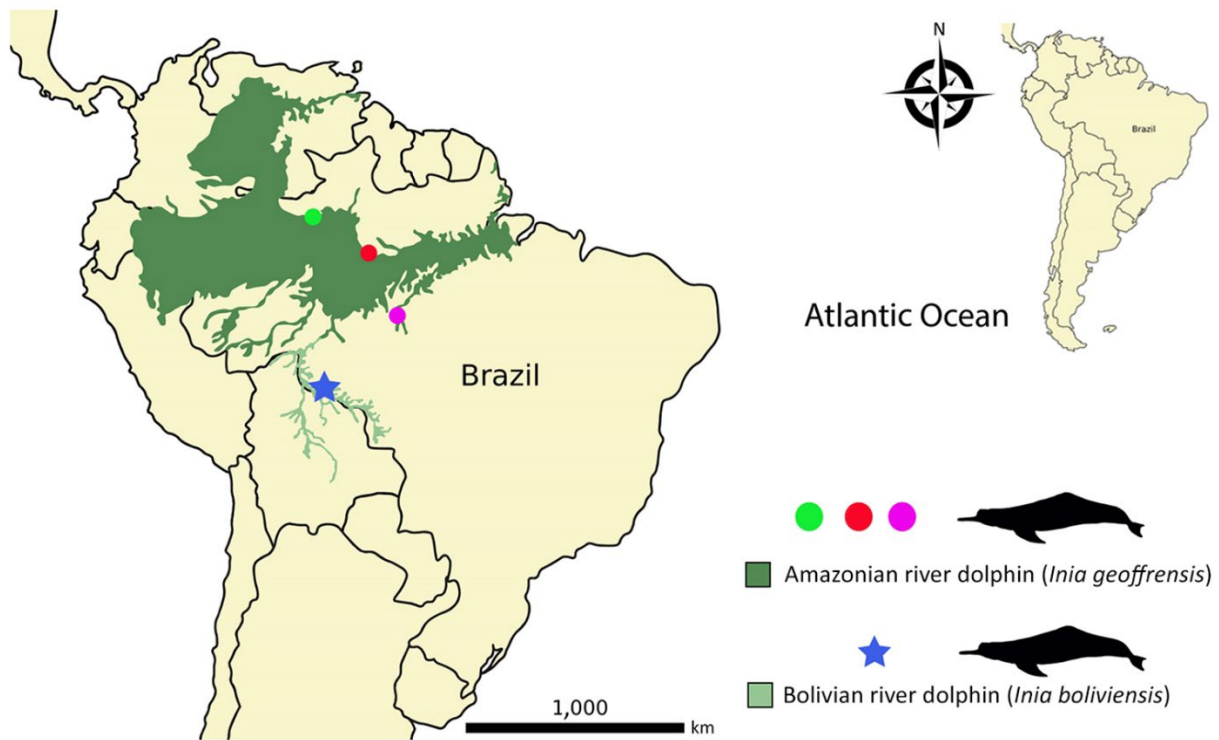

Appendix Figure 1. Map of sampling sites in a study of Hemotropic mycoplasma in aquatic mammals, Amazon Basin, Brazil. Inset shows the location of the study area in South America. Dark green area indicates range of Amazon river dolphins (*Inia geoffrensis*), which we captured and sampled in 3 locations: Negro River (green dot), Balbina Dam (red dot), and Tapajós River (pink dot). Light green area indicates range of Bolivian river dolphins (*I. boliviensis*), which we captured and sampled from the Guaporé River (blue star).

