# Rift Valley Fever Virus Infection among French Troops in Chad

To the Editor: During the rainy season every year, outbreaks of selflimiting nonmalarious febrile syndromes have occurred in French military troops on duty in Chad. To determine the cause of these syndromes, the Tropical Medicine Institute of the French Army Medical Corps implemented an arbo-virus surveillance program in Marseille.

During summer 2001, we collected samples from 50 soldiers who had a febrile illness. All blood spot samples tested negative by enzyme-linked immunosorbent assay (ELISA) for certain antigens (i.e., dengue virus, West Nile virus, Chikungunya virus, and Wesselsbron virus). However, after co-culture of 31 peripheral blood lymphocyte samples with C6/36 and Vero cell lines collected in NDjamena, Chad, in August to September 2001, two strains of Rift Valley fever virus (RVFV) were isolated and identified by using indirect immunofluorescence with a specific mouse ascitic fluid and by using reverse transcriptase-polymerase chain reaction (RT-PCR) and sequencing. In retrospective testing, we found that all serum specimens tested by ELISA for RVFV-specific immunoglobulin (Ig) M and IgG were negative. The second serum samples from the two case-patients with these strains, collected 2 months later, were strongly positive (IgM 1/200,000; IgG 1/5,000).

Rift Valley fever, a febrile disease that affects livestock and humans, is transmitted by mosquitoes and caused by a virus (genus: *Phlebovirus*, family: *Bunyaviridae*) that can persist in nature in contaminated eggs. The virus was first isolated in Kenya in 1930 (1) and is endemic in the region. In Chad, the disease was first reported

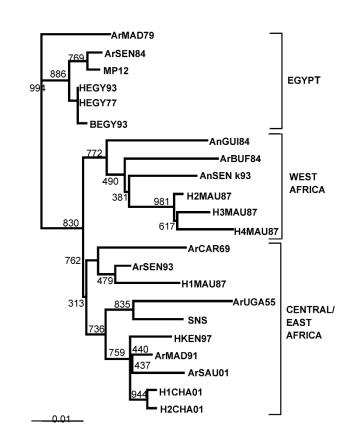

Figure. NSs-based phylogenetic tree of Rift Valley fever virus strains. Values indicate the bootstrap support of the nodes. Strains isolated in Chad are designated H1CHA01 and H2CHA01, according to the previous abbreviation guidelines (7,8). EMBL accession nos. AJ504997 and AJ504998. SNS, Smithburn strain. Branch lengths are proportional to the number of substitutions per site.

in 1967 at the same time as in Cameroon (2); no strain was isolated at that time. Since 1977, RVFV infection resulted in 600 deaths in Egypt (3), 300 in Mauritania in 1987 (4), and 200 in Saudi Arabia and Yemen (5,6) in 2000 to 2001.

To characterize these RVFV strains, parts of the three genome segments (L, M, and S) were amplified by using RT-PCR and sequenced as described (7,8). The figure shows the phylogenic tree constructed from the sequence of the region coding for NSs in the S segment, by using the neighbor-joining method implemented in Clustal W (version 1.6; available from: URL: http://www-igbmc.u-strasbg.fr/BioInfo/ClustalW/clustalw. html). The two strains identified in Chad are quite similar. They are located within the East/Central lineage established previously (6,7), which contains the virus that circulated in Madagascar (1991), Kenya (1997-1998), and Yemen and Saudi Arabia (2000-2001) (9,10). Sequencing of the region in the M and L segments led to the same clustering (not shown), suggesting that this virus did not evolve by reassortment. Deter-mining the origin of the virus is difficult, but its genetic properties suggest that this strain has a Kenyan origin. Before this isolation, no RVFV strains from Chad had been genetically characterized. This strain may be endemic in this region of Central Africa, or the RVFV strain circulating in the Eastern countries may have been transported outside of the territory (which was likely the case in Yemen and Saudi Arabia in

### LETTERS

2000) (9,10). Of the two case-patients, one soldier did not leave NDjamena during his 3-month tour of duty, whereas the other had been in contact with livestock in a flooded area before onset of symptoms. Contamination may have occurred through infected animals or mosquitoes, although sheep living in the area did not show any sign of disease (i.e., spontaneous abortions, deaths). The two cases we describe were self-limiting; however, deaths from this illness have been reported in nonepidemic settings in Central African Republic (11). Our data emphasize that healthcare providers should systematically consider Rift Valley fever as a diagnosis for febrile syndromes in persons returning from Africa, even in nonepidemic settings (12).

### Jean Paul Durand,\* Michèle Bouloy,† Laurent Richecoeur,‡ Christophe Nicolas Peyrefitte,\* and Hugues Tolou\*

\*Tropical Medicine Institute of the French Army Medical Corps (IMTSSA), Marseille, France; †Institut Pasteur, Paris, France; and ‡3ème Régiment d'Infanterie de Marine (RIMa), Vannes Cedex, France

#### References

- Daubney R, Hudson JR, Graham PC. Enzootic hepatitis of Rift Valley fever, an undescribed virus disease of sheep, cattle and man from East Africa. Journal of Pathology and Bacteriology 1931; 34: 545–79.
- Maurice Y. Premières constatations sérologiques sur l'incidence de la maladie de Wesselsbron et de la Fièvre de la Vallée du Rift chez les ovins et les ruminants sauvages du Tchad et du Cameroun. Rev Elev Méd Vét Pays Trop Revue d'Elevage et de Médecine Vétérinaire des Pays Tropicaux 1967;20:395–405.
- Meegan JM, Hoogstraal H, Moussa MI. An epizootic of Rift Valley fever in Egypt in 1977. Vet Rec 1979;105:124–5.
- Jouan A, Le Guenno B, Digoutte JP, Philippe B, Riou O, Adam F. An RVF epidemic in southern Mauritania. Ann Inst Pasteur Virol 1988;139:307–8.
- Nasher AAW, Shiban AK, Eriyani MA, Aly Bourgy A, Al Kohlani AH, Benbrake M, et al. Outbreak of Rift Valley fever, Yemen,

August–October 2000. Wkly Epidemiol Rec 2000;75:392–5.

- Arishi H, Ageel A, Abdu Rahman M, Al Hazmi A, Arishi AR, Ayoola B, et al. Outbreak of Rift Valley fever, Saudi Arabia, August–November 2000. MMWR Morb Mortal Wkly Rep 2000;49:982–5.
- Sall AA, de Zanotto PM, Sene OK, Zeller HG, Digoutte JP, Thiongane Y, et al. Genetic reassortment of Rift Valley fever virus in nature. J Virol 1999;73:8196–200.
- Sall AA, de Zanotto PM, Zeller HG, Digoutte JP, Thiongane Y, Bouloy M. Variability of the NSs protein among Rift Valley fever virus isolates. J Gen Virol 1997;78:2853–8.
- Miller BR, Godsey MS, Crabtree MM, Savage HM, Al-Mazrao Y, Al-Jeffri M, et al. Isolation and genetic characterization of Rift Valley fever virus from Aedes vexans arabiensis, Kindom of Saudi Arabia. Emerg Infect Dis 2002;8:1492–4.
- Shoemaker T, Boulianne C, Vincent MJ, Pezzanile L, Al-Qahtani MM, Al-Mazrou Y, et al. Genetic analysis of viruses associated with emergence of Rift Valley fever in Saudi Arabia and Yemen, 2000–01. Emerg Infect Dis 2002;8:1415–20.
- Meunier DMY, Madelon MC, Lesbordes JL, Georges AJ. La fièvre de la Vallée du Rift et les phléboviroses en République Centrafricaine. Bull Soc Pathol Exot Filiales 1988;81:49–57.
- 12. Durand JP, Richecoeur L, Peyrefitte C, Boutin JP, Davoust B, Zeller H, et al. La Fièvre de la Vallée du Rift: infections sporadiques de militaires français hors des zones d'épidémies actuellement connues. Med Trop (Mars) 2002;62:291–4.

Address for correspondence: Jean Paul Durand, Laboratoire Associé au Centre National de Référence des Arbovirus, Unité de Virologie, IMTSSA, BP 46, 13998 Marseille Armées, France; fax: 01 40 61 31 51; email: imtssa.vro@ wanadoo.fr

## Corynebacterium ulcerans Diphtheria in Japan

**To the Editor**: *Corynebacterium ulcerans* causes a zoonotic infection similar to diphtheria, which is caused by *C. diphtheriae*. Studies indicate that signs and symptoms of a diphtheria-like illness caused by *C. ulcerans* 

are milder than those caused by *C*. *diphtheriae*. However, some strains of *C*. *ulcerans* produce potent diphtheria toxin and may cause severe symptoms similar to those caused by *C*. *diphtheriae* (1). We report a case of a diphtheria-like illness caused by *C*. *ulcerans* infection.

A previously healthy 52-year-old woman first noticed hoarseness approximately 3 days before admission to the hospital. On February 16, 2001, severe dyspnea and fever developed, and the patient was referred to the emergency room of the Asahi General Hospital by her private practitioner. Physical examination indicated a large stridor, which could be heard without using a stethoscope. Cyanosis was not observed. The endoscopic examination showed a thick white coat covering the nasopharynx and laryngeal vestibulum, and subglottic constriction was also observed. A chest x-ray showed diffuse infiltrates in both lungs. Pertinent laboratory findings on admission included leukocyte count of 16.8 x 10<sup>3</sup>/µL and C-reactive protein of 20.0 mg/dL. The serum level of liver transaminase was normal, and both Wassermann reaction and anti-HIV antibody tests were negative. Pharyngolaryngitis and pneumonia was diagnosed in the patient. Because of severe dyspnea, intubation was performed, which caused sudden and unexpected exacerbation of the condition. Severe cyanosis subsequently developed. Extubation was immediately performed, and a thick white material was found to be filling the lumen of the endotracheal tube. Reintubation was performed, and dyspnea subsided. The patient was hospitalized in the intensive-care unit. Sulbactam sodium/ampicillin sodium (6 g per day) was intravenously administered for 4 days; however, the symptoms were not much improved. The symptoms were most consistent with those of diphtheria. Therefore, the patient was subsequently placed