
Highly Pathogenic Avian Influenza Virus (H5N1) Infection in Red Foxes Fed Infected Bird Carcasses

Leslie A. Reperant, Geert van Amerongen, Marco W.G. van de Bildt, Guus F. Rimmelzwaan, Andrew P. Dobson, Albert D.M.E. Osterhaus, and Thijs Kuiken

Eating infected wild birds may put wild carnivores at high risk for infection with highly pathogenic avian influenza (HPAI) virus (H5N1). To determine whether red foxes (*Vulpes vulpes*) are susceptible to infection with HPAI virus (H5N1), we infected 3 foxes intratracheally. They excreted virus pharyngeally for 3–7 days at peak titers of $10^{3.5}$ – $10^{5.2}$ median tissue culture infective dose (TCID₅₀) per mL and had severe pneumonia, myocarditis, and encephalitis. To determine whether foxes can become infected by the presumed natural route, we fed infected bird carcasses to 3 other red foxes. These foxes excreted virus pharyngeally for 3–5 days at peak titers of $10^{4.2}$ – $10^{4.5}$ TCID₅₀/mL, but only mild or no pneumonia developed. This study demonstrates that red foxes fed bird carcasses infected with HPAI virus (H5N1) can excrete virus while remaining free of severe disease, thereby potentially playing a role in virus dispersal.

Influenza A viruses rarely infect species of the order Carnivora. However, since 2003, highly pathogenic avian influenza (HPAI) viruses of subtype H5N1 have infected a wide range of carnivore species. Within the past 30 years, and before the emergence of HPAI viruses (H5N1), 5 documented outbreaks of influenza virus infections occurred in 2 carnivore species—the harbor seal (*Phoca vitulina*) (1–4), and the American mink (*Mustela vison*) (5). In both species, the infection resulted in respiratory disease. In addition, influenza virus infection has been detected by virus culture or serologic examination in other carnivores, namely, domestic dogs (*Canis lupus familiaris*) (6,7), domestic cats (*Felis catus*) (8,9), and bears kept in captivity (species

not stated) (9); however, these animals did not show clinical signs of disease. Also, recently, outbreaks of equine influenza virus (H3N8) infections resulted in respiratory disease in domestic dogs (10,11). In contrast, within the past 5 years, HPAI viruses (H5N1) have infected and killed carnivores belonging to 7 species: captive tigers (*Panthera tigris*) and leopards (*P. pardus*) (12,13); domestic cats (14–17); captive Owston's palm civets (*Chrotogale owstoni*) (18); a domestic dog (19); a free-living stone marten (*Martes foina*) (20); and a free-living American mink (21). In these species, the infection resulted in both respiratory and extrarespiratory lesions, demonstrating systemic infection beyond the respiratory system. The most frequently reported clinical signs for all species were respiratory distress, neurologic signs, or both.

The sources of most HPAI virus (H5N1) infections in carnivores were traced to infected birds eaten by the animals (12–15,19). Until 2005, carnivores infected with HPAI virus (H5N1) were either wild carnivores kept in captivity or domestic carnivores that ate infected domestic or peridomestic birds (12–14,19). Since 2005, and after the spread of HPAI virus (H5N1) of the Qinghai sublineage (clade 2.2) outside Southeast Asia in poultry and wild bird populations, carnivores infected with HPAI virus (H5N1) included for the first time free-living wild carnivores, which presumably ate infected wild birds (20,21).

The occurrence of HPAI viruses (H5N1) in wild bird populations is likely to result in the exposure and infection of free-living wild carnivore species. In particular, abundant and widespread species of wild carnivores that have opportunistic feeding habits and that feed on wild birds may be at high risk for exposure. The red fox (*Vulpes vulpes*) is one of the most abundant and widespread species of wild carnivores in Eurasia. Partly because of rabies eradication (22,23), fox populations in western Europe have increased

Author affiliations: Princeton University, Princeton, New Jersey, USA (L.A. Reperant, A.P. Dobson); and Erasmus Medical Centre, Rotterdam, the Netherlands (G. van Amerongen, M.W.G. van de Bildt, G.F. Rimmelzwaan, A.D.M.E. Osterhaus, T. Kuiken)

DOI: 10.3201/eid1412.080470

drastically since the mid-1980s (e.g., >140% in Germany; 24). The red fox is also an opportunistic carnivore species and has a diverse diet, which includes small mammals and birds (24,25). Therefore, it may likely hunt or scavenge wild birds infected with HPAI viruses (H5N1). However, the susceptibility of this species to infection with influenza viruses is unknown.

In this study, we asked 2 questions: 1) Are red foxes susceptible to infection with a wild bird isolate of HPAI virus (H5N1) from clade 2.2? and 2) Can red foxes become infected by the presumed natural route of infection, i.e., after feeding on infected bird carcasses? To answer these questions, we experimentally assessed the excretion pattern (based on route, duration, and concentration of virus excretion) and pathogenicity (based on clinical signs, death rates, and distribution of lesions and virus) of a wild bird isolate of clade 2.2 HPAI virus (H5N1) in red foxes infected intratracheally and in red foxes fed infected bird carcasses.

Materials and Methods

Virus Preparation

A virus stock was prepared of influenza virus A/whooper swan/Germany/R65-1/2006 (H5N1), which was isolated from a wild whooper swan (*Cygnus cygnus*) found dead on Rügen Island, Germany, in February 2006. (The isolate was kindly provided by Dr Martin Beer, Friedrich-Loeffler-Institute, Greifswald-Insel Riems, Germany.) It was propagated twice in MDCK cells and titrated according to standard methods (26). The stock reached an infectious virus titer of $10^{6.9}$ median tissue culture infectious dose (TCID₅₀) per mL. It was then diluted in phosphate-buffered saline (PBS) to obtain a concentration of 10^4 TCID₅₀/mL.

Experimental Design

Eight juvenile (6–10 months of age) red foxes were obtained from a control program involving the fox population in the Netherlands. All were negative for antibodies against influenza viruses according to a commercially available nucleoprotein-based ELISA test (European Veterinary Laboratory, Woerden, the Netherlands) and for antibodies against canine distemper virus according to a virus neutralization assay. The foxes had been treated against helminthic infections with 50 mg of fenbendazole when they were 2.5 months old and with 22.7 mg of praziquantel, 22.7 mg of pyrantel base as pyrantel pamoate, and 113.4 mg of febantel 2 months later. One month before the start of the experiment, transponders (Star-Oddi, Reykjavik, Iceland) that record body temperature every 15 minutes were placed in the peritoneal cavity of each fox, after the animal had been anesthetized with intramuscular injections of ketamine (5 mg/kg) and medetomidine (0.05 mg/kg). During the experiment, 6 foxes (nos. 1–3 and 5–7) were singly housed

in negatively pressurized isolation units. Two negative-control foxes (nos. 4 and 8) were housed separately in an indoor enclosure.

To determine susceptibility to infection, we infected 3 foxes (nos. 1–3) intratracheally with a clade 2.2 HPAI virus (H5N1). Each anesthetized fox received 2.5×10^4 TCID₅₀ of virus in a volume of 2.5 mL through a catheter. One anesthetized fox (no. 4) was sham-infected intratracheally with 2.5 mL of PBS and served as a negative control. To determine whether red foxes can become infected by the presumed natural route of infection, we fed infected birds to 3 foxes (nos. 5–7). The infected birds were 1-week-old chicks that had been infected intratracheally with 2.5×10^4 TCID₅₀ of the HPAI virus (H5N1) in a volume of 0.5 mL. At 24 hours postinoculation, the chicks were euthanized by cervical dislocation and fed to foxes nos. 5–7 (2 whole chicks/fox). Homogenates of liver, lung, kidney, and brain from infected chicks contained $10^{6.3}$ to $>10^{9.3}$ TCID₅₀/g tissue; pharyngeal and cloacal swabs reached titers of $10^{4.5}$ to $10^{7.2}$ TCID₅₀/mL. On the basis of the relative weight of the lungs, liver, kidneys, and brain of 1-week-old chicks weighing 50 to 55 g (27,28), foxes fed 2 chick carcasses received a minimal titer of 10^{10} TCID₅₀. Virus titers in internal organs of dead wild or domestic birds naturally infected with HPAI virus (H5N1) have been reported sparingly; however, an article from Japan reported high virus titers, e.g., as high as $10^{7.5}$ TCID₅₀/mL, in the lung of a naturally infected large-billed crow (*Corvus macrorhynchos*) (29). High titers were also detected in internal organs of 10-week-old chickens and in highly susceptible species of wild swans, geese, and ducks that were experimentally infected with a clade 2.2 HPAI virus (H5N1), e.g., whooper swans, mute swans (*Cygnus olor*), bar-headed geese (*Anser indicus*), common pochards (*Aythya ferina*), and tufted ducks (*Aythya fuligula*) (30–32). For example, virus titers in internal organs of common pochards and tufted ducks infected with a low dose of clade 2.2 HPAI virus (H5N1) reached $>10^6$ TCID₅₀/mL (32). Our experimental design thus likely reproduces natural exposure after ingestion of dead or moribund birds infected with the virus. Our negative control was 1 fox (no. 8) that was fed 2 whole chicks that had been sham infected with PBS.

Before inoculation and at 1, 2, 3, 5, and 7 days postinoculation (dpi), all foxes were anesthetized with ketamine-medetomidine, after which they were weighed, and nasal, pharyngeal, and rectal swabs were collected and placed in 3 mL of virus transport medium (Hank's balanced salt solution containing 10% glycerol, 200 U/mL penicillin, 200 µg/mL streptomycin, 100 U/mL polymyxin B sulfate, and 250 µg/mL gentamicin). Each day, foxes were observed for clinical signs; observers were ≈ 2 m from the isolation units. At 7 dpi, all foxes were anesthetized with ketamine-medetomidine and euthanized by exsanguination. Experi-

mental procedures were approved by an independent animal care and use committee.

Postmortem and Immunohistochemical Examinations

Necropsy examinations and tissue sample collection were performed according to a standard protocol. After fixation in 10% neutral-buffered formalin and embedding in paraffin, tissue sections were stained with hematoxylin and eosin for histologic evaluation, or they were processed according to an immunohistologic method that used a monoclonal antibody against the nucleoprotein of influenza A virus as a primary antibody for detection of influenza viral antigen (33). Lung tissue of an experimentally infected cynomolgus macaque (*Macaca fascicularis*) experimentally infected with influenza virus A/Hong Kong/156/97 (H5N1) served as a positive control. Negative controls were created by omitting the primary antibody or replacing the primary antibody with an irrelevant antibody, immunoglobulin G2 (clone 20102; R&D, Abingdon, UK). The following tissues were examined by these 2 methods: conjunctiva, nasal concha, nasal septum, trachea, lung (6 specimens/fox), tongue, esophagus, stomach, duodenum, jejunum, ileum, cecum, colon, tonsil, tracheobronchial lymph node, mesenteric lymph node, spleen, thymus, heart, liver, pancreas, kidney, adrenal gland, urinary bladder, olfactory bulb, cerebrum (at level of hippocampus), cerebellum, and brain stem.

Virus Titrations

The same tissues examined for histopathologic changes were also sampled for viral titration. Tissue samples were weighed and homogenized in 3 mL of transport medium with a homogenizer (Kinematica Polytron, Lucerne, Switzerland). Serial dilutions (10-fold) of the tissue homogenates and swabs were inoculated into MDCK cells in triplicate as described previously (26). The minimal detectable titer was $10^{0.8}$ TCID₅₀/mL. All experiments were performed under BioSafety Level 3 conditions.

Results

Clinical Signs

Clinical signs were not observed in foxes infected intratracheally or in foxes fed infected bird carcasses. However, body temperature of 2 of the 3 foxes infected intratracheally (nos. 1 and 2) and of 1 of the 3 foxes fed infected bird carcasses (no. 5) rose from 38.5°C–39°C (reference range) to 40°C–40.5°C at 2 to 4 dpi. No clinical signs and no rise in body temperature were observed for the negative-control foxes (nos. 4 and 8).

Virology

The virus was isolated from pharyngeal swabs from all infected foxes and from nasal and rectal swabs from 1 fox

and rectal swabs from another (Figure 1). Foxes infected intratracheally excreted the virus through the pharynx from 1 dpi on, up to 3–7 dpi; peak titers of pharyngeal excretion were $10^{3.5}$ – $10^{5.2}$ TCID₅₀/mL at 1–3 dpi. Foxes that had been fed infected bird carcasses excreted the virus through the pharynx from 1 dpi on, up to 3–5 dpi; peak titers of pharyngeal excretion were $10^{4.2}$ – $10^{4.5}$ TCID₅₀/mL at 1 dpi. Student *t* test showed no significant difference in the patterns of pharyngeal excretion between the 2 groups of foxes according to areas under the curve ($t = -0.667$, $df = 4$, $p = 0.54$). No virus was isolated from any swabs from any negative-control foxes.

The virus was isolated from the trachea ($10^{2.6}$ TCID₅₀/g tissue) and lung ($10^{3.3}$ TCID₅₀/g) of 1 of 3 foxes infected intratracheally (no. 2), and from the tonsil (10^2 TCID₅₀/g) of another fox infected intratracheally (no. 3). No virus was isolated from any of the organs of the foxes fed infected bird carcasses or of the negative-control foxes.

Gross Examination

Of the 3 foxes infected intratracheally, 2 (nos. 1 and 2) had extensive multifocal or coalescing pulmonary lesions, which were dark purple and slightly firm (Figure 2). The

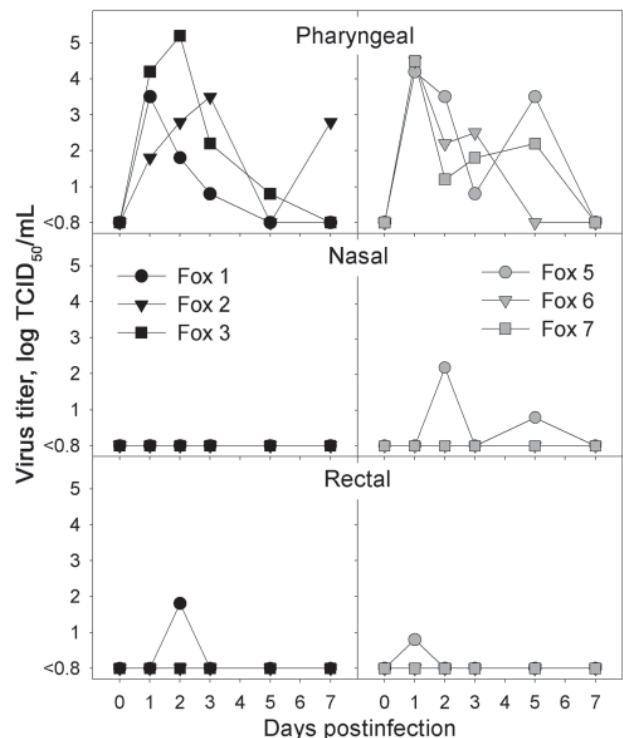

Figure 1. Infectious virus titers obtained from pharyngeal, nasal, and rectal swabs of foxes infected intratracheally with highly pathogenic avian influenza (HPAI) virus (H5N1) (left, black symbols) or fed chicks infected with HPAI virus (H5N1) (right, gray symbols) at various time points after infection. No virus was isolated from any swabs of the negative-control foxes. TCID₅₀, median tissue culture infectious dose.

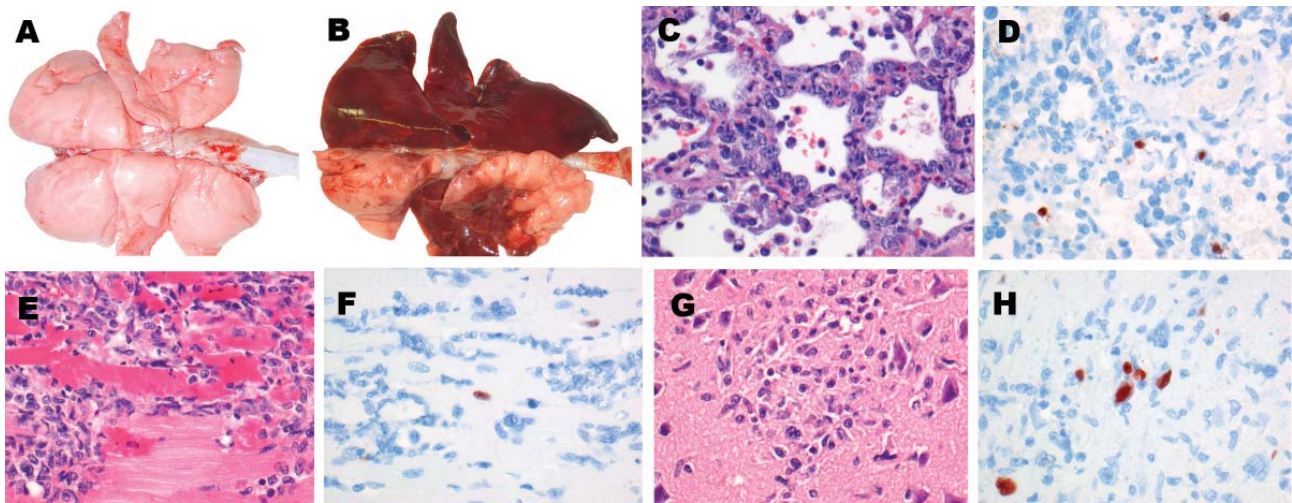

Figure 2. Lesions and associated expression of influenza virus antigen in respiratory and extrapulmonary organs of foxes infected intratracheally with HPAI virus (H5N1), at 7 days postinoculation. A) Lungs of control fox sham-inoculated with phosphate-buffered saline. B) Lungs of intratracheally inoculated fox presenting extensive consolidated lesions (darkened areas), characterized by C) diffuse alveolar damage and regeneration (type II pneumocyte hyperplasia) and D) expression of influenza virus antigen in the nucleus and, to a lesser extent, cytoplasm of mononuclear and epithelial cells. E) Focus of inflammation and cardiomyocytic necrosis in the heart, associated with F) expression of influenza virus antigen in the nucleus of cardiomyocytes. G) Focus of gliosis and neuronal necrosis in the cerebrum, associated with H) expression of influenza virus antigen in the nucleus and, to a lesser extent, cytoplasm of glial cells and neurons. Panels C–H, original magnification $\times 40$.

estimated percentage of affected lung tissue was 20% (no. 1) and 80% (no. 2). In contrast, 1 of the 3 foxes infected intratracheally (no. 3) and all foxes fed infected bird carcasses had ≥ 2 small multifocal lesions (1–5 mm), which affected $< 5\%$ of the lungs. In addition, 2 of the 3 foxes fed infected bird carcasses (nos. 5 and 6) had randomly distributed petechial hemorrhages throughout the lungs. Moderate enlargement of the spleen, tonsils, and/or tracheobronchial lymph nodes was observed in all foxes, whether infected intratracheally or fed infected bird carcasses. Negative-control foxes had no respiratory or extrapulmonary lesions.

Histopathologic Findings

Histologic lesions were found in foxes infected intratracheally and in foxes fed infected bird carcasses. However, the lesions were more severe in foxes infected intratracheally (Table). The 2 most severely affected foxes (nos. 1 and 2, infected intratracheally) had severe hemorrhagic bronchointerstitial pneumonia with extensive coalescing lesions of inflammation and necrosis, characterized by macrophage and neutrophil infiltration of the alveolar walls and loss of histologic architecture. The alveolar and bronchiolar lumina were filled with alveolar macrophages, neutrophils, and erythrocytes, mixed with fibrin and cellular debris. In both foxes, sloughing of the alveolar and bronchiolar epithelia indicated necrosis, and type II pneumocyte and bronchiolar epithelial hyperplasia indicated regeneration (Figure 2). The other foxes (no. 3, infected intratracheally, and all foxes fed infected bird carcasses) had minimal to mild bronchointer-

stitial or interstitial pneumonia. They had small- to medium-sized foci of inflammation in the lungs, located mostly around the bronchioles and characterized by thickened alveolar walls that were infiltrated with macrophages and neutrophils. Type II pneumocyte and bronchiolar epithelial hyperplasia was observed in the lungs of fox no. 7. Respiratory organs of negative-control foxes had no lesions.

Extrapulmonary histologic lesions were seen only in foxes infected intratracheally, namely, in the heart of fox no. 2 and in the cerebrum of foxes nos. 1 and 2. Fox no. 2 had multiple inflammatory and necrotic lesions in the myocardium, characterized by infiltration of macrophages and neutrophils and necrotic cardiomyocytes (Figure 2). The cerebrum of foxes nos. 1 and 2, infected intratracheally, had multiple lesions of acute to subacute encephalitis, from mild to severe, characterized by perivascular cuffing, foci of gliosis or neuronal necrosis, or a combination of these lesions; their cerebellum and brain stem did not show any lesions (Figure 2). No relevant lesions were seen in other organs, including organs of the digestive tract, of any other foxes.

Immunohistochemical Findings

Cells expressing the influenza virus antigen were present in the lungs, heart, and brain of 1 of 3 foxes infected intratracheally (no. 2) but in none of the foxes fed infected bird carcasses (Table). Mononuclear cells and alveolar epithelial cells in damaged parts of the lungs expressed the influenza virus antigen as diffuse red staining in their nucleus and, to a lesser extent, in their cytoplasm. Occa-

Table. Distribution of lesions and influenza virus antigen expression in experimentally infected red foxes*

Route of inoculation, fox no.	Lesions			Influenza virus antigen		
	Lungs	Heart	Brain	Lungs	Heart	Brain
Intratracheal inoculation						
1	+++	–	+	–	–	–
2	+++	+	++	++	+	+++
3	++	–	–	–	–	–
Fed infected bird carcasses						
5	+	–	–	–	–	–
6	–	–	–	–	–	–
7	+	–	–	–	–	–

*Foxes were infected either intratracheally with highly pathogenic avian influenza (HPAI) virus (H5N1) or by being fed chicks infected with HPAI virus (H5N1); they were examined at 7 days postinoculation. Respiratory lesions, extrarrespiratory lesions, or influenza virus antigen expression were not observed in negative-control foxes. –, absence of lesions (no cells expressing the influenza virus antigen); +, mild and focal or multifocal lesions (few cells expressing the influenza virus antigen); ++, moderate and multifocal lesions (moderate number of cells expressing the influenza virus antigen); +++, severe and extensive lesions (numerous cells expressing the influenza virus antigen).

sional cardiomyocytes in the periphery of a lesion in the heart expressed the influenza virus antigen as granular red staining in their nucleus. Lastly, neuronal and glial cells in the periphery of lesions in the cerebrum expressed the influenza virus antigen as granular to diffuse red staining in their nucleus and, to a lesser extent, their cytoplasm (Figure 2). No influenza virus antigen was detected in any cells of other organs, including the intestinal tract, of any other foxes.

Discussion

This study demonstrates that red foxes are susceptible to infection with a wild bird isolate of HPAI virus (H5N1) from clade 2.2. Red foxes can become infected after eating infected bird carcasses, and they can excrete the virus for as many as 5 days in the absence of severe disease. Therefore, naturally infected red foxes may potentially survive infection in the wild and excrete and disperse HPAI viruses (H5N1) within their home ranges. The size of foxes' home ranges depends on the environmental conditions and availability of food resources, but typically it varies between 1 km² and 10 km² (34). Red foxes are highly mobile and may travel 5–20 km within their home range during a night (35). A juvenile fox traveled 90 km in 1 direction within 5 days during fall dispersal from its place of birth (35). Furthermore, red foxes have colonized most urbanized areas in Europe, resulting in increased contact with domestic and peridomestic animals (23). They may transmit the virus to domestic species, such as poultry. Therefore, we propose that this abundant and widespread carnivorous species be surveyed for exposure to or infection with HPAI viruses (H5N1) in influenza-endemic areas or in areas experiencing outbreaks of HPAI virus (H5N1) infections in wild bird populations. Where foxes are hunted, carcasses may be routinely sampled and tested. Where foxes are protected or not hunted, live trapping, bleeding, and pharyngeal swabbing of anesthetized foxes may be implemented.

Although red foxes fed infected bird carcasses may survive infection, severe pneumonia, myocarditis, and en-

cephalitis may develop in those inoculated intratracheally. Frequent findings of HPAI virus (H5N1) infections in naturally infected carnivores were pneumonia associated with respiratory distress and encephalitis (in some cases associated with neurologic signs) (12–14,16,18–21). In most instances, the animals were either euthanized because of the severity of the disease or were found dead. Surprisingly, foxes with severe respiratory and cerebral lesions did not show any visible clinical signs. Foxes, being wild animals, were wary in the presence of humans and changed their behavior even when observed from a distance. This behavior may have prevented us from observing subtle clinical signs, notably abnormal breathing. A cat that died of HPAI virus (H5N1) infection in Germany did not show visible clinical signs 24 hours before death, despite marked respiratory lesions (16), which suggests that even severe respiratory lesions may not be noticed clinically. Clinical manifestations of neurologic lesions in infected foxes may have gone unnoticed because the lesions were in the cerebrum rather than in the cerebellum. Although cerebellar lesions may cause conspicuous neurologic signs, e.g., ataxia and loss of balance, cerebral lesions may cause more subtle clinical signs, e.g., altered mental attitude, which were not noticed under these experimental conditions (36).

Foxes may exhibit more severe disease after eating infected birds under natural conditions than under the controlled conditions of our feeding experiments, because of poorer health, possible co-infections, and poorer nutritional status of wild animals. For instance, the cats that died of HPAI virus (H5N1) infection in Germany were all infected with *Aelurostrongylus* spp., and pulmonary aelurostrongylosis was considered to have contributed to the severity of the disease in these animals (16). Fatal cases of HPAI virus (H5N1) infection in red foxes may have been missed after the spread of HPAI viruses (H5N1) in poultry and wild bird populations outside Asia because fox carcasses are difficult to locate and because those found may likely be routinely tested for rabies and canine distemper rather than for influenza virus infection. Therefore, we suggest that red foxes

with neurologic signs or red foxes found moribund or dead in disease-endemic areas or in areas experiencing outbreaks of HPAI virus (H5N1) infections in wild bird populations be tested for HPAI virus (H5N1) infection.

Foxes infected intratracheally and those fed infected bird carcasses exhibited similar virus-shedding patterns despite the different routes of exposure and despite marked differences in the severity and extent of associated lesions. Foxes fed infected bird carcasses likely inhaled virus particles during mastication. The differences in the severity and extent of associated lesions may have thus resulted from a difference in the respiratory inoculum received by foxes infected intratracheally and those fed infected carcasses. We did not observe influenza antigen-positive neuronal cells in the submucosal or myenteric plexi of the small intestine of foxes fed infected bird carcasses. This contrasts with findings in cats infected in the same way; in the cats, these cells were positive, which suggests the intestine as a route of virus entry (37). The fact that the viral shedding patterns were similar despite the marked differences in severity and extent of respiratory lesions is surprising and difficult to explain. On the basis of the absence of influenza antigen-positive cells in the respiratory tract, all but 1 fox appeared to have cleared the virus from this site by 7 dpi. Signs of regeneration in bronchiolar and alveolar epithelia were observed both in foxes infected intratracheally and in those fed infected bird carcasses.

In summary, we have shown that red foxes are susceptible to infection with a wild bird isolate of HPAI virus (H5N1) from clade 2.2, can become infected after feeding on infected bird carcasses, and can excrete the virus for as many as 5 days without severe disease developing. Surveillance and monitoring of HPAI virus (H5N1) infections may therefore be beneficially expanded to red foxes, and potentially to other free-living wild carnivores, in influenza-endemic areas and in areas experiencing outbreaks of HPAI virus (H5N1) infections in wild bird populations.

Acknowledgments

We thank T. Bestebroer, R. Dias d'Ullois, and K. Stittelaar for technical assistance.

This study was funded by the Impulse Veterinary Avian Influenza Research in the Netherlands program of the Dutch Ministry of Economic Affairs.

Dr Reperant is a veterinarian and a PhD candidate in the Department of Ecology and Evolutionary Biology at Princeton University, Princeton, New Jersey, USA. She is interested in disease ecology of emerging and zoonotic pathogens and is conducting research on HPAI virus (H5N1) in collaboration with the Department of Virology of the Erasmus Medical Centre in Rotterdam, the Netherlands.

References

- Lang G, Gagnon A, Geraci JR. Isolation of an influenza A virus from seals. *Arch Virol.* 1981;68:189–95. DOI: 10.1007/BF01314571
- Geraci JR, St Aubin DJ, Barker IK, Webster RG, Hinshaw VS, Bean WJ, et al. Mass mortality of harbor seals: pneumonia associated with influenza A virus. *Science.* 1982;215:1129–31. DOI: 10.1126/science.7063847
- Hinshaw VS, Bean WJ, Webster RG, Rehg JE, Fiorelli P, Early G, et al. Are seals frequently infected with avian influenza viruses? *J Virol.* 1984;51:863–5.
- Callan RJ, Early G, Kida H, Hinshaw VS. The appearance of H3 influenza viruses in seals. *J Gen Virol.* 1995;76:199–203. DOI: 10.1099/0022-1317-76-1-199
- Berg M, Englund L, Abusugra IA, Klingeborn B, Linne T. Close relationship between mink influenza (H10N4) and concomitantly circulating avian influenza viruses. *Arch Virol.* 1990;113:61–71. DOI: 10.1007/BF01318353
- Nikitin T, Cohen D, Todd JD, Lief FS. Epidemiological studies of A/Hong Kong/68 virus infection in dogs. *Bull World Health Organ.* 1972;47:471–9.
- Appel MJ. Virus infections of dogs: influenza viruses. In: Appel MJ, editor. *Virus infections of carnivores.* Amsterdam: Elsevier Science Publishers B.V.; 1987. p. 163–4.
- Paniker CKJ, Nair CMG. Infection with A2 Hong Kong influenza virus in domestic cats. *Bull World Health Organ.* 1970;43:859–62.
- Bartz CR, Montali RJ. Virus infections of non-domestic carnivores: influenza virus. In: Appel MJ, editor. *Virus infections of carnivores.* Amsterdam: Elsevier Science Publishers B.V.; 1987. p. 445–8.
- Crawford PC, Dubovi EJ, Castleman WL, Stephenson I, Gibbs EP, Chen L, et al. Transmission of equine influenza virus to dogs. *Science.* 2005;310:482–5. DOI: 10.1126/science.1117950
- Daly JM, Blunden AS, Macrae S, Miller J, Bowman SJ, Kolodziejek J, et al. Transmission of equine influenza virus to English foxhounds. *Emerg Infect Dis.* 2008;14:461–4.
- Keawcharoen J, Oraveerakul K, Kuiken T, Fouchier RA, Amonsin A, Payungporn S, et al. Avian influenza H5N1 in tigers and leopards. *Emerg Infect Dis.* 2004;10:2189–91.
- Thanawongnuwech R, Amonsin A, Tantilertcharoen R, Damrongwatanapokin S, Theamboonlers A, Payungporn S, et al. Probable tiger-to-tiger transmission of avian influenza H5N1. *Emerg Infect Dis.* 2005;11:699–701.
- Songserm T, Amonsin A, Jam-on R, Sae-Heng N, Meemak N, Pariyothorn N, et al. Avian influenza H5N1 in naturally infected domestic cat. *Emerg Infect Dis.* 2006;12:681–3.
- Yingst SL, Saad MD, Felt SA. Qinghai-like H5N1 from domestic cats, northern Iraq. *Emerg Infect Dis.* 2006;12:1295–7.
- Klopfeisch R, Wolf PU, Uhl W, Gerst S, Harder T, Starick E, et al. Distribution of lesions and antigen of highly pathogenic avian influenza virus A/whooper swan/Germany/R65/06 (H5N1) in domestic cats after presumptive infection by wild birds. *Vet Pathol.* 2007;44:261–8. DOI: 10.1354/vp.44-3-261
- Leschnik M, Weikel J, Mostl K, Revilla-Fernandez S, Wodak E, Bago Z, et al. Subclinical infection with avian influenza A (H5N1) virus in cats. *Emerg Infect Dis.* 2007;13:243–7.
- Robertson SI, Bell DJ, Smith GJ, Nicholls JM, Chan KH, Nguyen DT, et al. Avian influenza H5N1 in viverrids: implications for wildlife health and conservation. *Proc Biol Sci.* 2006;273:1729–32.
- Songserm T, Amonsin A, Jam-on R, Sae-Heng N, Pariyothorn N, Payungporn S, et al. Fatal avian influenza A H5N1 in a dog. *Emerg Infect Dis.* 2006;12:1744–7.
- Klopfeisch R, Wolf PU, Wolf C, Harder T, Starick E, Niebuhr M, et al. Encephalitis in a stone marten (*Martes foina*) after natural infection with highly pathogenic avian influenza virus subtype H5N1. *J Comp Pathol.* 2007;137:155–9. DOI: 10.1016/j.jcpa.2007.06.001

21. Mörner T, Agren E, Bernodt K, Brojer C, Jansson DS, Uhlhorn H, et al. Highly pathogenic influenza virus—H5N1 infection in Swedish wildlife: clinical findings and epidemiology. In: Abstracts of the 55th Annual Meeting of the Wildlife Disease Association; 2006 Aug 6–10; Storrs, Connecticut. Lawrence (KS): Wildlife Disease Association; 2006. Abstract 51.
22. Chautan M, Pontier D, Artois M. Role of rabies in recent demographic changes in red fox (*Vulpes vulpes*) populations in Europe. *Mammalia*. 2000;64:391–410.
23. Gloor S, Bontadina F, Hegglin D, Deplazes P, Breitenmoser U. The rise of urban fox population in Switzerland. *Mammalian Biology*. 2001;66:155–64.
24. Macdonald DW, Reynolds JC. Red fox *Vulpes vulpes* Linnaeus, 1758, least concern (2004). In: Sillero-Zubiri C, Hoffmann M, Macdonald DW, editors. *Canids: foxes, wolves, jackals and dogs: status survey and conservation action plan*. Gland (Switzerland): International Union for conservation of Nature Specialist Group; 2004. p. 129–36.
25. Artois M. Red foxes (*Vulpes vulpes* Linnaeus, 1758) Encyclopédie des carnivores de France [in French]. Puceul (France): Société française pour l'étude et la protection des mammifères; 1989. p. 3.
26. Rimmelzwaan GF, Kuiken T, van Amerongen G, Bestebroer TM, Fouchier RA, Osterhaus ADME. Pathogenesis of influenza A (H5N1) virus infection in a primate model. *J Virol*. 2001;75:6687–91. DOI: 10.1128/JVI.75.14.6687-6691.2001
27. Harris ED. Biochemical defect in chick lung resulting from copper deficiency. *J Nutr*. 1986;116:252–8.
28. Latimer HB. The relative postnatal growth of the systems and organs of the chicken. *Anat Rec*. 1925;31:233–53. DOI: 10.1002/ar.1090310305
29. Tanimura N, Tsukamoto K, Okamatsu M, Mase M, Imada T, Nakamura K, et al. Pathology of fatal highly pathogenic H5N1 avian influenza virus infection in large-billed crows (*Corvus macrorhynchos*) during the 2004 outbreak in Japan. *Vet Pathol*. 2006;43:500–9. DOI: 10.1354/vp.43-4-500
30. Zhou JY, Shen HG, Chen HX, Tong GZ, Liao M, Yang HC, et al. Characterization of a highly pathogenic H5N1 influenza virus derived from bar-headed geese in China. *J Gen Virol*. 2006;87:1823–33. DOI: 10.1099/vir.0.81800-0
31. Brown JD, Stallknecht DE, Swayne D. Experimental infection of swans and geese with highly pathogenic avian influenza virus (H5N1) of Asian lineage. *Emerg Infect Dis*. 2008;14:136–42.
32. Keawcharoen J, van Riel D, van Amerongen G, Bestebroer T, Beyer WE, van Lavieren R, et al. Wild ducks as long-distance vectors of highly pathogenic avian influenza virus (H5N1). *Emerg Infect Dis*. 2008;14:600–7.
33. Rimmelzwaan GF, Baars M, Claas EC, Osterhaus ADME. Comparison of RNA hybridization, hemagglutination assay, titration of infectious virus and immunofluorescence as methods for monitoring influenza virus replication in vitro. *J Virol Methods*. 1998;74:57–66. DOI: 10.1016/S0166-0934(98)00071-8
34. Trehwella WJ, Harris S, McAllister FE. Dispersal distance, home-range size and population density in the red fox (*Vulpes vulpes*): a quantitative analysis. *J Appl Ecol*. 1988;25:423–34. DOI: 10.2307/2403834
35. Phillips RL, Andrews RD, Storm GL, Bishop RA. Dispersal and mortality of red foxes. *Journal of Wildlife Management*. 1972;36:237–48. DOI: 10.2307/3799056
36. Bagley RS, Wheeler SJ. Diseases of the nervous system. In: J. Dunn, editor. *Textbook of small animal medicine*. Edinburgh: Harcourt Publishers Limited; 2000. p. 662–94.
37. Rimmelzwaan GF, van Riel D, Baars M, Bestebroer TM, van Amerongen G, Fouchier RAM, et al. Influenza A virus (H5N1) infection in cats causes systemic disease with potential novel routes of virus spread within and between hosts. *Am J Pathol*. 2006;168:176–83. DOI: 10.2353/ajpath.2006.050466

Address for correspondence: Thijs Kuiken, Department of Virology, Erasmus Medical Centre, PO Box 2040, 3000 CA Rotterdam, the Netherlands; email: t.kuiken@erasmusmc.nl

EMERGING INFECTIOUS DISEASES

Full text free online at
www.cdc.gov/eid

The print journal is available at no charge to public health professionals

YES, I would like to receive Emerging Infectious Diseases.

Please print your name and business address in the box and return by fax to 404-639-1954 or mail to

EID Editor
CDC/NCID/MS D61
1600 Clifton Road, NE
Atlanta, GA 30333

Moving? Please give us your new address (in the box) and print the number of your old mailing label here _____

EID
Online
www.cdc.gov/eid