Appendix Table 2. Expression of antigen in organs of wild ducks at 4 days postinoculation with highly pathogenic avian influenza virus (H5N1)

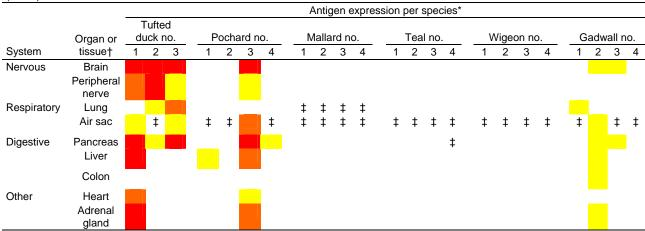

^{*}White, no cells positive; yellow, rare cells positive; orange, moderate number of cells positive; red, many cells positive.

The virus antigen expression was observed in other organs or tissues. ‡Presence of histologic lesions consistent with infection but no viral antigen expression.