

Atypical Erythema Migrans in Patients with PCR-Positive Lyme Disease

Technical Appendix



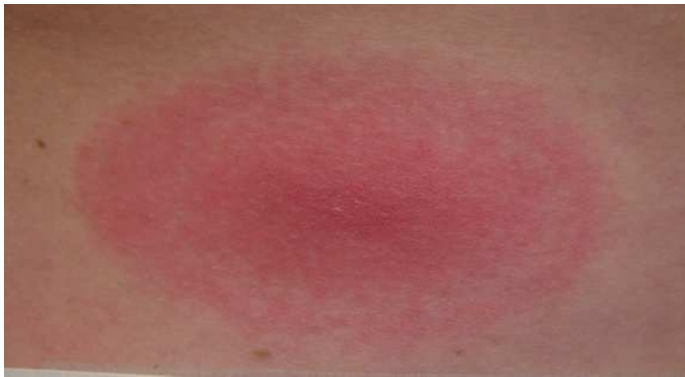

Figure. Classic bull's-eye (ring-within-a-ring) erythema migrans lesion (5 cm). Whole blood PCRs of samples obtained at the patient's initial medical visit were positive for *Borrelia burgdorferi*, and results of 2-tiered serologic testing were negative. The patient seroconverted after a 3-week course of antimicrobial drug treatment.