

Autochthonous Chikungunya Fever in Traveler from Japan to Cuba

Technical Appendix



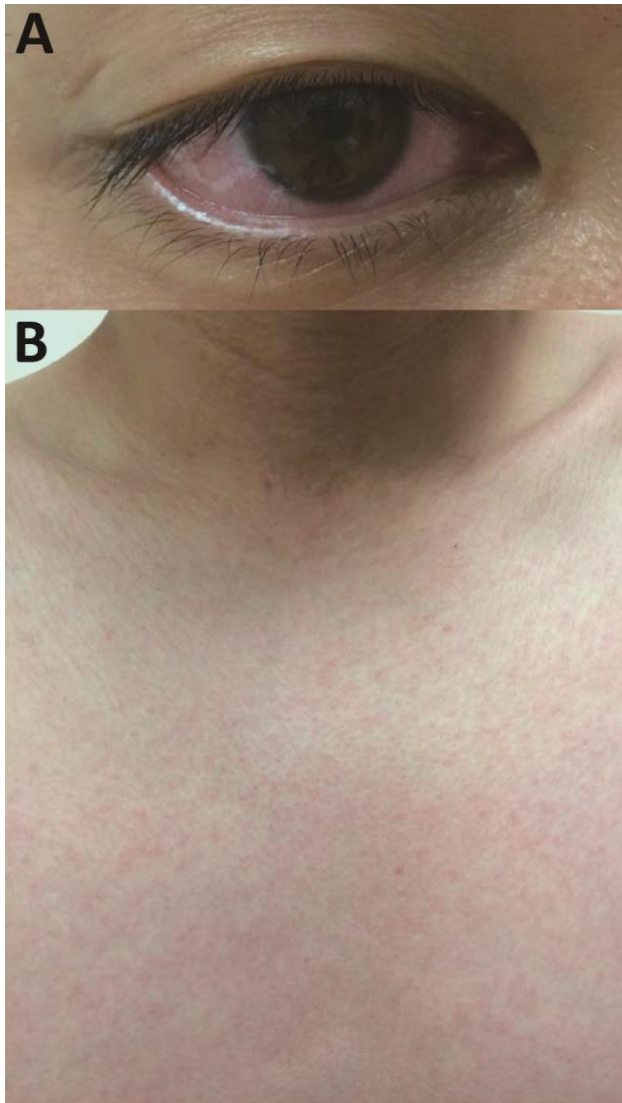

Technical Appendix Figure. Congested bulbar conjunctivas and maculopapular rash on patient's trunk. A) Congestion of bulbar conjunctivas resolved after a few days. B) Maculopapular rash with pruritus spread from the trunk to the extremities.

Technical Appendix Table. Chikungunya viral strains used for phylogenetic analysis*

Lineage	Accession no.	Strain name	Country	Date	
Asian	KR559470	WHCHK1	Puerto Rico	Nov 2014	
	KR559473	WHCHK4	French Polynesia	Feb 2015	
	KR559483	WHCHK14	Puerto Rico	Oct 2014	
	KR559488	WHCHK19	Honduras	Sep 2014	
	KR559491	WHCHK22	Colombia	Aug-2014	
	KR559498	WHCHK29	Dominican Republic	Mar 2014	
	HE806461	NC/2011-568	New Caledonia	Feb 2011	
	KM673291	DH130003	Indonesia: Bali	Jan 2013	
	FN295483	MY/06/37348	Malaysia: Perak	Mar 2006	
	KC488650	CHIKV-JC2012	China	2012	
	KJ689453	Yap 13-2148	Micronesia: Yap State	Nov 2013	
	AB860301	CHIKV-13-112A	Philippines	2013	
	HM045790	PhH15483	Philippines	Jul 1985	
	HM045791	JKT23574	Indonesia	1983	
	HM045810	TH35	Thailand	1958	
	HM045808	3412-78	Thailand	1978	
	ECSA	AB455494	SL10571	Sri Lanka	Dec 2006
	West African	HM045786	IbH35	Nigeria	Jul 1964

*ECSA, East/Central/South African.