Characterization of Clinical Isolates of *Bartonella henselae* Strains, South Korea

Technical Appendix



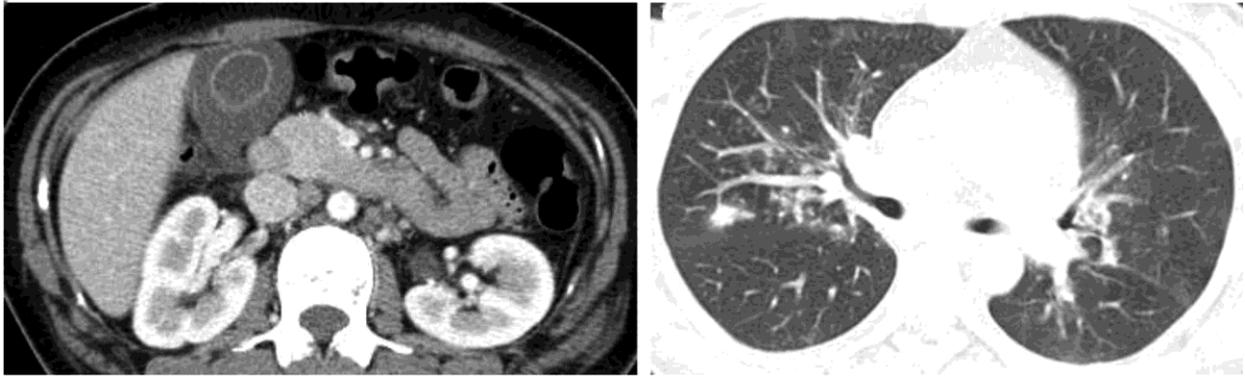

Technical Appendix Figure. Clinical imaging of case-patient 2, a 40-year-old woman whose serum sample cultures revealed the presence of *Bartonella henselae*, South Korea. A) Abdomen–pelvis computed tomography image showing wall thickening of the gallbladder. B) Chest computed tomography image showing centrilobular ground-glass opacity and pneumonia in both lung fields, a finding consistent with pulmonary *Mycobacterium tuberculosis*.