

Emergence of Toscana Virus, Romania, 2017–2018

Corneliu P. Popescu,¹ Ani I. Cotar,¹ Sorin Dinu, Mihaela Zaharia, Gratiela Tardei, Emanoil Ceausu, Daniela Badescu, Simona Ruta, Cornelia S. Ceianu, Simin A. Florescu

We describe a series of severe neuroinvasive infections caused by Toscana virus, identified by real-time reverse transcription PCR testing, in 8 hospitalized patients in Bucharest, Romania, during the summer seasons of 2017 and 2018. Of 8 patients, 5 died. Sequencing showed that the circulating virus belonged to lineage A.

Toscana phlebovirus (TOSV; genus *Phlebovirus*, family *Phenuiviridae*) is transmitted by sand flies. Three genetic lineages (A, B, and C) with different geographic distribution have been described to date. TOSV is the only sand fly-transmitted virus causing neuroinvasive disease in humans and the most prevalent arthropodborne virus in the Mediterranean area; however, it remains a neglected pathogen and is seldom included in the diagnostic algorithm for central nervous system (CNS) infections (1–4).

An increased number of acute viral CNS infections were reported during the summer and fall seasons during 2016–2018 in Romania. Many of them, including severe cases, were confirmed as West Nile virus (WNV) infections; additional cases were caused by herpes and enteroviruses infections (5). Nevertheless, several severe cases, diagnosed mainly in elderly patients, remained without a known etiology. We describe the evidence of TOSV involvement in these neuroinvasive infections in patients admitted to a

tertiary-care facility (Dr. Victor Babes Clinical Hospital of Infectious Diseases, Bucharest, Romania).

The Study

We tested 31 adult patients (18 in 2017 and 13 in 2018) with neurologic manifestations; all tested negative by cerebrospinal fluid nucleic acid testing for WNV, herpesviruses, and enteroviruses. Seven confirmed cases and 1 probable case of TOSV neuroinvasive disease were identified by real-time reverse transcription PCR (rRT-PCR); cycle threshold values ranged from 34.61 to 41.18.

All cases were characterized by progression to severe illness (encephalitis in 7 cases and meningoencephalitis in 1 case). Cerebrospinal fluid (CSF) was analyzed after lumbar puncture in all patients. Computed tomography of the brain was performed in 7 cases, and cerebral magnetic resonance imaging was performed in 1 case.

Median age of patients was 77.75 years (range 68–91 years); 5 were men, and 3 were women. Underlying conditions were recorded in all patients, most frequently hypertension (5 cases), diabetes mellitus and ischemic heart disease (3 cases), and stroke sequelae and congestive heart failure (2 cases). Five patients died, 2 recovered with sequelae, and 1 had complete recovery.

Although this is a retrospective study, informed consent was obtained from each patient included in the study as part of the routine hospital activity. Demographic data, clinical features, diagnostics and outcome of patients are summarized in Appendix Table (<https://wwwnc.cdc.gov/EID/article/27/5/20-4598-App1.pdf>).

In all patients TOSV RNA was detected by using a TaqMan assay. Standard nested PCRs for large and medium segments were negative for all tested samples. In the 7 confirmed cases, both CSF and serum samples collected 1–4 days after illness onset were

Author affiliations: Dr. Victor Babes Clinical Hospital of Infectious and Tropical Diseases, Bucharest, Romania (C.P. Popescu, M. Zaharia, G. Tardei, E. Ceausu, S.A. Florescu); European Society of Clinical Microbiology and Infectious Diseases Study Group for Infectious Diseases of the Brain, Basel, Switzerland (C.P. Popescu, M. Zaharia); Carol Davila University of Medicine and Pharmacy, Bucharest (C.P. Popescu, M. Zaharia, S. Ruta, S.A. Florescu); Cantacuzino National Medico–Military Institute for Research and Development, Bucharest (A.I. Cotar, S. Dinu, D. Badescu, C.S. Ceianu); Stefan S. Nicolau Institute of Virology, Bucharest (S. Ruta)

DOI: <https://doi.org/10.3201/eid2705.204598>

¹These authors contributed equally to this article.

positive and the rRT-PCR amplicons were sequenced. In the probable case, only the serum sample was positive, but no sequence could be obtained. Urine samples collected on day 3 after illness onset in 2 patients were also positive by rRT-PCR.

On the basis of the short sequence of the small genomic segment derived from our patient samples, we determined that the virus belongs to genetic lineage A. The sequences were deposited in the European Nucleotide Archive (accession nos. LR735597–603) (Figure)

The serologic tests performed poorly in these patients; IgM was detected in only 1 patient by indirect immunofluorescence test at the lowest dilution

of 1:10. In 2 convalescent patients, seroconversion for IgG was found in samples collected 28 days apart by indirect immunofluorescence test in 1 patient and by immunoblotting in both patients.

Conclusions

We describe 8 cases of CNS infections with TOSV, all in elderly patients, 7 of whom were residents of the city of Bucharest and 1 of the surrounding county (Ilfov). The onset dates ranged from June 17–September 1, overlapping the transmission period of WNV in the Bucharest area. Simultaneous occurrence of cases of vectorborne WNV and TOSV CNS infections were previously reported in southeastern Europe

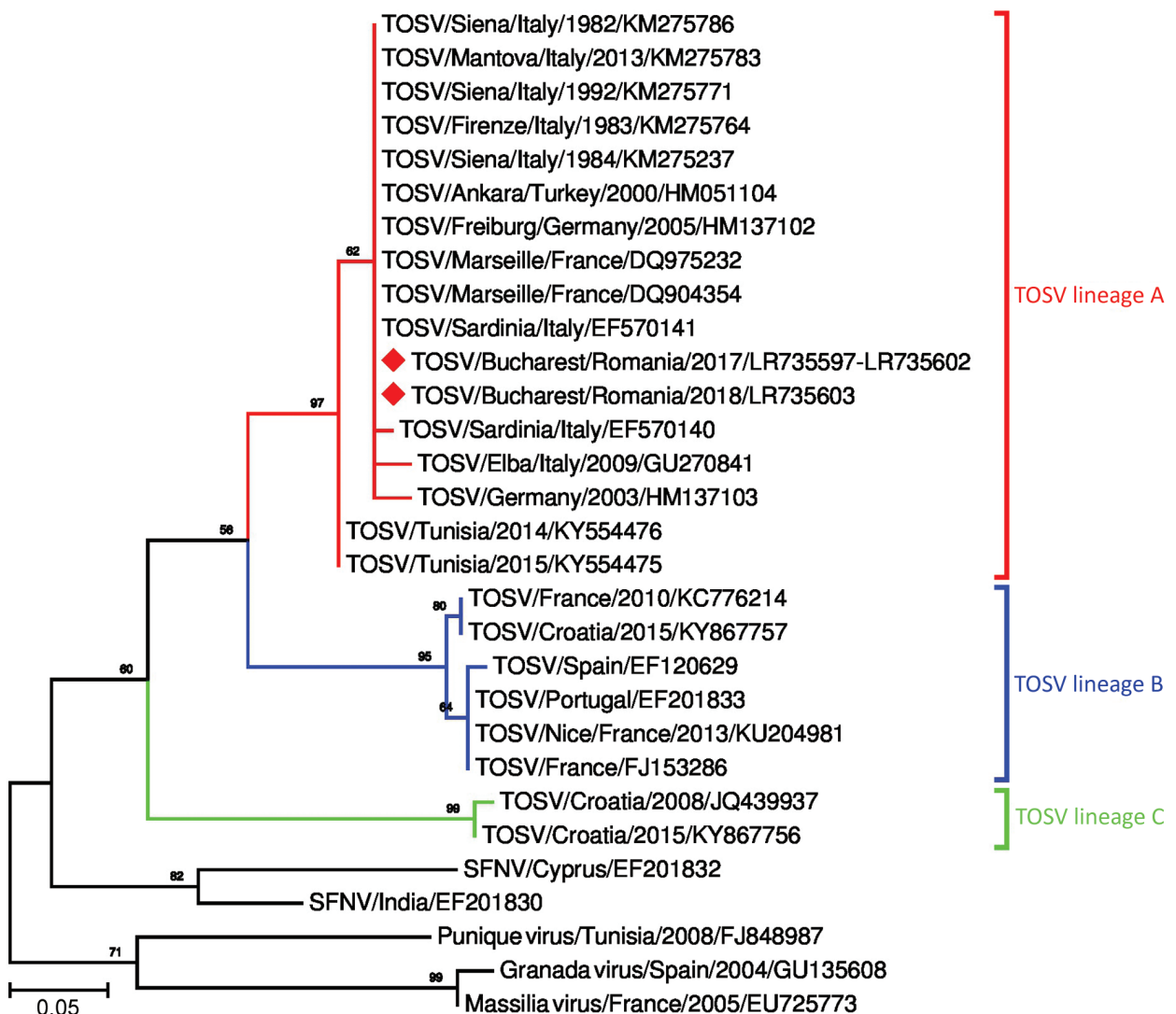

Figure. Phylogenetic tree of TOSV identified in 8 patients, Bucharest and surrounding area, Romania, 2017–2018, and reference sequences. Red diamonds indicate sequence obtained in this study; the other sequences included in the analysis were retrieved from GenBank. Numbers at nodes represent bootstrap percentages (values <50% are not shown). Phylogenetic relatedness was inferred from a 111-nt sequence of nucleocapsid gene, small segment (positions 1392–1502, numbering according to GenBank accession no. NC_006318.1) by using the neighbor-joining, Kimura 2-parameter method and 1,000 bootstrap replicates. SFNS, sandfly fever Naples virus; TOSV, Toscana virus.

(6). Progression to severe illness might be linked to older age, and this observation might be biased by the selection of cases referred to a tertiary-care hospital with an intensive care unit. TOSV has been previously associated with human neurologic infections, ranging from mild disease to severe cases, both in the autochthonous population and in travelers, but with a low mortality rate (1,7,8). A case of severe meningoencephalitis was previously reported in a brother and sister, both of whom recovered but had neurologic sequelae (9). Other neurologic manifestations such as Guillain-Barré syndrome, polymyeloradiculopathy, hydrocephalus, change of personality, or hearing loss have been described (4).

In our study, the diagnosis relied on rRT-PCR detection of the viral RNA, followed by amplicon sequencing, because very few samples showed serologic reactivity. Negative results obtained when the samples were tested by using standard nested PCRs for large and medium genes can be explained by the low viral load, as indicated by the high cycle threshold values (34.61–41.18) in rRT-PCR tests. Viral RNA was detected only in serum and CSF samples collected during the first 1–4 days after illness onset; urine proved to be a valuable specimen for molecular diagnosis, as previously reported (10).

The reason for the poor performance of serologic assays in our case series is not clear but might be related to the patients' immune status. An enzyme immunoassay test did not demonstrate high sensitivity, as previously reported, and the average percentage agreement between the commercial assays we used was low (57.8%), an observation also made by other researchers (10,11). On the other hand, all of our patients had an abrupt onset of symptoms, including rapid progression and hospitalization (median 2.4 days from onset, range 1–5 days). Sampling took place very early after illness onset, when antibodies levels are low and difficult to detect, possibly before seroconversion. The rapid death of 5 of the 8 patients precluded longitudinal antibody testing. In these cases, detection of TOSV RNA by using rRT-PCR, now the reference standard for TOSV diagnosis (2), was of paramount importance.

Genetic analysis based on a highly conserved 111-nt sequence showed that the circulating virus in Romania belonged to lineage A. This lineage has been described in Italy and southern France, in northern Africa (Tunisia), and in central and northern Anatolia (Turkey), but to our knowledge had never before recorded in southeastern Europe. Lineage B genotype has been reported in Spain, France, Portugal, Croatia, Morocco, and Turkey (4). A new

genetic lineage of TOSV (lineage C) has been detected in Croatia, where it was co-circulating with lineage B TOSV (12). A novel variant of TOSV most closely related to lineage C has been detected in Greece (7,13). Other co-circulation of different lineages has been reported France and Turkey (lineages A and B) (4,6). No differences have been observed in the clinical picture or disease severity associated with these TOSV genotypes (1,4).

The emergence of TOSV in an urban area in southeastern Romania warrants attention to the sand fly vector. During 1939–1952, according to clinical records, sand fly viruses causing sandfly fever (i.e., 3-day fever or pappataci fever), transmitted by *Phlebotomus papatasi* sandflies, were thought to be circulating in southern Romania, with outbreaks occurring during the summer months. Bucharest and the surrounding Ilfov County area were thought to have been affected during 1944–1946 (14).

No recent data on sand flies are available for urban Bucharest and its surrounding area. During recent years, the distribution of some *Phlebotomus* sand fly species harboring TOSV was updated for Romania, including *P. perfiliewi*, *P. neglectus*, *P. sergenti*, but not *P. perniciosus* (15). Given that only a handful of severe cases were diagnosed at a tertiary-care hospital, the real magnitude of TOSV human infections and those of affected areas are unknown and warrant further study.

Acknowledgments

The authors acknowledge valuable advice regarding laboratory diagnosis of Toscana virus, kindly offered by Remy Charrel.

The laboratory component of this work was supported by National Research Council/Advisory Council for Research Development and Innovation–Executive Unit for the Financing of Higher Education, Research, Development and Innovation (project no. PN-III-P1.2-PCCDI-2017-0005/2018, as part of National Research-Development and Innovation Plan III).

About the Author

Dr. Popescu, is an assistant professor in the Virology Department of Carol Davila University of Medicine and Pharmacy, head of the Infectious and Tropical Diseases Department of Dr. Victor Babes Clinical Hospital of Infectious and Tropical Diseases, and a member of the European Society of Clinical Microbiology and Infectious Diseases Study Group for Infectious Diseases of the Brain. His current research focuses on viral infections of the central nervous system.

References

- Charrel RN, Bichaud L, de Lamballerie X. Emergence of Toscana virus in the Mediterranean area. *World J Virol*. 2012;1:135–41. <https://doi.org/10.5501/wjv.v1.i5.135>
- Charrel RN, Berenger JM, Laroche M, Ayhan N, Bitam I, Delaunay P, et al. Neglected vector-borne bacterial diseases and arboviruses in the Mediterranean area. *New Microbes New Infect*. 2018;26:S31–6. <https://doi.org/10.1016/j.nmni.2018.08.015>
- Barzon L. Ongoing and emerging arbovirus threats in Europe. *J Clin Virol*. 2018;107:38–47. <https://doi.org/10.1016/j.jcv.2018.08.007>
- Ayhan N, Charrel RN. An update on Toscana virus distribution, genetics, medical and diagnostic aspects. *Clin Microbiol Infect*. 2020;26:1017–23. <https://doi.org/10.1016/j.cmi.2019.12.015>
- Popescu CP, Florescu SA, Cotar AI, Badescu D, Ceianu CS, Zaharia M, et al. Re-emergence of severe West Nile virus neuroinvasive disease in humans in Romania, 2012 to 2017 – implications for travel medicine. *Travel Med Infect Dis*. 2018;22:30–5. <https://doi.org/10.1016/j.tmaid.2018.03.001>
- Erdem H, Ergunay K, Yilmaz A, Naz H, Akata F, Inan AS, et al. Emergence and co-infections of West Nile virus and Toscana virus in Eastern Thrace, Turkey. *Clin Microbiol Infect*. 2014;20:319–25. <https://doi.org/10.1111/1469-0691.12310>
- Papa A, Paraforou T, Papakonstantinou I, Pagdatoglou K, Kontana A, Koukoubani T. Severe encephalitis caused by Toscana virus, Greece. *Emerg Infect Dis*. 2014;20:1417–9. <https://doi.org/10.3201/eid2008.140248>
- Dupouey J, Bichaud L, Ninove L, Zandotti C, Thirion-Perrier L, de Lamballerie X, et al. Toscana virus infections: a case series from France. *J Infect*. 2014;68:290–5. <https://doi.org/10.1016/j.jinf.2013.11.006>
- Baldelli F, Ciufolini MG, Francisci D, Marchi A, Venturi G, Fiorentini C, et al. Unusual presentation of life-threatening Toscana virus meningoencephalitis. *Clin Infect Dis*. 2004;38:515–20. <https://doi.org/10.1086/381201>
- Ergunay K, Ayhan N, Charrel RN. Novel and emergent sandfly-borne phleboviruses in Asia Minor: a systematic review. *Rev Med Virol*. 2017;27:27. <https://doi.org/10.1002/rmv.1898>
- Ergunay K, Litzba N, Lo MM, Aydoğan S, Saygan MB, Us D, et al. Performance of various commercial assays for the detection of Toscana virus antibodies. *Vector Borne Zoonotic Dis*. 2011;11:781–7. <https://doi.org/10.1089/vbz.2010.0224>
- Ayhan N, Alten B, Iovic V, Martinkovic F, Kasap OE, Ozbel Y, et al. Cocirculation of two lineages of Toscana virus in Croatia. *Front Public Health*. 2017;5:336. <https://doi.org/10.3389/fpubh.2017.00336>
- Papa A. Emerging arboviruses of medical importance in the Mediterranean region. *J Clin Virol*. 2019;115:5–10. <https://doi.org/10.1016/j.jcv.2019.03.007>
- Lupașcu G, Agvrioloaei P, Costin ME, Zelig M, Radvov G, Feodorovici S, et al. Contributions to the study of pappataci fever [in Romanian]. *Rev Stiint Med*. 1956;8:265–9.
- Cazan CD, Păstrav IR, Ionică AM, Oguz G, Erisoz Kasap O, Dvorak V, et al. Updates on the distribution and diversity of sand flies (Diptera: Psychodidae) in Romania. *Parasit Vectors*. 2019;12:247. <https://doi.org/10.1186/s13071-019-3507-7>

Address for correspondence: Corneliu Petru Popescu, Carol Davila University of Medicine and Pharmacy, Dr. Victor Babes Clinical Hospital of Infectious and Tropical Diseases, Sos Mihai Bravu 281, Sector 3, Bucharest, Romania; email: cornel160@yahoo.com

EID Podcast Telework during Epidemic Respiratory Illness



The COVID-19 pandemic has caused us to reevaluate what “work” should look like. Across the world, people have converted closets to offices, kitchen tables to desks, and curtains to videoconference back-grounds. Many employees cannot help but wonder if these changes will become a new normal.

During outbreaks of influenza, corona-viruses, and other respiratory diseases, telework is a tool to promote social distancing and prevent the spread of disease. As more people telework than ever before, employers are considering the ramifications of remote work on employees’ use of sick days, paid leave, and attendance.

In this EID podcast, Dr. Faruque Ahmed, an epidemiologist at CDC, discusses the economic impact of telework.

Visit our website to listen:
<https://go.usa.gov/xfcM>

**EMERGING
INFECTIOUS DISEASES®**

Emergence of Toscana Virus, Romania, 2017–2018

Appendix

Methods

Case Definition

For encephalitis diagnosis the case definition from the 2013 Consensus Statement of the International Encephalitis Consortium was used. The major criterion was altered mental status (defined as decreased or altered level of consciousness, lethargy, or personality change) lasting ≥ 24 hours, with no alternative cause identified. Minor criteria were fever (temperature $\geq 38^{\circ}\text{C}$), generalized or partial seizures, new onset of focal neurologic findings, CSF leukocyte count ≥ 5 cells/mm³, and abnormality of brain parenchyma on neuroimaging suggestive of encephalitis (1).

The main laboratory criterion was direct diagnosis of TOSV RNA, using real-time RT-PCR, a reference test for diagnostic purpose (2), followed by genomic sequencing. A positive sample by real-time RT-PCR, that could not be sequenced was defined as a probable case (3).

Laboratory Investigation

Paired samples of cerebrospinal fluid (CSF) and serum were collected from all patients at admission; a urine sample and a late serum sample at 28 days post-onset were also available for two patients.

Molecular Diagnosis

Molecular diagnosis was performed following Weidmann et al (4) protocol based on the primers and TaqMan probe for detection of TOSV targeting the S segment of the viral genome. RNA was extracted from different clinical samples (CSF, serum, plasma and urine) of suspected patients using QIamp viral RNA Mini kit (Qiagen, Hilden, Germany), according to the manufacturer's instructions. The viral RNA was reverse transcribed and amplified using QuantiTect Probe RT-PCR kit (Qiagen, Germany) on Stratagene Mx3005P Real-Time PCR System. The following thermal profile was used: RT was performed at $52^{\circ}\text{C}/30$ min, followed by

polymerase activation at 95°C/15 min, 45 cycles of PCR at 94°C/15 s, 60°C/60 s. The primers and probe were used at final concentration of 0.36 µM, respectively 0.18 µM. Non template control used was nuclease free water, being included in each PCR run for validation. The standard nested PCRs for L and M segment were also performed (5).

Real-Time RT-PCR amplicons were purified using AmPure XP paramagnetic beads (Beckman Coulter) and sequenced with BigDye Terminator v3.1 Cycle Sequencing Kit on a SeqStudio Genetic Analyzer System (Applied Biosystems). Raw sequences were visually inspected, edited and their primer binding sites were removed with BioEdit version 7.0.5.3 (6). Phylogeny was inferred with Mega7 (7) from a DNA fragment spanning positions 1392–1502 (numbering according to NC_006318.1) of nucleocapsid gene, segment S.

Antibodies

Antibodies to sandflies viruses were tested with commercial kits. For screening, indirect immunofluorescence test (IIFT) for Sandfly fever virus Mosaic types Sicilian, Naples, Toscana, Cyprus IgM and IgG (Euroimmun, Luebeck, Germany) were used in 2017, and the EIA test Enzywell Toscana virus IgG/IgM (Diesse Diagnostica, Siena, Italy) was used in 2018. Immunoblotting assay *recomLine* HantaPlus IgG and IgM Strip-Immunoassay (Mikrogen Diagnostik, Neuried, Germany), with antigens produced by recombinant techniques, for the detection of IgG and IgM antibodies against various Hantaviruses, as well as Sandfly Fever Viruses (SFFV) serotypes Toscana and Sicilian, was used as a confirmatory support test.

References

1. Ayhan N, Charrel RN. An update on Toscana virus distribution, genetics, medical and diagnostic aspects. Clin Microbiol Infect. 2020;26:1017–23. [PubMed https://doi.org/10.1016/j.cmi.2019.12.015](https://doi.org/10.1016/j.cmi.2019.12.015)
2. Venkatesan A, Tunkel AR, Bloch KC, Luring AS, Sejvar J, Bitnun A, et al.; International Encephalitis Consortium. Case definitions, diagnostic algorithms, and priorities in encephalitis: consensus statement of the international encephalitis consortium. Clin Infect Dis. 2013;57:1114–28. [PubMed https://doi.org/10.1093/cid/cit458](https://doi.org/10.1093/cid/cit458)
3. Centers for Disease Control and Prevention. Arboviral diseases, neuroinvasive and non-neuroinvasive

2015 case definition [cited 2020 Nov 10]. <https://wwwn.cdc.gov/nndss/conditions/arboviral-diseases-neuroinvasive-and-non-neuroinvasive/case-definition/2015>

4. Weidmann M, Sanchez-Seco MP, Sall AA, Ly PO, Thiongane Y, Lô MM, et al. Rapid detection of important human pathogenic Phleboviruses. *J Clin Virol.* 2008;41:138–42. [PubMed](#) <https://doi.org/10.1016/j.jcv.2007.10.001>
5. Sánchez-Seco MP, Echevarría JM, Hernández L, Estévez D, Navarro-Marí JM, Tenorio A. Detection and identification of Toscana and other phleboviruses by RT-nested-PCR assays with degenerated primers. *J Med Virol.* 2003;71:140–9. [PubMed](#) <https://doi.org/10.1002/jmv.10465>
6. Hall TA. BioEdit: a user-friendly biological sequence alignment editor and analysis program for Windows 95/98/NT. *Nucleic Acids Symp Ser.* 1999;41:95–8.
7. Tamura K, Dudley J, Nei M, Kumar S. MEGA4: Molecular Evolutionary Genetics Analysis (MEGA) software version 4.0. *Mol Biol Evol.* 2007;24:1596–9. [PubMed](#) <https://doi.org/10.1093/molbev/msm092>

Appendix Table. Case series of Toscana virus infection in Romania 2017–18

No.	Case/year	Age	Onset/residence/ Length of stay	Sample/Day post onset	IgM	IgG	Real- time PCR TOSV (Ct)	Sequence	TOSV infection	Clinical findings/ Computed tomography/Cerebrospinal fluid	Comorbidities	Outcome
1	Case 1/2017, Encephalitis	91	June 17/ Ilfov county/10 d	Serum/Day 2 CSF/Day 2	Neg ¹ NT	Neg ¹ NT	39.14 34.61	No Yes	Confirmed	Fever, psychomotor agitation, loss of consciousness, coma/Cerebral atrophy/CSF: normal	Hypertension, congestive heart failure, ischemic heart disease, stroke sequelae	Died
2	Case 2/2017, Encephalitis	68	August 12/Bucharest/4 d	Serum/Day 2 CSF/Day 2	Neg ¹ NT	Neg ¹ NT	37.26 36.96	Yes Yes	Confirmed	Fever, loss of consciousness, confusion, drowsiness myoclonus, coma./Cerebral atrophy and occipital stroke sequelae; CSF: Mild increase in proteins	Hypertension, diabetes mellitus, obesity, Non- Hodgkin lymphoma	Died
3	Case 3/2017, Encephalitis	72	July 28/Bucharest/21 d	Serum/Day 3 CSF/Day 3	Neg ¹ NT	Neg ¹ NT	37.72 37.97	Yes Yes	Confirmed	Fever, arthralgia, insomnia, aphasia, confusion, psychomotor agitation; CSF: mild increase in proteins, 6 leukocytes/mm ³	Hypertension	Complete resolution
4	Case 4 /2017, Encephalitis	79	August 2/Bucharest/19 d	Serum/Day 4 CSF/Day 4	Neg ¹ NT	Neg ¹ NT	41.13 38.47	Yes Yes	Confirmed	Fever, confusion, aphasia/Normal/CSF: Mild increase in proteins	Diabetes mellitus type II Ischemic heart disease	Died
5	Case 5/2017, Meningoencephalitis	70	August 7/Bucharest/4 d	Serum/Day 4 CSF/Day 4	Pos ¹ 1/10 NT	Neg ¹ NT	40.97 37.96	Yes Yes	Confirmed	Fever, chills, headache, vomiting, confusion, coma/Normal/CSF: Elevated proteins, 68 leukocytes/mm ³	Diabetes mellitus type II, Ischemic heart disease, Atrial fibrillation, Congestive heart failure, Diabetic polyneuropathy and arteriopathy	Died
6	Case 6/2017, Encephalitis	85	August13/Bucharest/6 d	Serum/Day 1 CSF/Day 1	Neg ¹ NT	Neg ¹ NT	41.18 No Ct	No -	Probable	Fever, confusion, coma/Normal/CSF: normal	Hypertension, Stroke sequelae, Chronic renal failure	Died
7	Case 7/2017, Encephalitis	78	August 24/Bucharest/12 d	Serum/Day 0 CSF/Day 0 Serum/Day 3 Urine/Day 3 Serum/Day 28	Neg ^{1,3} NT Neg ¹ NT Neg ^{1,3}	Neg ^{1,3} NT Neg ¹ NT Pos ^{1,3}	36.05 38.42 Neg 36.29 NT	Yes Yes - No -	Confirmed	Fever, stiff neck, right hemiparesis, aphasia/Normal/CSF: Normal	Hypertension, Alzheimer disease	Recovery with sequelae

8	Case 8/ 2018, Encephalitis	79	August 15/Bucharest/32 d	Serum/Day 3	Neg ^{2,3}	Border- line ^{2,3}	37.53	Yes	Confirmed	Fever, aphasia, tetraparesis, obtundation, vomiting, stiff neck, coma/Normal/CSF: 6 leukocyte cells/mm ³	Parkinson disease, Hypothyroidism	Recovery with sequelae
				Plasma/Day 3	NT	NT	36.50	Yes				
				CSF/Day 3	NT	NT	36.66	Yes				
				Urine/Day3	NT	NT	35.75	Yes				
				Serum/Day 10	Neg ³	Border- line ³	NT	-				
				Serum/Day 28	Neg ³	Pos ³	NT	-				

¹IIFT, ²ELISA, ³ Immunoblotting.