## Recurrent Swelling and Microfilaremia Caused by Dirofilaria repens Infection after Travel to India

Lena Huebl, Dennis Tappe, Manfred Giese, Sandra Mempel, Egbert Tannich, Benno Kreuels, Michael Ramharter, Luzia Veletzky, Johannes Jochum

Human subcutaneous dirofilariasis is an emerging mosquitoborne zoonosis. A traveler returning to Germany from India experienced *Dirofilaria* infection with concomitant microfilaremia. Molecular analysis indicated *Dirofilaria repens* nematodes of an Asian genotype. Microfilaremia showed no clear periodicity. Presence of *Wolbachia* endosymbionts enabled successful treatment with doxycycline.

irofilariasis is a zoonotic filarial infection transmitted through the bite of mosquitoes of various species. Several species of Dirofilaria microfilariae, most frequently D. repens and D. immitis, can infect humans. D. repens nematodes cause microfilaremic infection in dogs and other carnivores, which serve as reservoirs. Because humans are aberrant hosts, larvae usually develop into immature, nonfertile worms unable to produce microfilariae (1). Patients often report recurrent swelling with subsequent development of subcutaneous nodules, most commonly in the periorbital region (2). For most cases, surgical removal and histopathologic examination of the worm leads to diagnosis (3). D. repens microfilariae circulating in peripheral blood have been detected in humans only rarely (4,5), and information on periodicity of microfilaremia in aberrant hosts is lacking. One case report describes sampling of *D. repens* microfilariae

Author affiliations: University Medical Center Hamburg-Eppendorf, Hamburg, Germany (L. Huebl, B. Kreuels, M. Ramharter, L. Veletzky, J. Jochum); Bernhard Nocht Institute for Tropical Medicine, Hamburg (L. Huebl, D. Tappe, E. Tannich, B. Kreuels, M. Ramharter, L. Veletzky, J. Jochum); German Armed Forces Hospital, Hamburg (M. Giese); Radiologische Allianz, Hamburg (S. Mempel); German Center for Infection Research, Partner Site Hamburg-Lübeck-Borstel-Riems, Hamburg (L. Veletzky)

DOI: https://doi.org/10.3201/eid2706.210592

from morning to midday on a single day and detection of microfilariae in the morning (5). Sequencing of the parasite's mitochondrial 12S rDNA has revealed European, African, and Asian genotypes of *D. repens* microfilariae. Successful treatment of *D. repens* infection with doxycycline, which targets the bacterial endosymbiont *Wolbachia*, has been reported (6). To our knowledge, *Wolbachia* bacteria have not been detected in *D. repens* microfilariae of the Asian genotype.

### The Case

In April 2020, a 38-year-old man visited the outpatient clinic for tropical medicine at the Bernhard Nocht Institute for Tropical Medicine (Hamburg, Germany) 1 week after undergoing endonasal surgery for chronic sinusitis, reporting recurrent facial swelling. Nasal congestion and putrid discharge had started during a 5-week stay in Mysore, South India, his eighth trip in 5 years to the region to attend yoga classes. Two months after returning to Germany, he underwent therapeutic endoscopic septoplasty. Postoperatively, a soft tissue swelling in the right infraorbital and temporal region and general apathy developed, unresponsive to antibacterial therapy. Over 5 weeks, a low-grade eosinophilia of  $0.72 \times 10^9/L$  (10% of total leukocytes) increased to  $0.94 \times 10^9/L$  (14%). The result of an in-house panfilarial IgG-detecting ELISA that used a *D. immitis* extract as antigen was positive. Liver and kidney function test and serologic test results for Strongyloides, Toxocara, Fasciola, Paragonimus, *Cysticerca*, and *Gnathostoma* were unremarkable.

Five weeks after his initial visit to our clinic, the patient noticed a painless temporal mass (Figure 1, panel A). Magnetic resonance imaging demonstrated a 10-mm encapsulated lenticular formation

<sup>&</sup>lt;sup>1</sup>These senior authors contributed equally to this article.

in the deep subcutaneous tissue (Figure 1, panel B). The lesion was surgically removed, and histologic examination showed an adult nematode (Figure 1, panel C). Filtration of 5 mL peripheral blood after hypotonic lysis of blood cells and subsequent Giemsa staining of the filter revealed microfilariae with the morphologic characteristics of D. repens (7) (Figure 1, panel D; Appendix, https://wwwnc.cdc. gov/EID/article/27/6/21-0592-App1.pdf; https://wwwnc.cdc.gov/EID/article/27/6/21-0592-V1.htm; Video 2, https://wwwnc.cdc.gov/ EID/article/27/6/21-0592-V2.htm). Sequencing and analysis (https://blast.ncbi.nlm.nih.gov/ Blast.cgi) of a 463-bp fragment of the mitochondrial 12S rDNA (8) amplified from the adult worm and the microfilariae revealed 97.9%-99.2% homology with the Asian genotype of D. repens isolates from India (GenBank accession nos. GQ292761, KX265050, MT808309), followed by 95.6% homology with D. repens isolates from Europe (Greece, accession no. MK192091; Italy accession no., KX265072; Hungary, accession no. KX265070).

To assess possible periodicity of the microfilaremia, we sampled 5 mL of venous blood 4 times daily for 3 consecutive days and counted microfilariae after blood filtration. Blood was collected at fixed times during the day (6:30 AM, 12:00 AM, 6:00 PM, and 10:30 PM). Microfilariae were detectable in varying

densities in all blood samples; counts fluctuated between 13 and 35 microfilariae/mL. On 2 days, the microfilaremia was highest in the evening and lowest in the morning samples, whereas on 1 day, the inverse pattern was observed. Thus, although it seems that microfilaremia substantially fluctuates during the day, this short assessment found no clear circadian rhythm of *D. repens* microfilaremia (Figure 2). To test for the presence of endosymbionts, we performed a recently published PCR that detects the FtsZ clade of Wolbachia (9). PCRs on microfilariae and adult worm samples were positive. With a goal of curative treatment, we administered doxycycline at 200 mg daily for 4 weeks, followed by a 15-mg dose of ivermectin. The patient fully recovered; eosinophil counts returned to reference ranges and microfilaremia disappeared.

### Conclusions

The areas where human subcutaneous dirofilariasis is endemic are increasing, probably because of climate change, host mobility, and global travel (10). Thus, cases are increasing in areas where this disease is not endemic.

We report a case of microfilaremic *D. repens* infection, which was initially noted as recurrent swelling, in a human. Molecular analysis indicated an Asian genotype of *D. repens* nematodes, which has also

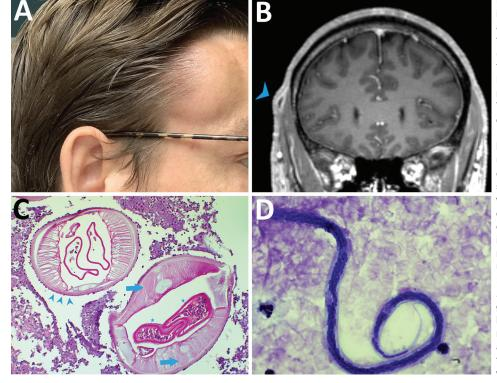

Figure 1. Dirofilaria repens infection in man in Germany after travel to India. A) Painless temporal subcutaneous swelling (image taken by the patient at the time of maximal protrusion). B) Contrast-enhanced magnetic resonance image (fat-saturated T1-weighted sequences) demonstrating a subcutaneous 10-mm lesion with central hypointensity and contrast uptake of the surrounding capsule (arrowhead). C) Crosssection through adult D. repens worm in subcutaneous tissue, demonstrating the cuticle with external ridges (arrow heads) and internal structures such as smooth muscle fibers (arrows) and gravid uteri (stars). Original magnification ×100; periodic acid-Schiff stain. D) D. repens microfilaria of the Asian genotype. Typical features include lack of a sheath, 2-3 separate nuclei in the head space, and absence of nuclei in the tip of the tail. Original magnification ×1,000 with oil; Giemsa stain.

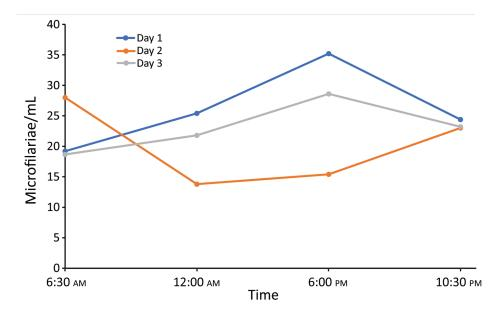

Figure 2. Circulating microfilariae/1 mL blood tested 4 times/day for 3 consecutive days in man in Germany with *Dirofilaria repens* infection after travel to India.

been referred to as Candidatus Dirofilaria hongkongensis. Recurrent swellings are often misdiagnosed, not taken seriously, and therefore diagnosed late. Most cases of human dirofilariasis are diagnosed after surgical removal of the adult nematode and subsequent histologic workup (3). D. repens microfilaremia in humans has been only rarely described (4,5). Several filarial species result in periodic microfilaremia (11), and these fluctuations can be substantial and relevant for diagnosis. Previous studies of dogs have shown that D. immitis and D. repens microfilaremia fluctuates throughout the day and peaks at night (12). Our results showed no clear circadian rhythm, but microfilaremia tended to be higher in the evening, similar to that of canine hosts. However, at time of blood collection, the patient had received the first doses of doxycycline, which might have affected our results.

In our investigation, the adult worm as well as the microfilariae were positive for *Wolbachia*. Doxycycline targeting this bacterial endosymbiont might thus be a treatment option similar to that for infection with other species of filariae (13). Molecular analysis of adult worms or microfilariae can reveal new genotypes, thereby increasing our knowledge of parasite biology and ecology (9). According to previous reports, *D. repens* of the Asian genotype is distributed on the Indian subcontinent (14,15). It remains unclear whether some genetic variants differ in their ability to mature and produce microfilaremia in the human host.

Localized subcutaneous swellings, particularly in the periorbital region, are a typical clinical presentation of *D. repens* infection; however, diagnosis might be difficult because of the absence of microfilaremia, eosinophilia, or positive serologic results. However, if microfilariae are detectable, they display specific features that enable microscopic differentiation. In conclusion, paramount for establishing the diagnosis of *D. repens* infection of individual patients are in-depth history taking, a high clinical suspicion, and targeted laboratory evaluation.

### Acknowledgments

We thank the patient for providing consent to publish the photograph and clinical data and especially for participating in the periodicity sampling. We also thank Birgit Muntau and Christine Wegner for skillful technical assistance and Jana Held for providing the *Wolbachia* PCR protocol.

### About the Author

Dr. Huebl is a resident for tropical medicine at the Department of Tropical Medicine, Bernhard Nocht Institute for Tropical Medicine, and First Department of Medicine, University Medical Center Hamburg-Eppendorf, Hamburg, Germany. She is pursuing a PhD in public health degree at the Medical University of Vienna.

### References

- Simón F, Siles-Lucas M, Morchón R, González-Miguel J, Mellado I, Carretón E, et al. Human and animal dirofilariasis: the emergence of a zoonotic mosaic. Clin Microbiol Rev. 2012;25:507–44. https://doi.org/10.1128/CMR.00012-12
- Ermakova LA, Nagorny SA, Krivorotova EY, Pshenichnaya NY, Matina ON. *Dirofilaria repens* in the Russian Federation: current epidemiology, diagnosis, and treatment from a federal reference center perspective. Int J Infect Dis. 2014;23:47–52. https://doi.org/10.1016/j.ijid.2014.02.008

### **DISPATCHES**

- 3. Pampiglione S, Rivasi F, Angeli G, Boldorini R, Incensati RM, Pastormerlo M, et al. Dirofilariasis due to *Dirofilaria repens* in Italy, an emergent zoonosis: report of 60 new cases. Histopathology. 2001;38:344–54. https://doi.org/10.1046/j.1365-2559.2001.01099.x
- Potters I, Vanfraechem G, Bottieau E. Dirofilaria repens nematode infection with microfilaremia in traveler returning to Belgium from Senegal. Emerg Infect Dis. 2018;24:1761–3. https://doi.org/10.3201/eid2409.180462
- Kłudkowska M, Pielok Ł, Frąckowiak K, Masny A, Gołąb E, Paul M. *Dirofilaria repens* infection as a cause of intensive peripheral microfilariemia in a Polish patient: process description and cases review. Acta Parasitol. 2018;63:657–63. https://doi.org/10.1515/ap-2018-0077
- Lechner AM, Gastager H, Kern JM, Wagner B, Tappe D. Case report: successful treatment of a patient with microfilaremic dirofilariasis using doxycycline. Am J Trop Med Hyg. 2020;102:844–6. https://doi.org/10.4269/ ajtmh.19-0744
- 7. Liotta JL, Sandhu GK, Rishniw M, Bowman DD. Differentiation of the microfilariae of *Dirofilaria immitis* and *Dirofilaria repens* in stained blood films. J Parasitol. 2013;99:421–5. https://doi.org/10.1645/12-10.1
- Casiraghi M, Bain O, Guerrero R, Martin C, Pocacqua V, Gardner SL, et al. Mapping the presence of Wolbachia pipientis on the phylogeny of filarial nematodes: evidence for symbiont loss during evolution. Int J Parasitol. 2004;34:191– 203. https://doi.org/10.1016/j.ijpara.2003.10.004
- 9. Sandri TL, Kreidenweiss A, Cavallo S, Weber D, Juhas S, Rodi M, et al. Molecular epidemiology of *Mansonella* species in Gabon. J Infect Dis. 2021;223:287–96. https://doi.org/10.1093/infdis/jiaa670
- 10. Capelli G, Genchi C, Baneth G, Bourdeau P, Brianti E, Cardoso L, et al. Recent advances on *Dirofilaria repens* in dogs and humans in Europe. Parasit Vectors. 2018;11:663. https://doi.org/10.1186/s13071-018-3205-x
- 11. Hawking F. The 24-hour periodicity of microfilariae: biological mechanisms responsible for its production and control. Proc R Soc Lond B Biol Sci. 1967;169:59–76. https://doi.org/10.1098/rspb.1967.0079
- Ionică AM, Matei IA, D'Amico G, Bel LV, Dumitrache MO, Modrý D, et al. *Dirofilaria immitis* and *D. repens* show circadian co-periodicity in naturally co-infected dogs. Parasit Vectors. 2017;10:116. https://doi.org/10.1186/ s13071-017-2055-2
- Taylor MJ, Hoerauf A, Townson S, Slatko BE, Ward SA. Anti-Wolbachia drug discovery and development: safe macrofilaricides for onchocerciasis and lymphatic filariasis. Parasitology. 2014;141:119–27. https://doi.org/10.1017/ S0031182013001108
- 14. Winkler S, Pollreisz A, Georgopoulos M, Bagò-Horvath Z, Auer H, To KK, et al. Candidatus *Dirofilaria hongkongensis* as causative agent of human ocular filariosis after travel to India. Emerg Infect Dis. 2017;23:1428–31. https://doi.org/10.3201/eid2308.170423
- Poppert S, Hodapp M, Krueger A, Hegasy G, Niesen WD, Kern WV, et al. *Dirofilaria repens* infection and concomitant meningoencephalitis. Emerg Infect Dis. 2009;15:1844–6. https://doi.org/10.3201/eid1511.090936

Address for correspondence: Lena Huebl, Department of Tropical Medicine, Bernhard Nocht Institute for Tropical Medicine, and First Department of Medicine, University Medical Center Hamburg-Eppendorf, Martinistraße 52, 20246 Hamburg, Germany; email: l.huebl@uke.de

# EID Podcast Enterovirus D68 and Acute Flaccid Myelitis, 2020

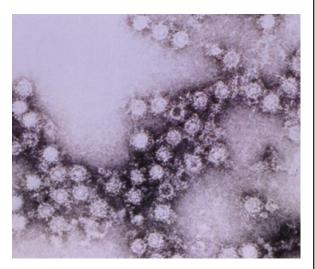

Around 2014, a mysterious, polio-like illness emerged in California and Colorado. Acute flaccid myelitis (AFM) primarily infects children, and if untreated, can lead to paralysis and respiratory failure. Despite extensive surveillance and research campaigns, the true cause of this debilitating disease remains unknown.

New research has shed light on a possible connection between AFM and a pathogen called enterovirus D68.

In this EID podcast, Dr. Sarah Kidd, a medical epidemiologist at CDC, and Sarah Gregory discuss what is known—and unknown—about AFM.

Visit our website to listen: https://go.usa.gov/x7CkY

### EMERGING INFECTIOUS DISEASES®