

Novel Clinical Monitoring Approaches for Reemergence of Diphtheria Myocarditis, Vietnam

Ho Quang Chanh, Huynh Trung Trieu, Huynh Ngoc Thien Vuong,
Tran Kim Hung, Tu Qui Phan, James Campbell, Caitlin Pley, Sophie Yacoub

Diphtheria is a life-threatening, vaccine-preventable disease caused by toxigenic *Corynebacterium* bacterial species that continues to cause substantial disease and death worldwide, particularly in vulnerable populations. Further outbreaks of vaccine-preventable diseases are forecast because of health service disruptions caused by the coronavirus disease pandemic. Diphtheria causes a spectrum of clinical disease, ranging from cutaneous forms to severe respiratory infections with systemic complications, including cardiac and neurologic. In this synopsis, we describe a case of oropharyngeal diphtheria in a 7-year-old boy in Vietnam who experienced severe myocarditis complications. We also review the cardiac complications of diphtheria and discuss how noninvasive bedside imaging technologies to monitor myocardial function and hemodynamic parameters can help improve the management of this neglected infectious disease.

Diphtheria was once a leading cause of childhood death globally, but cases worldwide have been dramatically reduced over the few past decades by mass vaccination campaigns followed by routine childhood vaccination (1). More than 22,000 cases of diphtheria were reported globally in 2019, compared with >97,000 cases in 1980, although both figures are likely to be underestimates (1–3). However, progress has been grossly uneven; although high-income countries rarely see cases, low- and middle-income countries (LMICs), where the disease remains endemic, frequently grapple with outbreaks (2). Annual reported cases have been rising in the past

decade, increasing by nearly 5 times during 2010–2019 (Figure 1), likely as a result of improved surveillance and reporting systems, sporadic conflict-associated outbreaks, and other global phenomena such as vaccine hesitancy and migration. Diphtheria is particularly likely to reemerge in settings of conflict or political turmoil, as a result of crowding, inconsistent vaccination, and a lack of public health infrastructure to treat cases and stem further spread (2). In recent years, several major outbreaks have occurred in fragile settings, including in Haiti, Venezuela, and Yemen and among Rohingya refugees (4–7). Vaccination coverage in children has stagnated at ≈86% since 2010 (2), and pockets of incomplete vaccination are present in all countries (3). The effects of coronavirus disease (COVID-19) on vaccination, case management, and surveillance data quality are not yet known but are likely to reduce vaccination rates even further.

In Vietnam, during 2004–2019, annual cases of diphtheria ranged from 6 to 53 cases and showed a clear increasing trend (8). In the first 9 months of 2020, a large outbreak of 198 cases was reported, mostly in the central highlands (8). Although the estimated vaccination rate for 3 doses of the combined diphtheria, tetanus toxoid, and pertussis vaccine was ≈96% in 2014, maintaining vaccination coverage in mountainous and remote areas remains a challenge (9). The national public health program has been further disrupted by the COVID-19 pandemic. Several vaccination campaigns have been delayed or cancelled because of restrictions and ongoing public fear of COVID-19.

A diagnosis of diphtheria is made on the basis of clinical features, pathogen isolation, and presence of diphtheria toxin or of the *tox* gene (10). Severe diphtheria is usually associated with cardiac and neurologic complications because of the high affinity of diphtheria toxin with these tissues (11). Antitoxin is

Author affiliations: Hospital for Tropical Diseases, Ho Chi Minh City, Vietnam (H.Q. Chanh, H.T. Trieu, H.N.T. Vuong, T.K. Hung, T.Q. Phan); Oxford University Clinical Research Unit, Ho Chi Minh City (H.Q. Chanh, H.T. Trieu, J. Campbell, S. Yacoub); University of Cambridge, School of Clinical Medicine, Cambridge, United Kingdom (C. Pley); University of Oxford Centre for Tropical Medicine and Global Health, Oxford, United Kingdom (S. Yacoub)

DOI: <https://doi.org/10.3201/eid2802.210555>

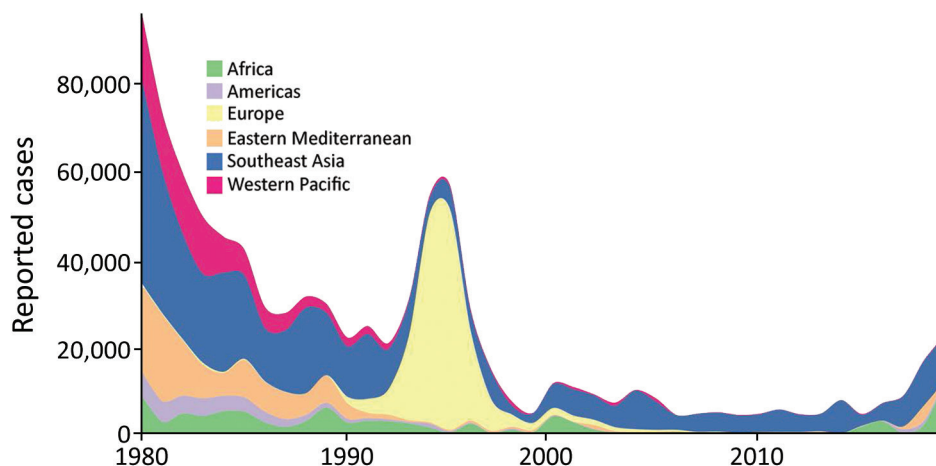

Figure 1. Global and regional epidemiologic trends in reported cases of diphtheria, 1980–2019. Cases shown are those reported to the World Health Organization and the United Nations Children's Fund.

considered the cornerstone of the prevention of severe complications and death and should be readily available. However, a global shortage of diphtheria antitoxin (DAT) is ongoing, which hinders availability in low-resource settings (12). In Vietnam, only a few tertiary hospitals have DAT readily available for early treatment. In recent years, the advance in non-invasive bedside monitoring has enabled early detection of deterioration and more timely intervention, which could improve patient outcomes.

In this article, we describe a case referred to our department at the Hospital for Tropical Diseases in Ho Chi Minh City, Vietnam. After late manifestation of severe diphtheria, the case-patient experienced toxin-mediated complications, including diphtheria myocarditis and neuropathy. We review and discuss the cardiac complications of diphtheria, with a particular focus on how noninvasive bedside imaging technologies to monitor myocardial function and hemodynamic parameters can help improve the management of this neglected infectious disease. We also provide results of a literature search for diphtheria myocarditis based on our search strategy and selection criteria (Appendix, <https://wwwnc.cdc.gov/EID/article/28/2/21-0555-App1.pdf>).

The Case-Patient

In July 2020, a 7-year-old boy was brought a provincial hospital in Kon Tum, a highland area of Vietnam, for a 2-day history of a high fever, poor appetite, sore throat, and a progressively swollen neck. He had no unwell contacts, and the boy's vaccination status was unknown. Clinical examination revealed a swollen neck and pharyngitis with a thick gray pseudomembrane covering the pharynx and tonsils (Figure 2). The patient received a diagnosis of suspected pharyngeal diphtheria and was treated with oral eryth-

romycin (50 mg/kg/d) and prednisolone (5 mg/d). DAT was unavailable. A throat culture yielded *Corynebacterium diphtheriae*. An antibiogram was not available. The Elek test, used to detect the presence of toxigenic *C. diphtheriae* strains, was positive. By day 7 of illness, the patient was afebrile and the pseudomembrane had resolved. His condition deteriorated on day 9 with the onset of chest pain. Cardiac enzymes showed a raised creatinine kinase myocardial band of 60 U/L (reference range 5–25 U/L) and a troponin T level of 3,225.9 pg/mL (reference range <14 pg/mL). An echocardiogram showed normal left ventricular (LV) function and an ejection fraction (EF) of 65.9%. Electrocardiography (ECG) was not performed.

The patient was transferred to our hospital on day 10 with a diagnosis of diphtheria myocarditis. At arrival, he was afebrile, heart rate was 80 beats/min, blood pressure was 85/55 mm Hg, respiratory rate was 24 breaths/min, and oxygen saturation was 98% on room air. No pseudomembrane was visible. Cardiovascular and respiratory examinations were unremarkable. A full blood count revealed a mild leukocytosis of 17.02 k/UL and a neutrophil percentage of 70%. Renal and liver function and coagulation tests were within reference ranges, but troponin I was elevated (14,313.4 pg/mL [reference range <400 pg/mL]). An ECG showed sinus arrhythmia, incomplete right bundle branch block, and QTc prolongation (Figure 3). Cardiac point-of-care ultrasound (POCUS), which was performed early, revealed a mildly reduced EF of 57% and a cardiac output of 3.1 L/min. The result of a repeat throat swab culture was sterile. Because this patient had poor prognostic factors, including presence of a bull neck and cardiac complications, he was given DAT at a dose of 40,000 IU despite the late stage of the illness. We continued him on oral erythromycin.

On day 11, his blood pressure reduced slightly to 80/55 mm Hg, and his heart rate was 90 beats/min. Although the ECG showed sinus rhythm with QTc prolongation (510 ms), POCUS revealed further reduction in EF to 50% and cardiac output to 2.5L/min. We immediately started an infusion of a low dose (3 µg/kg/min) of dobutamine. Troponin I had more than doubled, to 35,705.5 pg/mL (Figure 4). On day 14, the boy became more hemodynamically unstable. We performed serial POCUS to assess the extent of myocardial impairment and guide inotropic support. LV function deteriorated substantially, to an EF of 40% (Figure 4) and cardiac output of 1.54 L/min. ECG showed sinus tachycardia and T-wave inversion (Figure 4). We increased dobutamine to 8 µg/kg/min and added noradrenaline (0.1 µg/kg/min). The need for inotropic support decreased over the next 5 days, and myocardial function improved. His troponin I level normalized on day 21.

On day 39, the patient experienced neurologic symptoms, including dysphagia, dysphonia, and loss of power and sensation in his lower limbs. He subsequently had onset of respiratory distress, requiring intubation for mechanical ventilation on day 47. He gradually recovered and was weaned off the ventilator on day 62. After a week of mobilization

and physiotherapy, he was discharged on day 71. At discharge, he still had mild lower limb weakness but was otherwise fully mobile. ECG results were unremarkable, and POCUS showed some residual impairment of LV function (EF of 53% and mild dilation of the left ventricle).

At a follow-up appointment 2 weeks later, the patient was well, had no cardiac symptoms, and was fully mobile. ECG results were unremarkable, and LV systolic function had improved to 60% (Figure 5), but the left ventricle remained mildly dilated at 4.3 cm.

Diagnosis and Clinical Features of Diphtheria

Corynebacterium spp. are gram-positive, nonmotile rods with a club-like morphology and are aerobic or facultatively anaerobic (13). The infectious agents causing diphtheria are toxigenic strains of *C. diphtheriae* and, less commonly, the closely related *C. ulcerans* and *C. pseudotuberculosis*. The World Health Organization laboratory diagnostic criteria require either isolation of *C. diphtheriae* from a clinical specimen or a ≥ 4 -fold rise in antibodies (10). The diagnosis should be confirmed by identifying 1 of the 3 species and testing for toxigenicity. The species can be identified with high sensitivity and specificity by using matrix-assisted laser desorption/ionization time-of-flight mass spectrometry. Alternatively, PCR may be used to identify the species and the presence of the *tox* gene. Toxigenicity can be confirmed with the Elek test. Diphtheria can be transmitted through respiratory droplets or direct physical contact with contagious cutaneous lesions (3).

Clinical symptoms typically begin 2–5 days after nasopharyngeal infection, and can include sore throat, malaise, cough, hoarse voice, painful swallowing, bloody nasal discharge, and drooling of saliva (14). Fever is frequently mild or absent. A gray-white membrane is characteristic, initially covering the tonsils then rapidly spreading to the uvula, soft palate, and posterior wall of the throat. In severe cases, airway obstruction can cause respiratory distress. Systemic disease occurs when diphtheria toxin disseminates in the bloodstream, leading to toxin-mediated damage to the heart, kidneys, and peripheral nerves (11). Notably, the heparin-binding epidermal growth factor-like growth factor, which is binding site of the diphtheria toxin, is expressed abundantly on the cell membranes of cardiomyocytes and neurons, enabling the toxic effects of diphtheria in these tissues (13). Neurologic disease can involve peripheral polyneuropathy and, less frequently, bulbar palsy.

Once the toxin enters the bloodstream, patients appear toxic, pale, and lethargic. Myocarditis often



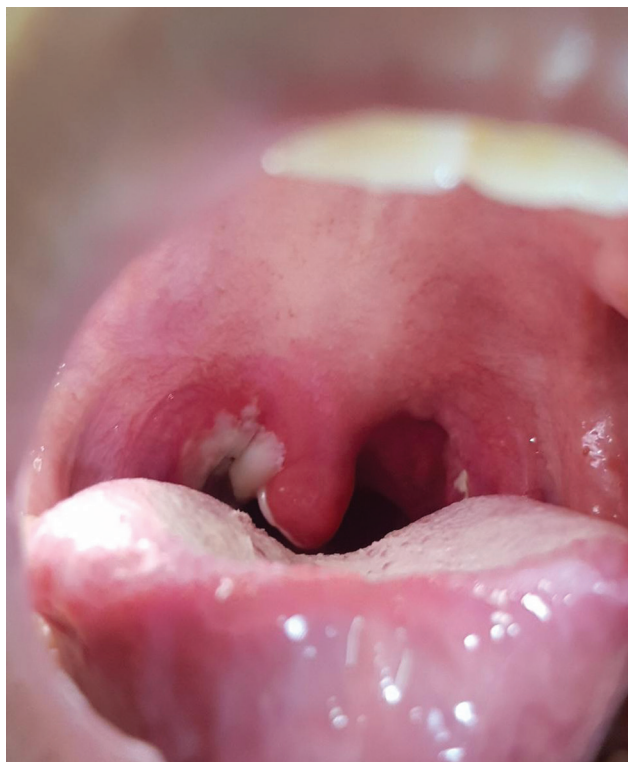

Figure 2. The thick pseudomembrane covering the oropharynx of a 7-year-old boy at admission to a local hospital before his diphtheria myocarditis was diagnosed, Vietnam, 2020.

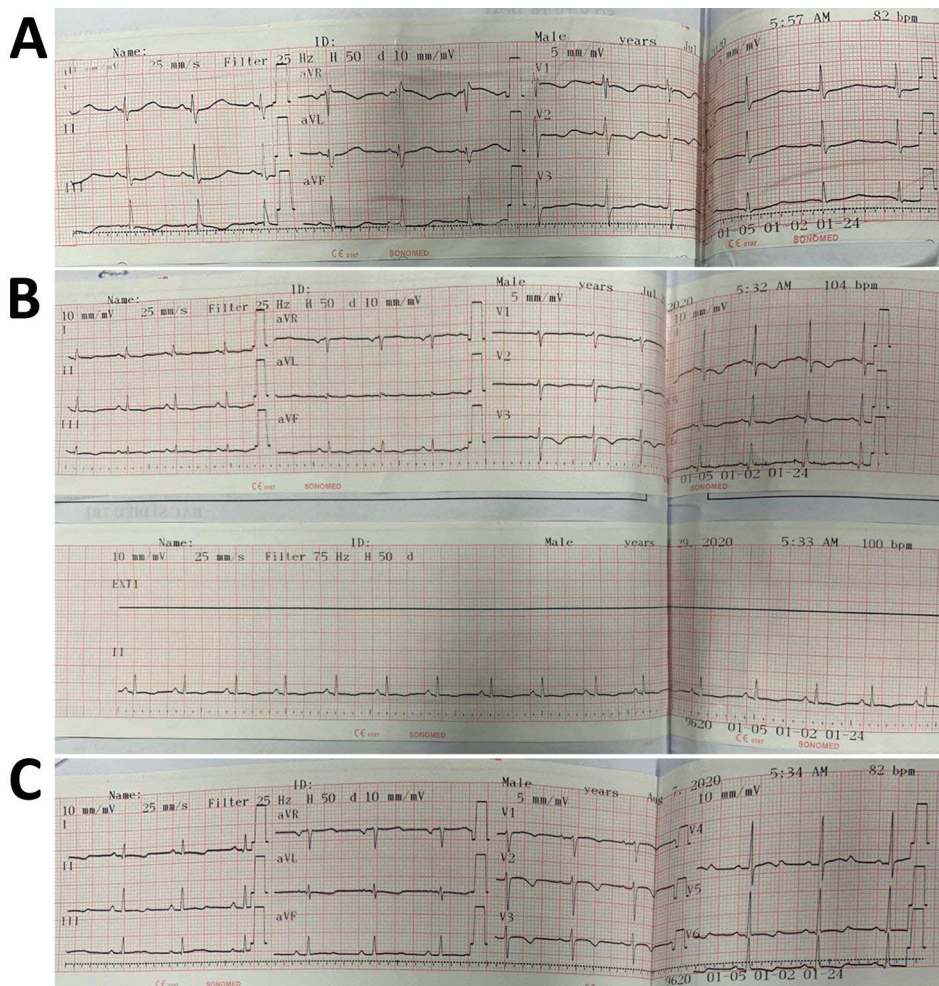

Figure 3. Results of 12-lead electrocardiograms conducted on a 7-year-old boy later diagnosed with diphtheria myocarditis, Vietnam, 2020. A) At hospital admission (day 10 of illness), electrocardiography showed an incomplete right bundle branch block (RSR) in V1–V3 with QRS duration of 92 ms, QTc prolongation (519 ms), and ST depression. B) On day 14 of illness, we observed sinus tachycardia with occasional supraventricular premature complexes and T-wave inversion. C) On day 25, we observed widespread T-wave inversion, which persisted even after clinical recovery.

manifests as life-threatening arrhythmias and can be followed by neuritis and paralysis of the limbs, soft palate, and diaphragm, which can persist for weeks to months. Other known complications include otitis media, kidney injury, liver dysfunction, and thrombocytopenia (13,15). Diphtheria's case-fatality rate ranges from 5% to 17%, but rates have improved with supportive care and DAT (13).

Managing diphtheria includes early use of DAT and antibiotics. Mortality rates increase daily with delays in DAT administration, from 4.2% if the disease is treated in the first 2 days to 24% by the fifth day of illness (12). A global shortage of DAT persists because of lower demand, resulting in former DAT manufacturers discontinuing production; the shortage is rapidly becoming a public health crisis not only in LMICs but also in high-income settings (16). Diphtheria can be treated effectively with several antibiotics, including penicillins, macrolides, oxacillin, clindamycin, rifampin, and tetracycline (11). The antibiotics of choice are erythromycin or penicillin for 14 days (15).

However, resistance to the empirical antibiotics has been reported (17,18). Patients should be isolated for ≥ 6 days after the administration of antibiotic therapy or until 2 negative cultures are obtained.

Appropriate supportive care is also important. Tracheotomy is indicated for respiratory distress because of airway obstruction. Steroids can help reduce local inflammation but do not prevent complications (19). Patients should still receive primary vaccination if unvaccinated or booster vaccinations after recovery to provide full future protection (15).

Cardiac Manifestations

Cardiac complications are common and well documented in diphtheria because of the affinity of the diphtheria toxin for cardiac myocytes and the cardiac conduction system (20). Myocarditis is caused by diphtheria toxin-induced degradation of actin filaments, leading to impaired contractile function (21). In patients who recover, damaged cardiomyocytes are eventually replaced with fibrotic tissue, which

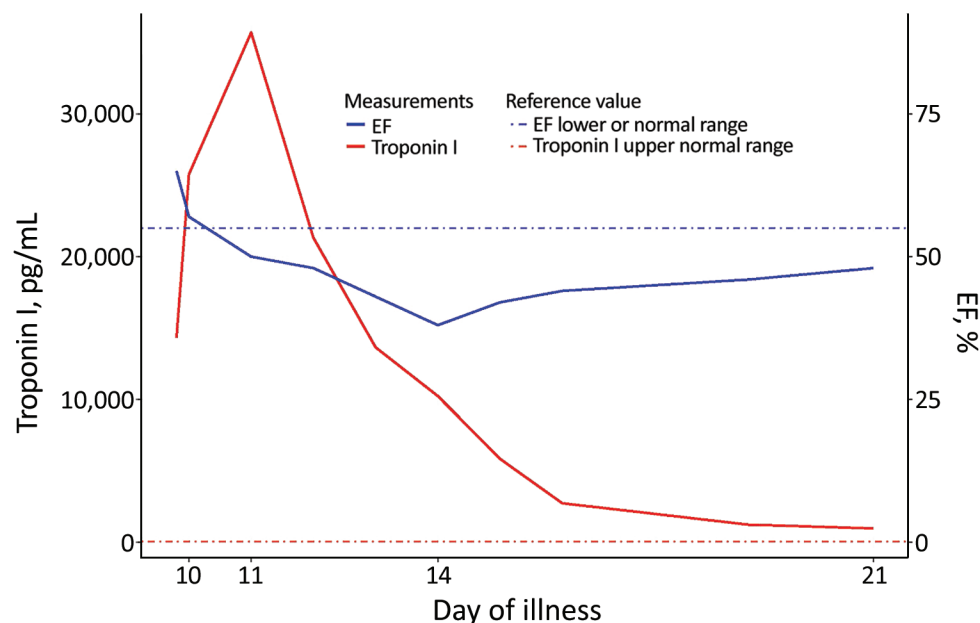

Figure 4. Temporal changes in troponin I levels and ejection fraction measurements during the acute phase of diphtheria myocarditis in a 7-year-old boy, Vietnam, 2020. EF, ejection fraction.

can lead to long-term cardiac sequelae (13). Cardiac complications can also occur in patients infected with nontoxigenic strains of *C. diphtheriae* (22,23).

Cardiac involvement in diphtheria is diverse but most commonly characterized by myocardial dysfunction and arrhythmias and, occasionally, pericarditis and endocarditis (24). The presence of a bull neck and the amount of pharyngeal pseudomembrane at admission are potential risk factors for cardiomyopathy (25).

Diphtheria myocarditis occurs in 10%–20% of respiratory diphtheria (13), although this figure is likely underestimated because cardiac screening is lacking in many endemic settings. Of note, this complication almost exclusively occurs in persons who are unvaccinated or incompletely vaccinated. Myocarditis usually manifests at the end of the second week of infection but in severe infections can manifest earlier (26). Diphtheria myocarditis once had a case-fatality rate of 60%–70% (27), but recent articles have reported a mortality rate ranging from 0% to 80% (24,25,28–40). This large discrepancy can be explained by heterogeneity of diagnostic criteria and immunization status of patients. The utility of modern diagnostic and monitoring methods, such as invasive blood pressure monitoring, continuous ECG monitoring, and point-of-care echocardiography, could also improve diagnosis and management through earlier detection of cardiac dysfunction and subclinical rhythm disturbances. Long-term sequelae in survivors of diphtheria myocarditis are rare, but sudden cardiac death can occur several months after the acute infection, suggesting persistence of a low-grade cardiomyopathy

(28–30). Ventricular ectopics at admission are predictive of poor outcomes. Tachyarrhythmias and bradyarrhythmias are common and can last well into recovery (28). We summarized the common features of diphtheria myocarditis from case series, case reports, and observational studies conducted since 1960 (Appendix Tables 2, 3).

Synthesized Findings of Diphtheria Myocarditis Derived from the Literature

Laboratory Biomarkers

Laboratory markers predictive of poor outcome in diphtheria myocarditis include leukocytosis ($>25 \times 10^9$ leukocytes/L [reference range 3.6–11.0 leukocytes]) and elevated aspartate transaminase levels (>80 U/L [reference range 8–33 U/L]) (24). Marked elevation of cardiac enzymes is also associated with fulminant cardiac failure (31). The troponin I level likely reflects myocardial damage and the severity of the disease; however, the association between troponin I and mortality rates is still unclear (32). In our patient, we observed a lag between troponin I levels and EF; as troponin levels began to gradually normalize, EF continued to deteriorate for the next 3 days. Thus, even when active myocardial damage has ceased, myocardial function recovery may take more time, demonstrating the importance of using POCUS in patient monitoring.

ECG Monitoring

ECG abnormalities in diphtheria myocarditis include atrioventricular conduction disturbances, bundle

branch block, ST depression, T-wave inversion, or some combination (25,33). Prolongation of the QT or PR intervals, sinus arrhythmia, ventricular tachycardia, and supraventricular tachycardia have also been demonstrated (25,33). Complete heart block is strongly associated with severe disease and higher mortality rates (25,33). A study recording 24-hour ECGs in severe pediatric diphtheria showed high rates of supraventricular and ventricular ectopic rhythms without evidence of heart failure (34). Furthermore, ventricular ectopics on admission were predictive of poor outcomes (28). Tachyarrhythmias and bradyarrhythmias are common and can last well into recovery (28). Left bundle branch block has been shown to be an independent predictor of long-term risk for death (35). Hence, continuous ECG monitoring, where available, should be applied to capture these changes and preempt malignant arrhythmias to improve the overall outcome in patients with severe diphtheria.

Recent advances in medical sensors and data analysis have helped with early diagnosis and close monitoring of patients with critical illness in high-income settings and, more recently, low- and middle-income settings (36). These devices hold promise for patients with neglected infections such as diphtheria because of their low cost, noninvasive nature, and potential for sharing findings electronically, thereby enabling remote monitoring in disease outbreak situations (36–38). An example of this approach is being evaluated for use in treatment of tetanus by applying machine learning techniques to analyze 24-hour ECG waveforms, detected by a novel low-cost wearable patch (37). Continuous physiologic monitoring aids in the early detection of deterioration and complications, improving the quality of care. Noninvasive and low-cost devices for continuous physiologic and ECG monitoring would thus be of huge benefit to the clinical management of diphtheria myocarditis and should be considered where available.

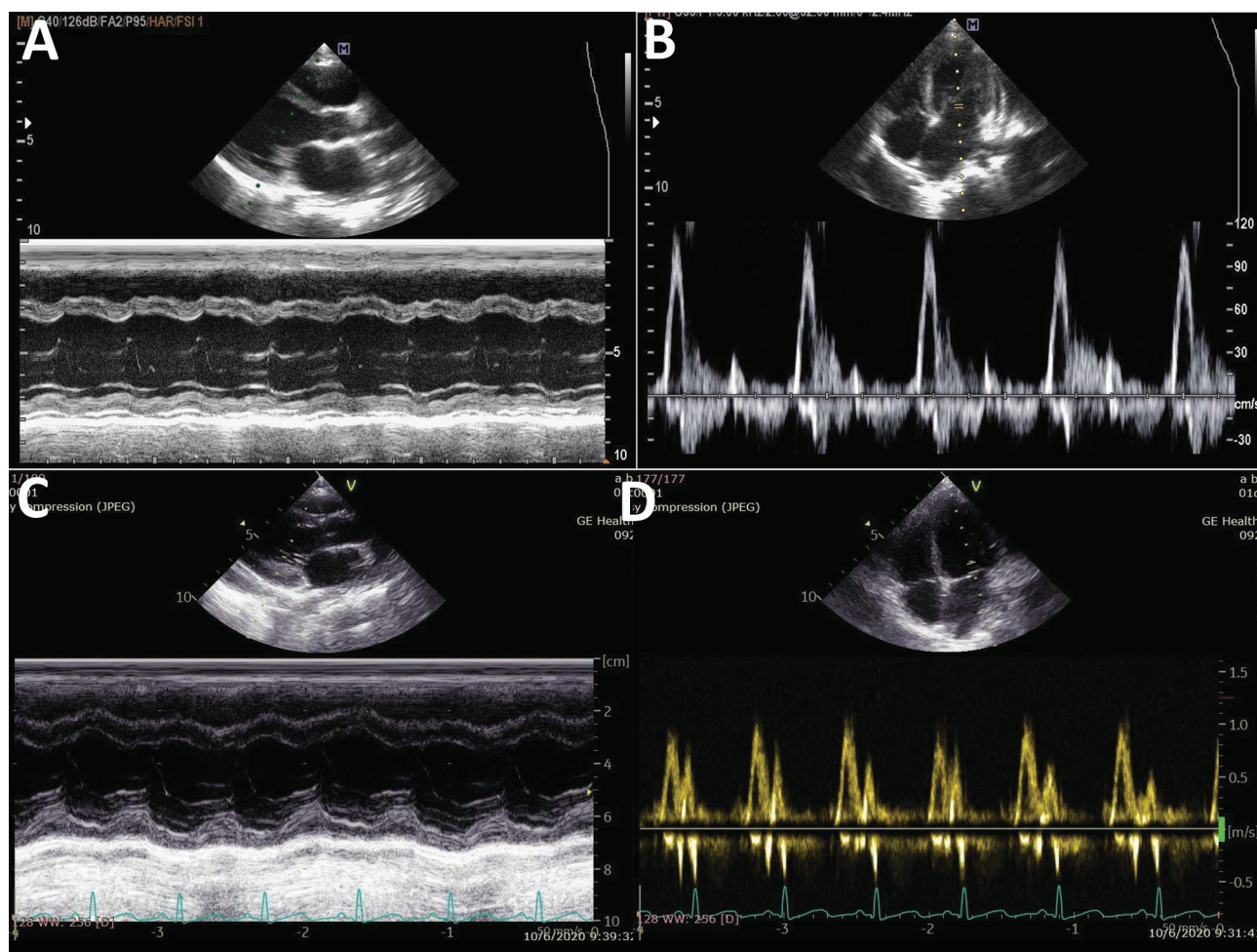

Figure 5. Serial echocardiographic recordings for 7-year-old boy later diagnosed with diphtheria myocarditis, Vietnam, 2020. On day 14 of illness, the M-mode left ventricular ejection fraction decreased to 40% (A) and the E/A ratio was >3.5 (B). At 2-week follow-up after discharge, both left ventricular systolic (C) and diastolic function (D) had recovered.

Echocardiography

Echocardiography is a useful noninvasive tool to assess cardiac function. However, until now, the use of echocardiography in the diagnosis and management of diphtheria has been limited, partly because of a lack of devices and expertise in LMICs. A large knowledge gap regarding echocardiographic findings in diphtheria myocarditis exists (32,39,40). Patients with severe diphtheria can have no clinical evidence of heart failure despite having subtle changes in cardiac function and subclinical dysrhythmias. Abnormalities on echocardiography include both systolic and diastolic dysfunction, characterized by rapid reduction in LV EF (24). Other abnormalities visualized on echocardiograms are LV dilation, LV wall thickening, pericardial effusion, and mitral and tricuspid regurgitation (24,39). Serial myocardial contractility assessment using POCUS can identify early cardiac decompensation and need for inotropic support. In the case of the patient described in this article, the use of POCUS helped attending clinicians detect early deterioration in cardiac function and guide the use of inotropes and fluid resuscitation. Thus, serial cardiac POCUS together with ECG monitoring should be applied to all patients hospitalized with diphtheria because the manifestations of diphtheria myocarditis are variable (39). Improved availability of low-cost portable echocardiograms and increasing expertise in many intensive-care units in LMICs, in addition to wearable ECG monitors, means a comprehensive cardiac assessment is now possible and should be applied to diphtheria patients to enable timely interventions and appropriate support (41).

Cardiac-Specific Treatment

Current management of diphtheria myocarditis mainly relies on supportive treatment aiming to maintain normal hemodynamic parameters. Antiarrhythmic drugs are usually reserved for sustained tachyarrhythmias. Prophylactic treatment of subclinical arrhythmias is not recommended, but further research into early administration for certain arrhythmias that are at high risk for progression or are associated with poor outcomes is warranted (28). Temporary pacemaker insertion can be used in patients with severe diphtheria myocarditis and bradyarrhythmias. The success of temporary pacing depends on the degree of damage to the conduction system and myocardial reserve. One report demonstrated improved survival outcomes of patients with diphtheria myocarditis and complete heart block (42). However, pacing did not improve outcomes in severe cases reported in Chile and Thailand (40,43).

Discussion

The findings of our literature review are well reflected in the clinical journey of this patient, whose vaccination status was unknown. He had swollen neck and extensive pseudomembrane, followed by onset of myocarditis in the second week (day 9), despite a short period of clinical stability. He did not have risk factors for myocarditis, such as leukocytosis and elevated aspartate transaminase, and only minor cardiac rhythm disturbances were present, suggesting a good prognosis. Because DAT was only available in some health facilities in Vietnam, the patient only received DAT on day 10, when he was admitted to our hospital. Whether the use of DAT at such a late time can still alter the progression of myocarditis is unclear. In the case of this patient, myocardial function continued to deteriorate after DAT was administered. We demonstrated that the use of POCUS assisted early detection of myocardial function deterioration, whereas the ECG findings were not as informative in terms of indicating cardiac dysfunction. Moreover, cardiac troponin I levels peaked and fell despite the ongoing cardiac impairment, suggesting a time lag between myocardial cellular damage and functional performance. We therefore recommend continuing close hemodynamic monitoring until myocardial functional recovery can be visualized on echocardiographic examination. Continuous monitoring using the POCUS and low-cost wearables coupled with intelligent technology is now under investigation in our hospital for treatment of other neglected diseases in Vietnam (<http://vital.oucru.org>). Positive results should encourage the extrapolation of this approach to other LMIC settings.

In conclusion, we report a severe case of diphtheria myocarditis, monitored using serial point-of-care echocardiography, enabling the timely management of the cardiac complications that ensued, which included heart failure and rhythm abnormalities. Serial point-of-care echocardiography, where available, together with serial ECGs and standard-of-care clinical monitoring, should be used in the treatment of all hospitalized patients with diphtheria myocarditis to enable timely intervention to mitigate severe and life-threatening consequences. Noninvasive wearable technology might be of benefit for detecting early signs of deterioration in diphtheria myocarditis. Outbreaks of diphtheria may become more frequent in the future because of the ongoing COVID-19 pandemic and related health service disruption but also because of increased vaccine hesitancy in many countries. The increasing availability of portable ultra-

sound and low-cost monitoring devices in Vietnam and other LMICs should now mean these methods can be used as standard of care in managing diphtheria myocarditis. Access to supplies of DAT, particularly in vulnerable settings, needs to be prioritized, and awareness of diphtheria, including its potential complications and management, should be raised for frontline health workers globally. Finally, full diphtheria vaccination provides the best protection against all complications of diphtheria.

Acknowledgments

We thank the Pediatric Intensive Care Unit staff at the Hospital for Tropical Diseases for their help and support. Written informed consent was obtained from the parents of the patient.

Author contributions: H.Q.C. and H.T.T. were the physicians managing the patient and wrote the case report and some of the review sections. H.N.T.V., T.K.H., and T.Q.P. were the physicians managing the patient and commenting on the manuscript. C.P. conducted the literature search, wrote sections of the manuscript, and read and edited the manuscript. J.C. wrote sections of the manuscript and reviewed the manuscript. S.Y. conceptualized and reviewed the manuscript. All authors reviewed, edited, and approved submission of the manuscript.

About the Author

Dr. Chanh is a research physician at Oxford University Clinical Research Unit and also holds an honorary position at the Pediatric Intensive Care Unit at the Hospital for Tropical Diseases in Ho Chi Minh City, Vietnam. His research aims to improve the quality of management and monitoring for children during an episode of critical illness in low- and middle-income countries through rigorously conducted research and innovative technologies.

References

- World Health Organization. Diphtheria reported cases. 2020 [cited 2020 Aug 15]. https://apps.who.int/immunization_monitoring/globalsummary/timeseries/tsincidediphtheria.html.
- Clarke KEN, MacNeil A, Hadler S, Scott C, Tiwari TSP, Cherian T. Global epidemiology of diphtheria, 2000–2017. *Emerg Infect Dis*. 2019;25:1834–42. <https://doi.org/10.3201/eid2510.190271>
- World Health Organization. Diphtheria vaccine: WHO position paper—August 2017. *Wkly Epidemiol Rec*. 2017;92:417–35.
- Page KR, Doocy S, Reyna Ganteaume F, Castro JS, Spiegel P, Beyrer C. Venezuela's public health crisis: a regional emergency. *Lancet*. 2019;393:1254–60. [https://doi.org/10.1016/S0140-6736\(19\)30344-7](https://doi.org/10.1016/S0140-6736(19)30344-7)
- Dureab F, Al-Sakkaf M, Ismail O, Kuunibe N, Krisam J, Müller O, et al. Diphtheria outbreak in Yemen: the impact of conflict on a fragile health system. *Confl Health*. 2019;13:19. <https://doi.org/10.1186/s13031-019-0204-2>
- Clerville J. Diphtheria outbreak, Haiti, 2014–2017: an epidemiological profile and a case fatality rate trend analysis. *Int J Infect Dis*. 2018;73:274–5. <https://doi.org/10.1016/j.ijid.2018.04.4041>
- Rahman MR, Islam K. Massive diphtheria outbreak among Rohingya refugees: lessons learnt. *J Travel Med*. 2019;26(1). <https://doi.org/10.1093/jtm/tay122>
- General Department of Preventive Medicine. Update on diphtheria and key preventive measures. 2020 [cited 2021 Jan 20]. https://vncdc.gov.vn/files/article_attachment/2020/9/2-cuc-ytdp-bai-trinh-bay-bach-hau-hoi-nghi-pcd-1992020-new.pdf
- Nguyen CTT, Grappasonni I, Scuri S, Nguyen BT, Nguyen TTT, Petrelli F. Immunization in Vietnam. *Ann Ig*. 2019;31:291–305.
- World Health Organization. WHO-recommended surveillance standard of diphtheria. 2014 [cited 2020 Aug 15]. https://www.who.int/immunization/monitoring_surveillance/burden/vpd/surveillance_type/passive/diphtheria_standards/en
- MacGregor R. *Corynebacterium diphtheriae*. In: Mandell G, Bennett J, Dolin R, editors. *Mandell, Douglas, and Bennett's principles and practice of infectious diseases*. Philadelphia: Churchill Livingstone Elsevier; 2009. p. 2687–93.
- Truelove SA, Keegan LT, Moss WJ, Chaisson LH, Macher E, Azman AS, et al. Clinical and epidemiological aspects of diphtheria: a systematic review and pooled analysis. *Clin Infect Dis*. 2020;71:89–97. <https://doi.org/10.1093/cid/ciz808>
- Sharma NC, Efstratiou A, Mokrousov I, Mutreja A, Das B, Ramamurthy T. Diphtheria. *Nat Rev Dis Primers*. 2019;5:81. <https://doi.org/10.1038/s41572-019-0131-y>
- Murphy JR. *Corynebacterium diphtheriae*. In: Baron S, editor. *Medical microbiology*. Fourth edition. Galveston (TX): University of Texas; 1996 [cited 2020 Sep 2]. <https://www.ncbi.nlm.nih.gov/books/NBK7971>
- Centers for Disease Control and Prevention. Diphtheria. In: Hamborsky J, Kroger A, Wolfe C, editors. *Epidemiology and prevention of vaccine-preventable diseases*. Washington, DC: Public Health Foundation; 2015. p. 107–17 [cited 2020 Aug 16]. <https://www.cdc.gov/vaccines/pubs/pinkbook/dip.html>
- World Health Organization. Diphtheria anti-toxin (DAT) supply issues: brief review and proposition. 2017 [cited 2020 Aug 16]. https://www.who.int/immunization/sage/meetings/2017/april/3_Diphtheria_anti_toxin.pdf
- Barraud O, Badell E, Denis F, Guiso N, Ploy M-C. Antimicrobial drug resistance in *Corynebacterium diphtheriae mitis*. *Emerg Infect Dis*. 2011;17:2078–80. <https://doi.org/10.3201/eid1711.110282>
- Floros P, Gunaratne DA, Chang A, Coman WB. A rare case of toxigenic diphtheria tonsillitis resistant to penicillin causing sepsis and death. *Australian Journal of Otolaryngology*. 2018;1:29 [cited 2020 Aug 20]. <http://www.theajo.com/article/view/4117>
- Thisyakorn U, Wongvanich J, Kumpeng V. Failure of corticosteroid therapy to prevent diphtheritic myocarditis or neuritis. *Pediatr Infect Dis*. 1984;3:126–8. <https://doi.org/10.1097/00006454-198403000-00009>
- Hadfield TL, McEvoy P, Polotsky Y, Tzinslerling VA, Yakovlev AA. The pathology of diphtheria. *J Infect Dis*. 2000;181(Suppl 1):S116–20. <https://doi.org/10.1086/315551>

21. Burch GE, Sun SC, Sohal RS, Chu KC, Colcolough HL. Diphtheritic myocarditis. A histochemical and electron microscopic study. *Am J Cardiol.* 1968;21:261-8. [https://doi.org/10.1016/0002-9149\(68\)90328-7](https://doi.org/10.1016/0002-9149(68)90328-7)
22. Kanungo R, Vijayalakshmi N, Nalini P, Bhattacharya S. Diphtheria due to non-toxigenic *Corynebacterium diphtheriae*: a report of two cases. *Indian J Med Microbiol.* 2002;20:50-2.
23. Tiley SM, Kociuba KR, Heron LG, Munro R. Infective endocarditis due to nontoxigenic *Corynebacterium diphtheriae*: report of seven cases and review. *Clin Infect Dis.* 1993;16:271-5. <https://doi.org/10.1093/clind/16.2.271>
24. Loukoushina EF, Bobko PV, Kolbasova EV, Kazakova LV, Krasnov VV, Shipova LG, et al. The clinical picture and diagnosis of diphtheritic carditis in children. *Eur J Pediatr.* 1998;157:528-33. <https://doi.org/10.1007/s004310050871>
25. Kneen R, Nguyen MD, Solomon T, Pham NG, Parry CM, Nguyen TT, et al. Clinical features and predictors of diphtheritic cardiomyopathy in Vietnamese children. *Clin Infect Dis.* 2004;39:1591-8. <https://doi.org/10.1086/425305>
26. Christie AB. Diphtheria. In: *Infectious diseases: epidemiology and clinical practice.* Volume 2. New York: Churchill Livingstone; 1987. p. 1192-205.
27. Hoyne A, Welford NT. Diphtheritic myocarditis: a review of 496 cases. *J Pediatr.* 1934;5:642-53. [https://doi.org/10.1016/S0022-3476\(34\)80043-1](https://doi.org/10.1016/S0022-3476(34)80043-1)
28. Bethell DB, Nguyen MD, Ha TL, Le TNM, Nguyen QD, Day NP, et al. Prognostic value of electrocardiographic monitoring of patients with severe diphtheria. *Clin Infect Dis.* 1995;20:1259-65. <https://doi.org/10.1093/clindis/20.5.1259>
29. Begg N. Diphtheritic myocarditis: an electrocardiographic study. *Lancet.* 1937;229:857-60. [https://doi.org/10.1016/S0140-6736\(00\)83448-0](https://doi.org/10.1016/S0140-6736(00)83448-0)
30. Kneen R, Pham NG, Solomon T, Tran TM, Nguyen TT, Tran BL, et al. Penicillin vs. erythromycin in the treatment of diphtheria. *Clin Infect Dis.* 1998;27:845-50. <https://doi.org/10.1086/514959>
31. Samdani S, Jain A, Meena V, Meena CB. Cardiac complications in diphtheria and predictors of outcomes. *Int J Pediatr Otorhinolaryngol.* 2018;104:76-8. <https://doi.org/10.1016/j.ijporl.2017.10.032>
32. Lakkireddy DR, Kondur AK, Chediak EJ, Nair CK, Khan IA. Cardiac troponin I release in non-ischemic reversible myocardial injury from acute diphtheritic myocarditis. *Int J Cardiol.* 2005;98:351-4. <https://doi.org/10.1016/j.ijcard.2003.10.062>
33. Ledbetter MK, Cannon AB II, Costa AF. The electrocardiogram in diphtheritic myocarditis. *Am Heart J.* 1964;68:599-611. [https://doi.org/10.1016/0002-8703\(64\)90268-6](https://doi.org/10.1016/0002-8703(64)90268-6)
34. Havaladar PV, Sankpal MN, Doddannavar RP. Diphtheritic myocarditis: clinical and laboratory parameters of prognosis and fatal outcome. *Ann Trop Paediatr.* 2000;20:209-15. <https://doi.org/10.1080/02724936.2000.11748136>
35. Celik T, Balta S, Ozturk C, Yildirim AO, Iyisoy A. Qrs prolongation and long-term prognosis in patients with dilated cardiomyopathy: reflections from diphtheritic myocarditis. *Int J Cardiol.* 2016;212:295. <https://doi.org/10.1016/j.ijcard.2016.03.092>
36. Ming DK, Sangkaew S, Chanh HQ, Nhat PTH, Yacoub S, Georgiou P, et al. Continuous physiological monitoring using wearable technology to inform individual management of infectious diseases, public health and outbreak responses. *Int J Infect Dis.* 2020;96:648-54. <https://doi.org/10.1016/j.ijid.2020.05.086>
37. Tadesse GA, Zhu T, Le Nguyen Thanh N, Hung NT, Duong HTH, Khanh TH, et al. Severity detection tool for patients with infectious disease. *Healthc Technol Lett.* 2020;7:45-50. <https://doi.org/10.1049/htl.2019.0030>
38. Rodriguez-Manzano J, Chia PY, Yeo TW, Holmes A, Georgiou P, Yacoub S. Improving dengue diagnostics and management through innovative technology. *Curr Infect Dis Rep.* 2018;20:25. <https://doi.org/10.1007/s11908-018-0633-x>
39. Groundstroem KW, Molnar G, Lumio J. Echocardiographic follow-up of diphtheric myocarditis. *Cardiology.* 1996;87:79-81. <https://doi.org/10.1159/000177065>
40. Washington CH, Issarangoon Na Ayuthaya S, Makonkawkeyoon K, Oberdorfer P. A 9-year-old boy with severe diphtherial infection and cardiac complications. *BMJ Case Rep.* 2014 Nov 20;2014:bcr2014206085. <https://doi.org/10.1136/bcr-2014-206085>
41. Turner HC, Van Hao N, Yacoub S, Hoang VMT, Clifton DA, Thwaites GE, et al. Achieving affordable critical care in low-income and middle-income countries. *BMJ Glob Heal.* 2019;4:e001675. <https://doi.org/10.1136/bmjgh-2019-001675>
42. Dung NM, Kneen R, Kiem N, Bethell DB, Phu NH, Solomon T, et al. Treatment of severe diphtheritic myocarditis by temporary insertion of a cardiac pacemaker. *Clin Infect Dis.* 2002;35:1425-9. <https://doi.org/10.1086/344176>
43. Stockins BA, Lanas FT, Saavedra JG, Opazo JA. Prognosis in patients with diphtheric myocarditis and brady arrhythmias: assessment of results of ventricular pacing. *Br Heart J.* 1994;72:190-1. <https://doi.org/10.1136/hrt.72.2.190>
44. Kazemi B, Tahernia AC, Zandian K. Motor nerve conduction in diphtheria and diphtheritic myocarditis. *Arch Neurol.* 1973;29:104-6. <https://doi.org/10.1001/archneur.1973.00490260048009>
45. Ismail D, Utomo U, Suharjanto S. Serum transaminase in diphtheritic myocarditis. *Paediatr Indones.* 1976;16:89-93. <https://doi.org/10.14238/pi16.3-4.1976.89-93>
46. Wahab AS, Sastroamidjojo P. A selective study of clinical diphtheric myocarditis. *Paediatr Indones.* 1973;13:24-30. <https://doi.org/10.14238/pi13.1.1973.24-30>
47. Prasodo AM, Narendra M, Joernil A, Wahjoenarso, Kaspan F. Congestive heart failure in diphtheric myocarditis. *Paediatr Indones.* 1976;16:71-80. <https://doi.org/10.14238/pi16.3-4.1976.71-80>
48. Kole AK, Roy R, Kar SS, Chanda D. Outcomes of respiratory diphtheria in a tertiary referral infectious disease hospital. *Indian J Med Sci.* 2010;64:373-7. <https://doi.org/10.4103/0019-5359.100340>
49. Celik T, Selimov N, Vekilova A, Kursaklioglu H, Iyisoy A, Kilic S, et al. Prognostic significance of electrocardiographic abnormalities in diphtheritic myocarditis after hospital discharge: a long-term follow-up study. *Ann Noninvasive Electrocardiol.* 2006;11:28-33. <https://doi.org/10.1111/j.1542-474X.2006.00062.x>
50. Choremis C, Leonidas J. Serum transaminases in diphtheritic myocarditis. Their relation to electrocardiographic findings. *Acta Paediatr (Stockh).* 1962;51:293-302. <https://doi.org/10.1111/j.1651-2227.1962.tb06544.x>

Address for correspondence: Sophie Yacoub, Oxford University Clinical Research Unit, 764 Vo Van Kiet, District 5, Ho Chi Minh City, Vietnam; email: syacoub@oucru.org

Novel Clinical Monitoring Approaches for Reemergence of Diphtheria Myocarditis, Vietnam

Appendix

Search Methods

PubMed was searched for published articles from 1 January, 1960, to 14 August 2020 by using the following terms: (“Diphtheria”[Mesh].OR “Diphtheria Toxin”[Mesh].OR “Corynebacterium diphtheriae” OR “C diphtheriae”) AND (“myocarditis” OR “Heart Block”[Mesh].OR “Arrhythmias, Cardiac”[Mesh].OR “Cardiac Conduction System Disease”[Mesh].OR “Cardiomyopathies”[Mesh].OR “Ventricular Dysfunction”[Mesh].OR “Heart Valve Diseases”[Mesh].OR “Echocardiography”[Mesh])). In addition, references from relevant articles were also searched. Articles relevant to the subject matter of the review and published in English, French, and German were included.

Appendix Table 1. List of review papers and citations

Number	Citation
1	James TN, Reynolds EWJ. Pathology of the cardiac conduction system in a case of diphtheria associated with atrial arrhythmias and heart block. <i>Circulation</i> 1963; 28:263–267.
2	Class RN, Rivera-Gallegos BT, Sáenz-Malaga G. Diphtheritic myocarditis simulating myocardial infarction. <i>Am J Cardiol</i> 1965; 16:580–584.
3	Favara BE, Franciosi RA. Diphtherial myocardiopathy. <i>Am J Cardiol</i> 1972; 30:423–426.
4	Matisonn RE, Mitha AS, Chesler E. Successful electrical pacing for complete heart block complicating diphtheritic myocarditis. <i>Br Heart J</i> 1976; 38:423–426.
5	Groundstroem KW, Molnar G, Lumio J. Echocardiographic follow-up of diphtheric myocarditis. <i>Cardiology</i> 1996; 87:79–81.
6	Perles Z, Nir A, Cohen E, Bashary A, Engelhard D. Atrioventricular block in a toxic child: do not forget diphtheria. <i>Pediatr Cardiol</i> 2000; 21:282–283.
7	Lakkireddy DR, Kondur AK, Chediak EJ, Nair CK, Khan IA. Cardiac troponin I release in non-ischemic reversible myocardial injury from acute diphtheric myocarditis. <i>Int. J. Cardiol.</i> 2005; 98:351–354.
8	Varghese MJ, Ramakrishnan S, Kothari SS, Parashar A, Juneja R, Saxena A. Complete heart block due to diphtheritic myocarditis in the present era. <i>Ann Pediatr Cardiol</i> 2013; 6:34–38. Available at: /pmc/articles/PMC3634244/?report = abstract .
9	Washington CH, na ayuthaya S, Makonkawkeyoon K, Oberdorfer P. A 9-y-old boy with severe diphtherial infection and cardiac complications. <i>BMJ Case Rep</i> 2014; 2014.
10	Skogmar S, Tham J. Severe diphtheria with neurologic and myocardial involvement in a Swedish patient: a case report. <i>BMC Infect Dis</i> 2018; 18:359.
11	Van Damme K, Peeters N, Jorens PG, et al. Fatal diphtheria myocarditis in a 3-y-old girl-related to late availability and administration of antitoxin? <i>Paediatr Int Child Health</i> 2018; 38:285–289.
12	Claman HN. Progressive myocardial damage following recovery from diphtheria. A case showing development of complete heart block. <i>Am J Cardiol</i> 1962; 9:790–794.
13	Moffat RC. Diphtheritic heart block. A case report demonstrating the progressive development of complete heart block and treatment with a pacemaker. <i>Angiology</i> 1972; 23:609–616.

Number	Citation
14	Gerlis LM, Anderson RH, Becker AE. Complete heart block as a consequence of atrionodal discontinuity. <i>Br Heart J</i> 1975; 37:345–356.
15	Choremis C, Leonidas J. Serum transaminases in diphtheritic myocarditis. Their relation to electrocardiographic findings. <i>Acta Paediatr</i> 1962; 51:293–302.
16	Ledbetter MK, Cannon AB 2nd, Costa AF. The electrocardiogram in diphtheritic myocarditis. <i>Am Heart J</i> 1964; 68:599–611.
17	Tahernia AC. Electrocardiographic abnormalities and serum transaminase levels in diphtheritic myocarditis. <i>J Pediatr</i> 1969; 75:1008–1014.
18	Wahab AS, Ismangun, Sastroamidjojo P. A selective study of clinical diphtheric myocarditis. <i>Paediatr Indones</i> 1973; 13:24–30.
19	Kazemi B, Tahernia AC, Zandian K. Motor nerve conduction in diphtheria and diphtheritic myocarditis. <i>Arch Neurol</i> 1973; 29:104–106.
20	Ismail D, Utomo, Suharjanto. Serum transaminase in diphtheritic myocarditis. <i>Paediatr Indones</i> 1976; 16:89–93.
21	Prasodo AM, Narendra M, Joernil A, Wahjoenarso, Kaspan F. Congestive heart failure in diphtheric myocarditis. <i>Paediatr Indones</i> 1976; 16:71–80.
22	Stockins BA, Lanas FT, Saavedra JG, Opazo JA. Prognosis in patients with diphtheric myocarditis and bradyarrhythmias: assessment of results of ventricular pacing. <i>Br Heart J</i> 1994; 72:190–191.
23	Bethell DB, Dung NM, Loan HT, et al. Prognostic value of electrocardiographic monitoring of patients with severe diphtheria. <i>Clin Infect Dis</i> 1995; 20:1259–1265.
24	Loukoushina EF, Bobko P V, Kolbasova E V, et al. The clinical picture and diagnosis of diphtheritic carditis in children. <i>Eur J Pediatr</i> 1998; 157:528–533.
25	Havaladar P V, Sankpal MN, Doddannavar RP. Diphtheritic myocarditis: Clinical and laboratory parameters of prognosis and fatal outcome. <i>Ann Trop Paediatr</i> 2000; 20:209–215. Available at: https://pubmed.ncbi.nlm.nih.gov/11064774/ .
26	Kneen R, Dung NM, Solomon T, et al. Clinical features and predictors of diphtheritic cardiomyopathy in Vietnamese children. <i>Clin Infect Dis</i> 2004; 39:1591–1598. Available at: https://academic.oup.com/cid/article-lookup/doi/10.1086/425305 .
27	Kole A, Roy R, Kar S. Cardiac involvement in diphtheria: Study from a tertiary referral infectious disease hospital YR - 2012/7/1. <i>Ann Trop Med Public Heal</i> 2012; 5:302–306.
28	Samdani S, Jain A, Meena V, Meena CB. Cardiac complications in diphtheria and predictors of outcomes. <i>Int J Pediatr Otorhinolaryngol</i> 2018; 104:76–78.
29	Thisyakorn U, Wongvanich J, Kumpeng V. Failure of corticosteroid therapy to prevent diphtheritic myocarditis or neuritis. <i>Pediatr Infect Dis</i> 1984; 3:126–128.
30	Ramos AC, Elias PR, Barrucand L, Da Silva JA. The protective effect of carnitine in human diphtheric myocarditis. <i>Pediatr Res</i> 1984; 18:815–819.
31	Dung NM, Kneen R, Kiem N, et al. Treatment of severe diphtheritic myocarditis by temporary insertion of a cardiac pacemaker. <i>Clin Infect Dis</i> 2002; 35:1425–1429.
32	Celik T, Selimov N, Vekilova A, et al. Prognostic significance of electrocardiographic abnormalities in diphtheritic myocarditis after hospital discharge: a long-term follow-up study. <i>Ann Noninvasive Electrocardiol</i> 2006; 11:28–33.

Appendix Table 2. Summary of reported cases with diphtheria myocarditis since 1960

Reference	Year	Country of disease origin	Case reported	Immunization status	Microbiology	Cardiac features	Treatment	Outcome
Acute phase								
James and Reynolds	1963	United States	1 (2.5/F)	NA	<i>C. diphtheriae mitis</i>	Progressive major conduction disturbances; atrial flutter, atrial fibrillation. ECG: right bundle branch block, 2:1 AV block. Histopathology: generalized myocarditis with vacuolization degeneration of fibers in conduction tissues	DAT, Penicillin, Tracheotomy, Digoxin	Died
Class et al.	1965	Peru	1 (13/M)	NA	<i>C. diphtheriae</i>	No clinical symptoms of myocarditis. ECG: right bundle branch block, ST elevation, and QS complexes in V1–3 lead. AST: 50 IU/L	DAT, Penicillin	Survived
Favara and Franciosi	1972	United States	1 (7/M)	No	Toxigenic <i>C. diphtheriae</i>	Progressive severe arrhythmias. ECG: 2:1 AV block	No DAT, Penicillin, Digoxin	Died
Matisonn et al.	1976	South Africa	1 (8/M)	NA	Negative for <i>C. diphtheriae</i>	Bradycardia and hypotension. ECG: 2 nd degree AV block, complete LBBB. Left anterior hemiblock and anterior myocardial damage with widening QRS complexes	DAT, Penicillin, Tracheostomy, Mechanical ventilation, Isoprenaline, Temporary pacemaker	Survived
Groundstroem et al.	1996	Russia	1 (43/M)	NA	<i>C. diphtheriae</i>	No clinical signs of myocarditis. ECG: QT prolongation, ST elevation and T wave inversion. Echo: Hypokinesia LV anterior wall with normal contraction, new diastolic dysfunction. Normal cardiac function at 5-mo follow-up. CK: 1281 U/L	No DAT, Erythromycin	Survived
Perles et al.	2000	Israel	1 (4.5/F)	No	<i>C. diphtheriae</i>	Progressive severe arrhythmias: severe bradycardia, ventricular tachycardia, leading to cardiogenic shock. ECG: Complete AV block. Normal echocardiogram at admission. CK: 94 U/L	No DAT, Erythromycin, Penicillin, Gentamicin, Lidocaine, Temporary pacemaker, Vasopressors, Platelet transfusion	Died
Lakkireddy et al.	2005	United States	1 (20/F)	NA	Negative for <i>C. diphtheriae</i> but Positive PCR for diphtheria toxin	Tachycardia with summation gallop. ECG: sinus tachycardia with non-specific ST-T wave changes. Echo: Impaired LV systolic function with LVEF of 10%. Normal cardiac function at 6-mo follow-up. Troponin I: 48.5 ng/ml	DAT, Ampicillin, Tracheostomy, Digoxin, Furosemide, ACE inhibitor	Survived
Varghese et al.	2013	India	6 cases	3 no, 2 partial, 1 unknown	2/6 with positive for <i>C. diphtheriae</i>	Bradycardia and cardiogenic shock (3/6). ECG: Complete heart block, left bundle branch block. Echo: Global hypokinesia, LV systolic dysfunction (EF: 15%–50%), mitral regurgitation and tricuspid regurgitation, pericardial effusion	DAT (3/6), Erythromycin, Penicillin, Inotropes, Temporary pacemaker	3 died (all unimmunized), 3 survived (1 with persistent CHB)

Reference	Year	Country of disease origin	Case reported	Immunization status	Microbiology	Cardiac features	Treatment	Outcome
Washington et al.	2014	Thailand	1 (9/M)	No	<i>C. diphtheriae</i> ; Positive Elek test	Progressive cardiac arrhythmias. ECG abnormalities: ectopic atrial rhythm, incomplete RBBB, progressing to 3rd degree AV block, LBBB. Echo: Severe myocardial dysfunction function (EF = 8%), tricuspid regurgitation, pericardial effusion. CK-MB: 7.6 ng/ml, Troponin T = 74 ng/ml, Pro-BNP: 1236 ng/L	DAT, Penicillin, Cefotaxime, Milrinone Temporary pacemaker, Methylprednisolone, IVIG	Died
Skogmar et al.	2018	Sri Lanka	1 (55/M)	Unknown	<i>C. diphtheriae non-gravis</i>	No clinical symptoms of myocarditis ECG: T-wave inversion and ventricular tachycardia	No DAT, Cefotaxime, Erythromycin, Tracheostomy, Mechanical ventilation	Survived
Van Damme et al.	2018	Belgium	1 (3/F)	Partial	<i>C. diphtheriae</i>	Progressive conduction disturbances. ECG: 3rd degree AV block. Echo: maintained LV systolic function (EF = 60%), mitral regurgitation 2/4, tricuspid regurgitation 3/4, hyper-echogenic myocardium	DAT, Amoxicillin, Clindamycin, Isoprenaline, Inotropes, Temporary pacemaker	Died
Chronic phase								
Claman	1962	Germany	1 (36/F)	NA	NA	Acute diphtheria at age 24 y, with myocarditis and bundle branch block noted on ECG. She developed progressive congestive heart failure over 7 y of follow-up with complete AV block in ECG	Low sodium diet, Diuretics, Digoxin	Survived
Moffat	1972	Germany	1 (46/M)	NA	NA	Pharyngeal diphtheria with cardiac and neurologic complications at the age of 20 y. Bradycardia on ECG during acute illness. 25 y after the acute illness, he developed syncopal episodes and a progressive complete heart block requiring the insertion of permanent cardiac pacemaker.	Cardiac pacemaker, Lidocaine	Survived
Gerlis et al.	1975	United Kingdom	1 (39/F)	NA	NA	Acute diphtheria at the age of 2 y with myocarditis and heart block on ECG as well as neurologic complications. At the age of 15 y, she developed signs of heart failure and complete heart block on ECG. Sudden cardiac death at the age of 32 y.	Periodic follow-up, No treatment	Died

ACE inhibitor: angiotensin-converting-enzymes inhibitor; AST: aspartate aminotransferase; CHB: complete heart block; CK: creatinine kinase; CK-MB: creatinine kinase – myocardial band; DAT: diphtheria antitoxin; ECG: Electrocardiogram, F: Female; IVIG: intravenous immunoglobulin; LBBB: left bundle branch block; LVEF: left ventricular ejection fraction; M: Male; NA: not applicable; Pro-BNP: pro-B type natriuretic peptide; RBBB: right bundle branch block.

Appendix Table 3. Summary of clinical studies of diphtheria myocarditis since 1960

Reference	Year	Country of disease origin	Diphtheria myocarditis cases*	Mortality rate % (deaths/ total)	Main findings	Comments
Choremis et al.	1962	Greece	19 (acute phase) 10 (chronic)	31.5 (6/19)	An increase in AST and ALT levels occurred along with the onset of ECG changes in diphtheria myocarditis. AST levels were higher and increased more consistently than ALT levels	Study of 49 children with diphtheria in 1961 admitted to a local hospital aiming to find prognostic factors
Ledbetter et al.	1964	United States	47	31.9 (15/47)	Patients with prolonged PR interval and primary T-wave changes had good prognosis, those with intraventricular block and complete bundle branch block and complete A-V block had poor prognosis. Pathological findings included -Extensive myocardial disease, hemorrhage and interstitial edema of myocardium in patients who experienced major conduction disturbances and died early.	Study of 229 children with diphtheria between 1954–1960 admitted to a local hospital aiming to find prognostic factors and relate ECG changes with clinical and pathologic findings.
Tahernia	1969	Iran	21	47.6 (10/21)	AST and ALT levels had good correlation with the severity of ECG abnormalities in patients with diphtheria myocarditis, and the degree of ECG abnormalities correlated well with the clinical status. Serial transaminase measurements and ECGs could be used as diagnostic and prognostic factors	Study of 46 children with diphtheria between 1964–1967 admitted to a local hospital aiming to find prognostic factors.
Wahab et al.	1973	Indonesia	47	0 (0/47)	The selected cases, had higher socio-economic status and had subclinical myocarditis with very mild ECG abnormalities changes, such as sinus tachycardia, PR prolongation, ST depression with or without T wave changes.	Study of 92 children with diphtheria during 1970–1971 admitted to a local hospital aiming to explore the prognosis of patients with diphtheria myocarditis.
Kazemi et al.	1973	Iran	11	Not given	All diphtheria patients had delayed conduction velocity of median, ulnar, and common peroneal nerves. More profound delays in conduction velocities were seen in those with cardiac involvement.	Study of 30 children with diphtheria between 1969–1971 admitted to 2 hospitals aiming to explore the peripheral nerve conduction in diphtheria
Ismail et al.	1976	Indonesia	34	17.6 (6/34)	Good correlation between AST levels and the severity of ECG abnormalities in diphtheria patients.	Study of 91 children with diphtheria between 1973–1974 admitted to a single hospital aiming to find prognostic factors.
Prasodo et al.	1976	Indonesia	331	27.4 (92/331)	Congestive heart failure, characterized by hepatic enlargement +- epigastric pain, and dyspnea, noted in 50% of patients with severe ECG changes including AV block, RBBB and LBBB and only in 5% of those with ST depression or T-wave changes. Digitalis treatment did not improve fatal outcome in patients with congestive heart failure.	Study of 331 diphtheria patients with abnormal ECGs from 1969–1974 admitted to a single hospital, aiming to evaluate incidence, characteristics and outcome of heart failure in diphtheria myocarditis
Stockins et al.	1994	Chile	46	45.8 (11/24 bradyarrhythmias)	Intraventricular conduction, and 3 rd degree AV block were markers of severe myocardial damage and patients with carried a poor prognosis. Those with sinus bradycardia and AV dissociation had a better prognosis. Ventricular pacing did not improve survival in cases with 3rd degree AV block.	Study of 167 diphtheria patients between 1976–1986 admitted to a hospital to evaluate the prognosis of brady arrhythmias and assess the results of ventricular pacing in those with 3rd degree AV block
Bethell et al.	1995	Vietnam	15	33.3 (5/15)	All patients with severe diphtheria had subclinical ECG abnormalities, particularly high rates of supraventricular and ventricular ectopy, on 24-h recordings during hospitalization and were observed until discharge. The number of ventricular ectopics at the time of presentation was associated with fatal outcome (>2 VE at admission predicted fatal outcome with 100% sensitivity and 100% specificity)	Study of 15 patients with severe diphtheria between 1991–1992 admitted to intensive care in 1 hospital
Loukoushkin a et al.	1998	Russia	64	14.1 (9/64)	Rapid development of cardiac failure with a variety of conduction disturbances seen in ECG. Echocardiograms	Study of 122 children with diphtheria between 1992–1996, admitted to one

Reference	Year	Country of disease origin	Diphtheria myocarditis cases*	Mortality rate % (deaths/ total)	Main findings	Comments
					showed LV dilatation, depressed LV function. Hypermyoglobinaemia (>2000 ng/ml) and an increased LDH1/LDH2 (>1) ratio were prognostic markers for the development of myocarditis and poor prognosis.	hospital, aiming to describe diphtheria myocarditis
Havaldar et al.	2000	India	16	50 (8/16)	Fatal outcome was associated with extension of membrane formation to two or more sites, total leukocyte counts of >25,000 cells/mm ³ and AST levels of >80 IU/L	Study of 97 children with diphtheria between 1989–1995 admitted to a hospital aiming to investigate predictors of mortality.
Kneen et al.	2004	Vietnam	32	37.5 (12/32)	13 patients had myocarditis at admission, and 19 developed myocarditis during the admission. The combination of pseudomembrane score of >2 and bull neck could predict the development of diphtheria cardiomyopathy. 24-h ECG recordings on admission can improve the prediction of diphtheria cardiomyopathy. Fatal outcome was best predicted by the combination of myocarditis on admission, a pseudomembrane score of >2, elevated AST level (>47 IU/L).	Study of 154 children with diphtheria between 1995–1996 admitted to a hospital investigating diagnostic and prognostic factors
Kole et al.	2012	India	70	2.6 (2/70)	ECG changes were often subclinical and included T-wave inversion in sinus tachycardia, ST segment depression, AV block, right bundle branch block, multiple atrial ectopics, and sinus bradycardia. AST levels were elevated consistently in patients with features of cardiac failure.	Study of 100 diphtheria cases between 2010–2011 admitted to a hospital aiming to describe diphtheria myocarditis
Samdani et al.	2018	India	60	25 (15/60)	ECG changes included sinus tachycardia, T-wave inversion, ST segment depression, RBBB and multiple atrial ectopics. CK-MB level more than >4.3 ng/ml, myoglobin levels of more than 107 ng/ml, and Troponin T >0.4ng/ml were associated mortality	Study of 158 diphtheria patients admitted to a hospital over 3 y aiming to find predictors of outcomes
Thisyakorn et al.	1984	Thailand	17	Not given	31 patients were randomly assigned to take oral prednisolone (2mg/kg/day) for 2 weeks, 35 did not receive any intervention. No significant difference in frequency of ECG changes and neuritis between the two groups. Steroid therapy had no beneficial effect in the prevention or treatment of diphtheria myocarditis and neuritis	A randomized trial of 66 patients with confirmed diphtheria between 1980–1982 investigating the efficacy of corticosteroid therapy on preventing myocarditis and neuritis.
Ramos et al.	1984	Brazil	111	Not given	73 were treated with carnitine supplement (100mg/kg/day) for 4 d, 59 received standard of care. Patients given Carnitine therapy had a decreased incidence of heart failure (p = 0.0475), of pacemaker implants (p = 0.0256), and mortality (p = 0.013).	A randomized trial of 132 diphtheria patients over 1 y, admitted to a hospital investigating the effect of carnitine therapy in diphtheria myocarditis
Dung et al.	2002	Vietnam	32	78.1 (25/32)	Insertion of temporary cardiac pacemaker was associated with 74% reduction in mortality of children and adolescents with diphtheria myocarditis and severe conduction defects. The need for inotropic support after pacemaker insertion was a poor prognostic sign. Echocardiographic abnormalities were dyskinesia of the intraventricular septum, dilated left ventricle, reduced ejection fraction, reduced cardiac index.	Study of 32 children and adolescents with diphtheria myocarditis and severe conduction abnormalities admitted to PICU treated with pacemaker insertion between 1992–1995 to investigate outcomes in this population
Celik et al.	2006	Turkey	32	26-mo mortality 37.5 (12/32)	32 patients were followed up for an average of 16.3 mo (10.3 – 26.8) after hospital discharge. Those with LBBB and T-wave inversion at hospital discharge had lower survival rates that	Long term follow-up study of 32 patients with diphtheria myocarditis between 1991–1996 investigating long-term cardiac

Reference	Year	Country of disease origin	Diphtheria myocarditis cases*	Mortality rate % (deaths/ total)	Main findings	Comments
					those without ECG changes. Left bundle branch block was an independent predictor of long-term mortality.	mortality and prognostic value of ECG after hospital discharge
ALT: alanine aminotransferase; AST: aspartate aminotransferase; AV: atrioventricular; CK-MB: creatinine kinase-myocardial band; ECG: electrocardiogram; LBBB: left bundle branch block; LDH: lactate dehydrogenase; RBBB: right bundle branch block. *The diagnostic criteria of diphtheria myocarditis are varying among the included studies.						