Babesia crassa-Like Human Infection Indicating Need for Adapted PCR Diagnosis of Babesiosis, France

Cécile Doderer-Lang, Denis Filisetti, Julie Badin, Charles Delale, Victoria Clavier, Julie Brunet, Chloé Gommenginger, Ahmed Abou-Bacar, Alexander W. Pfaff

Human babesiosis in Europe is caused by multiple zoonotic species. We describe a case in a splenectomized patient, in which a routine *Babesia divergens* PCR result was negative. A universal *Babesia* spp. PCR yielded a positive result and enabled classification of the parasite into the less-described *Babesia crassa*–like complex.

Dabesiosis is a widely distributed, tickborne, zoo-Dnotic, parasitic disease caused by different species of the apicomplexan genus Babesia and occasionally involving human infections (1). In its vertebrate host, the parasite undergoes repeated erythrocytic cycles. Clinical manifestations in humans vary widely, ranging from asymptomatic infections to rapidly evolving and sometimes fatal infections. In Europe, symptomatic human cases are infrequently observed and occur mostly in asplenic patients, where infections can rapidly become life-threatening. The most known species in Europe are *Babesia divergens* and *B. vena*torum, which are naturally found in cattle and deer (2). In contrast, infections in the United States are predominantly attributed to the rodent parasite species B. microti in the Northeast and Midwest and to B. duncani on the Pacific Coast and are more frequently described in human cases (3). These cases are normally mild to moderate in immunocompetent persons but can be fatal in asplenic patients.

Author affiliations: Université de Strasbourg UR 7292, France (C. Doderer-Lang, D. Filisetti, J. Brunet, A. Abou-Bacar, A.W. Pfaff); Hôpitaux Universitaires de Strasbourg, Strasbourg (D. Filisetti, J. Brunet, C. Gommenginger, A. Abou-Bacar, A.W. Pfaff); Centre Hospitalier de Blois, Blois, France (J. Badin, C. Delale, V. Clavier)

DOI: https://doi.org/10.3201/eid2802.211596

Reports of *B. microti* in ticks (4) and humans in Germany and Poland (5,6) and B. divergens in the United States (7) cast doubt on the reliability of these clear-cut geographic patterns. In addition, numerous zoonotic species exist and are occasionally described in human cases (8). Given the life-threatening potential of *Babesia* infections, rapid and reliable diagnostic methods are needed. Results of serologic testing are often negative during the acute phase. Moreover, sensitivity and specificity are, especially for nonclassical species, not yet well described. Direct parasite detection is therefore preferable. PCR tests are performed in some specialized laboratories. However, they are usually designed to detect the major species, notably B. divergens and B. microti. We present a case study that demonstrates the need to develop a consensus for a general molecular means of detecting Babesia.

The Case Report

This case report was approved by the Ethics Committee of Medical Faculty and University Hospital of Strasbourg, France. A 61-year-old man from western France visited the emergency department of a general hospital for elevated fever, dyspnea, and jaundice. The patient had undergone gastric cancer-related gastrectomy and splenectomy 30 years before. He lived in an isolated woodland environment and raised goats. At initial examination, the only clinical abnormality was oliguria with dark urine. A blood test revealed acute renal failure (creatinine 5.6 mg/dL [reference range 0.7–1.3 mg/ dL]), anemia (Hb 112 g/L [reference range 130-170 g/L]), and thrombocytopenia (18,000 platelets/ μ L [reference range 150,000–450,000 platelets/µL]) with hyperbilirubinemia (bilirubin 10.9 mg/dL [reference range <1.2 mg/dL]).

That night, the patient experienced septic shock and was transferred to an intensive-care unit (ICU). Upon arrival, the patient received fluid challenge associated with vasopressor treatment and broadspectrum antibiotics (ceftriaxone, metronidazole, and amikacin) for a suspected urinary or biliary infection. A new cellular and biochemical blood examination gave no result because of hemolysis. Twelve hours after ICU admission, the blood sample was again hemolyzed. Microscopic analysis of a blood smear showed intracellular and extracellular parasites suggestive of Babesia, demonstrating parasitemia of 14%. A combination treatment with quinine (8 mg/kg/8)h) and dalacine (600 mg/8 h) was started. Antibiotic therapy by ceftriaxone was continued for confirmed urinary sepsis with Escherichia coli bacteremia.

On day 2 after admission, the patient was anuric, and renal replacement therapy was started. On day 4, the patient was put on mechanical ventilation because of septic cardiac failure-induced respiratory failure. That day, a tick was found on the patient. The species remained unknown because the tick was not sent to a laboratory. Lyme serologic testing was requested and returned positive results, so ceftriaxone was administered for 3 weeks and quinine/dalacine for 10 days, yielding a negative parasitemia at the end of treatment. The patient slowly recovered; mechanical ventilation and catecholamines were stopped on day 7, dialysis on day 25. He left the ICU on day 34 and left the hospital on day 70 after regaining normal renal function; he returned home after readaptation on day 117.

Microscopic examination (Figure 1; Appendix Figure, https://wwwnc.cdc.gov/EID/article/28/2/21-1596-App1.pdf) showed characteristics typically

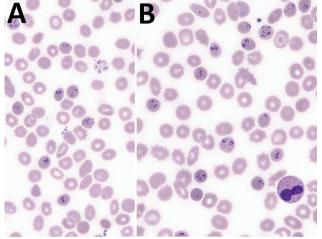

Figure 1. Two representative microscopic fields (original magnification \times 1,000) of a May–Grünwald–Giemsa stained blood smear, showing different forms of *Babesia* trophozoites, from a 61-year-old man from western France.

described for *Babesia* trophozoites, including extracellular parasites, abundant binary fission, and absence of schizonts. The observed forms were highly pleomorphic. We observed piriform parasites, resembling *B. divergens*, as well as more round forms, as shown in the original description of *B. crassa* (9), but the round forms were not as abundant as usually described. We also observed voluminous forms resembling bandform trophozoites of *Plasmodium malariae*. Although 4 parasites in 1 erythrocyte were frequently observed, the tetrad (Maltese Cross) form, typical for *B. divergens*, was never seen.

We performed our routine PCR tests for *B. diver*gens and B microti, using LightCycler FastStart DNA Master HybProbe (Roche, https://www.roche.fr) (Appendix). Unexpectedly, both PCRs came back negative. We then applied a universal Babesia spp. PCR, targeting a consensus sequence of the internal transcribed spacer 1 gene of the 18S RNA, as previously reported (10) (Appendix). Visual inspection of the agarose gel showed a PCR fragment of ≈480 bp. The PCR product was purified and sequenced on both strands by Eurofins Genomics (https://www.eurofins.com). We identified the consensus sequence (GenBank accession no. MW504968) as Babesia spp. by using BLAST (http:// blast.ncbi.nlm.nih.gov/Blast.cgi). We conducted phylogenetic and molecular evolutionary analyses by using MEGA X 10.1.8 (https://www.megasoftware. net) (11). We constructed a phylogenetic tree with corresponding sequences of the Babesia genus obtained from GenBank by using the neighbor-joining method with Kimura 2-parameter distances and using Theileria spp. as the outgroup (Figure 2). Our sequence aligned with the B. crassa complex and specifically with a B. crassa-like sequence from Slovenia (GenBank accession no. MK240324) with 99.11% identity.

Conclusions

Recent serologic and clinical studies suggest that human babesiosis infections are more frequent than expected, especially in Europe, but symptoms are often not recognized as babesiosis (12). Microscopic identification of *Babesia* is easily possible in a casepatient with high parasitemia, as in the case we describe. However, in the early phase of infection or in immunocompetent patients, parasitemia often is too low to be detected by routine examination, especially outside specialized laboratories. Therefore, PCR is crucial for reliable diagnosis. The negative result we obtained using our routine PCRs, despite substantial parasitemia, demonstrates once more that unexpected species can be found in human samples and underscores the need to use universal *Babesia* prim-

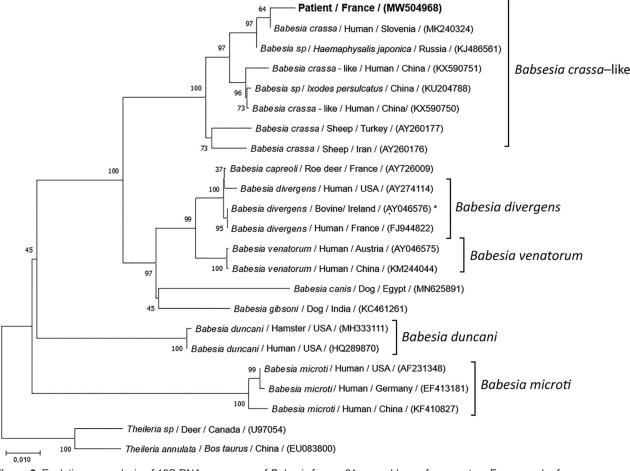

Figure 2. Evolutionary analysis of 18S RNA sequences of *Babesia* from a 61-year-old man from western France and reference sequences. Neighbor-joining tree of 1,000 bootstrap pseudoreplicates with Kimura 2-parameter distances of internal transcribed spacer 1 gene from 18S RNA sequences of the Babesia genus (MEGA X 10.1.8, https://www.megasoftware.net). Bootstrap proportions >50% are indicated. This phylogenetic tree illustrates the relationship between the species infecting this patient (GenBank accession no. MW504968) and the 20 different species of *Babesia* obtained from GenBank. Species, host, origin, and accession number are indicated. *Theileria* spp. was used as outgroup. Scale bar represents 1% of divergence. Asterisk indicates in vitro culture.

ers and sequencing of amplicons in positive samples, such as the PCR we used to successfully detect the parasites (10). Sequencing identified the isolate as being close to B. crassa, which was originally described in sheep in Iran (9) and was later phylogenetically characterized (13). Human infections with B. crassa-like parasites, all with mild to moderate clinical symptoms, have been described in China, along with numerous isolations from ticks and sheep (14), and from an asplenic patient in Slovenia (15), demonstrating the wide geographic distribution of these parasites. Our case proves its presence in France, again in a splenectomized patient, which is probably just the visible part of a wider unnoticed presence in Europe. Detailed microscopic and genetic analysis of more isolates would be useful to better characterize this poorly described complex. Cases of *B. crassa*-like

infection can be expected in wildlife throughout the palearctic region and sporadically in humans, especially immunocompromised persons.

In summary, we demonstrate that *Babesia* infections in Europe and elsewhere might implicate species not yet been described in humans, which could lead to false-negative PCR results and delayed treatment of patients at high risk. All facilities performing *Babesia* diagnostic tests should be aware of this possibility and make sure that PCRs are adapted accordingly.

About the Author

Ms. Doderer-Lang is a scientist at the Institute of Parasitology and Tropical Pathology in Strasbourg, France. She works on the epidemiology and design of novel diagnostic tools for malaria, toxoplasmosis, and emerging parasitoses, such as babesiosis and intestinal parasitoses.

DISPATCHES

References

- Vannier E, Krause PJ. Human babesiosis. N Engl J Med. 2012;366:2397–407. https://doi.org/10.1056/ NEJMra1202018
- 2. Krause PJ. Human babesiosis. Int J Parasitol. 2019;49:165–74. https://doi.org/10.1016/j.ijpara.2018.11.007
- Gray EB, Herwaldt BL. Babesiosis surveillance United States, 2011–2015. MMWR Surveill Summ. 2019;68:1–11. https://doi.org/10.15585/mmwr.ss6806a1
- Eshoo MW, Crowder CD, Carolan HE, Rounds MA, Ecker DJ, Haag H, et al. Broad-range survey of tick-borne pathogens in southern Germany reveals a high prevalence of *Babesia microti* and a diversity of other tick-borne pathogens. Vector Borne Zoonotic Dis. 2014;14:584–91. https://doi.org/ 10.1089/vbz.2013.1498
- Hildebrandt A, Hunfeld K-P, Baier M, Krumbholz A, Sachse S, Lorenzen T, et al. First confirmed autochthonous case of human *Babesia microti* infection in Europe. Eur J Clin Microbiol Infect Dis. 2007;26:595–601. https://doi.org/ 10.1007/s10096-007-0333-1
- Moniuszko-Malinowska A, Swiecicka I, Dunaj J, Zajkowska J, Czupryna P, Zambrowski G, et al. Infection with *Babesia microti* in humans with non-specific symptoms in north east Poland. Infect Dis (Lond). 2016;48:537–43. https://doi.org/10.3109/23744235.2016.1164339
- Beattie JF, Michelson ML, Holman PJ. Acute babesiosis caused by *Babesia divergens* in a resident of Kentucky. N Engl J Med. 2002;347:697–8. https://doi.org/10.1056/ NEJM200208293470921
- Schnittger L, Rodriguez AE, Florin-Christensen M, Morrison DA. *Babesia*: a world emerging. Infect Genet Evol. 2012;12:1788–809. https://doi.org/10.1016/j.meegid. 2012.07.004
- Hashemi-Fesharki R, Uilenberg G. Babesia crassa n. sp. (Sporozoa, Babesiidae) of domestic sheep in Iran. Vet Q. 1981;3:1–8. https://doi.org/10.1080/01652176. 1981.9693787
- Casati S, Sager H, Gern L, Piffaretti J-C. Presence of potentially pathogenic *Babesia* sp. for human in *Ixodes ricinus* in Switzerland. Ann Agric Environ Med. 2006;13:65–70.
- Kumar S, Stecher G, Li M, Knyaz C, Tamura K. MEGA X: Molecular Evolutionary Genetics Analysis across computing platforms. Mol Biol Evol. 2018;35:1547–9. https://doi.org/10.1093/molbev/msy096
- Paleau A, Candolfi E, Souply L, De Briel D, Delarbre JM, Lipsker D, et al. Human babesiosis in Alsace. Med Mal Infect. 2020;50:486–91. https://doi.org/10.1016/ j.medmal.2019.08.007
- Schnittger L, Yin H, Gubbels MJ, Beyer D, Niemann S, Jongejan F, et al. Phylogeny of sheep and goat *Theileria* and *Babesia* parasites. Parasitol Res. 2003;91:398–406. https://doi.org/10.1007/s00436-003-0979-2
- Jia N, Zheng Y-C, Jiang J-F, Jiang R-R, Jiang B-G, Wei R, et al. Human babesiosis caused by a *Babesia crassa*-like pathogen: a case series. Clin Infect Dis. 2018;67:1110–9. https://doi.org/ 10.1093/cid/ciy212
- Strasek-Smrdel K, Korva M, Pal E, Rajter M, Skvarc M, Avsic-Zupanc T. Case of *Babesia crassa*-like infection, Slovenia, 2014. Emerg Infect Dis. 2020;26:1038–40. https://doi.org/10.3201/eid2605.191201

Address for correspondence: Alexander Pfaff, Institut de Parasitologie et de Pathologie Tropicale, Université de Strasbourg, 3 rue Koeberlé, 67000 Strasbourg, France; email: pfaff@unistra.fr

EID podcast A Decade of *E. coli* Outbreaks in Leafy Greens in the U.S. and Canada

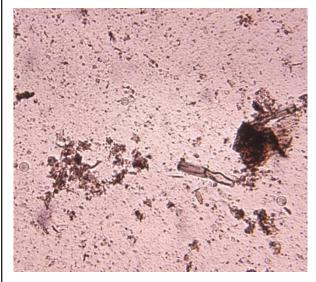

Most people love leafy greens—about fifty percent have eaten romaine lettuce in the past week. But favorite vegetables can also be a source of deadly disease. From 2009 through 2018, the United States and Canada experienced 40 outbreaks of Shiga toxin-producing E. coli related to leafy greens. But how do these vegetables get contaminated in the first place?

In this EID podcast, Katherine Marshall, an epidemiologist at CDC, walks listeners through the steps of a foodborne outbreak investigation.

Visit our website to listen: http://go.usa.gov/xGGx3

EMERGING INFECTIOUS DISEASES®