# Chikungunya Outbreak in Country with Multiple Vectorborne Diseases, Djibouti, 2019–2020

Emilie Javelle, Franck de Laval, Guillaume André Durand, Aissata Dia, Cécile Ficko, Aurore Bousquet, Deborah Delaune, Sébastien Briolant, Audrey Mérens, Constance Brossier, Hervé Pommier, Florian Gala, Alain Courtiol, Quentin Savreux, Sébastien Sicard, Jean-Philippe Sanchez, Francis Robin, Fabrice Simon, Xavier de Lamballerie, Gilda Grard, Isabelle Leparc-Goffart, Vincent Pommier de Santi

During 2019–2020, a chikungunya outbreak occurred in Djibouti City, Djibouti, while dengue virus and malaria parasites were cocirculating. We used blotting paper to detect arbovirus emergence and confirm that it is a robust method for detecting and monitoring arbovirus outbreaks remotely.

Diibouti is a semi-arid country bordered by Eritrea, Somalia, and Ethiopia. In the region, the main vector of chikungunya virus (CHIKV) and dengue virus (DENV) is the *Aedes aegypti* mosquito. The French Armed Forces are stationed in Djibouti City, where 70% of the country's population live (total population ≈900,000). Military bases and housing are located in the urban area, and the entire French Defense Community (FDC), including service members, families, and civilian employees, comprise a population of 2,700.

During July–October 2019, a large-scale chikungunya outbreak (41,162 suspected cases, 16 laboratory-

Author affiliations: French Aix Marseille University, Marseille,
France (E. Javelle, G.A. Durand, S. Briolant, F. Simon,
X. de Lamballerie, G. Grard, I. Leparc-Goffart, V. Pommier de
Santi); French Armed Forces Biomedical Research Institute,
Marseille (E. Javelle, G.A. Durand, S. Briolant, G. Grard, I.
Leparc-Goffart); University Hospital Institute-Méditerranée
Infection, Marseille (E. Javelle, S. Briolant); French Armed Forces
Center for Epidemiology and Public Health, Marseille (F. de Laval,
A. Dia, C. Brossier, S. Sicard, V. Pommier de Santi); Bégin Military
Teaching Hospital, Saint Mandé, France (C. Ficko, A. Bousquet,
A. Mérens, A. Courtiol); Armed Forces Biomedical Research
Institute, Brétigny-Sur-Orge, France (D. Delaune); French Military
Health Service, Djibouti City, Djibouti (H. Pommier, F. Gala,
Q. Savreux, J.-P. Sanchez, F. Robin)

DOI: https://doi.org/10.3201/eid2904.221850

confirmed cases, attack rate 12.3%) occurred in Dire Dawa, Ethiopia, 260 km from Djibouti City (Appendix Figure, https://wwwnc.cdc.gov/EID/ article/29/4/22-1850-App1.pdf) (1). In a 2010-2011 survey in Djibouti City, although no epidemic has been reported since, 2.6% of the population had serologic evidence of CHIKV infection (2). Given the road, rail, and air connections between the 2 cities and the CHIKV-naive local populations, we estimated the likelihood of a CHIKV outbreak in Djibouti City to be highly probable. Patient management was challenging because dengue fever and malaria are endemic to Djibouti (3).

We describe the comprehensive response implemented by the FDC to these multiple vectorborne diseases and evaluated the use of blood on blotting paper for arboviral diagnosis. With the consent of patients, we collected and anonymized epidemiologic and clinical data for diagnostic purposes. According to French regulations, because this outbreak was considered an immediate threat to public health, ethics approval was not required for this investigation.

## The Study

In October 2019, we strengthened epidemiologic surveillance in the FDC to detect CHIKV emergence. We defined a suspected case of arboviral-like disease (ALD) as fever or chills and/or acute arthralgia and/ or rash and/or vomiting and diarrhea. Symptomatic patients were encouraged to seek medical care for systematic testing for dengue, chikungunya, and malaria. From each person with ALD signs/symptoms, we collected venous blood, spotted it onto Whatman 3MM blotting paper (Sigma-Aldrich, https://www. sigmaaldrich.com), dried the samples at room temperature, and stored them in a sealed plastic pouch

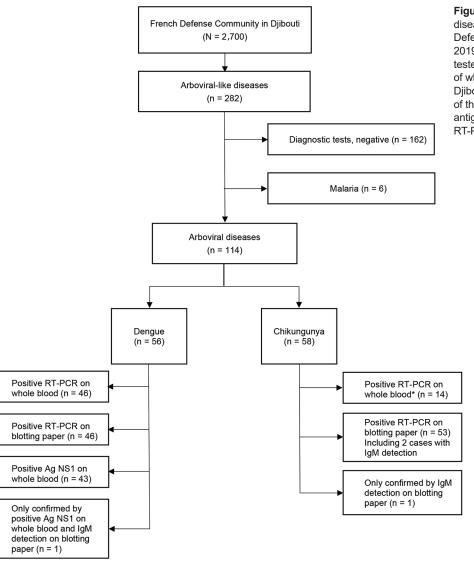

Figure 1. Flowchart for arboviral-like disease diagnoses among French Defense Community in Djibouti, 2019–2020. \*Number of samples tested was limited because RT-PCR of whole blood was introduced in Djibouti City 1 month after the start of the chikungunya outbreak. Ag, antigen; NS1, nonstructural protein 1; RT-PCR, reverse transcription PCR.

for preservation and transport (4). The National Reference Center for arboviruses in France performed reverse transcription PCR (RT-PCR) and serologic testing for CHIKV and DENV on blotting paper as described elsewhere (5). In January, equipment was set up locally to perform in-house RT-PCR for DENV and CHIKV on whole-blood samples (Figure 1) (6,7). Chikungunya cases were confirmed by positive RT-PCR on whole blood or blotting paper or by detection of CHIKV IgM on blotting paper. Dengue cases were confirmed by a positive DENV RT-PCR on whole blood or blotting paper or a positive nonstructural protein 1 (NS1) antigen rapid diagnostic test (RDT) (Bioline Dengue Duo; Abbott, https:// www.abbott.com). We provided care according to the French National Recommendations (8) and World Health Organization guidelines (9). Concurrently, we strengthened the following in the FDC vector-control measures and personal protection: larval source management, long clothing, insect repellents, and longlasting insecticidal nets.

We compared clinical presentations of dengue and chikungunya by using R version 3.5.1 software (The R Project for Statistical Computing, https:// www.r-project.org) for statistical analyses. Overall, among the 2,700 persons in the FDC, we included 282 with ALD. Through March 2020, we confirmed 120 cases of vectorborne disease (attack rate 42.6%, 120/282): 58 chikungunya (2.1%, 58/2,700), 56 dengue (2.1%), 6 malaria (5 *Plasmodium falciparum* and 1 *P. vivax*), and no co-infections (Figure 2). We also documented 2 concomitant influenza A virus and arbovirus infections. Among patients with vectorborne diseases, 67.5% (81/120) were male, and 73.3%

#### DISPATCHES

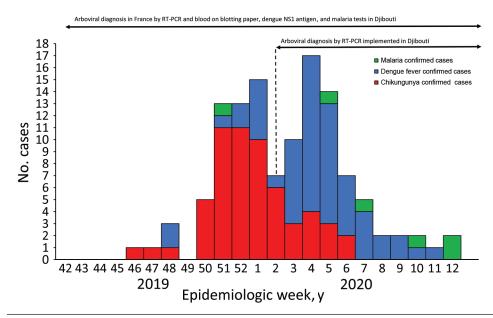

**Figure 2.** Vectorborne diseases among the French Defense Community in Djibouti: epidemic curve and availability of diagnostic tools, 2020 (chikungunya = 58, dengue = 56, and malaria = 6 cases). NS1, nonstructural protein 1; RT-PCR, reverse transcription PCR.

(88/120) were service members. The median age was 34.5 (range 8.3–79.6, interquartile range 27.1–40.0) years, and 92.5% (111/120) of persons sought care within 48 hours of symptom onset (median 1, range 0–7, interquartile range 0–1 days).

We confirmed the first chikungunya case among persons in the FDC in November 2019. The outbreak started in December and lasted 13 weeks. The CHIKV strain belonged to the Indian lineage of the East/Central/South African genotype (10). The dengue outbreak peaked in late January and was linked to DENV-1 with a unique serotype, confirmed for 36/56 dengue cases (Figure 2). CHIKV and DENV co-circulated for 16 weeks. One chikungunya case was diagnosed by CHIKV IgM on blotting paper alone; all others (57/58, 98%) were confirmed by RT-PCR. One dengue case was diagnosed by positive NS1 antigen RDT with positive DENV IgM on blotting paper; all others (55/56, 98%) were confirmed by RT-PCR (Figure 1). The National Reference Center received blotting paper samples for 93.0% (106/114) of the DENV and CHIKV infections and confirmed 97.2% (103/106) of the diagnoses, 93.4% (99/106) by RT-PCR and 3.8% (4/106) by serology (1 DENV and 3 CHIKV). DENV and CHIKV RT-PCR testing were performed both on whole blood and on blotting paper for 44.7% (51/114) (Tables 1, 2). Compared with RT-PCR of whole blood, no RT-PCR of blotting paper produced false-positive results.

Samples from ALD patients were locally tested with NS1 antigen RDT, and 43 (43/120, 36%) results were positive. Results were negative for 13/56 (23%) persons with dengue, all tested within a mean delay of 1.5 (range 0–3) days from symptom onset. Among the 46 with DENV infection confirmed by whole-blood RT-PCR, 36 (78%) had concomitant positive RDT results.

The main ALD sign was fever (90.8%, 109/120). Headaches and digestive disorders were more associated with dengue fever (odds ratio [OR] 7.2, 95% CI 2.3–22.8) than chikungunya (OR 5.9, 95% CI 1.8–19.6) (Appendix Table). Highly predictive of chikungunya were arthralgia of the toe (OR 29.97, 95% CI 3.19–195.61), ankle (OR 18.28, 95% CI 6.14-54.71), finger (OR 12.47, 95% CI 3.93–39.61), and wrist (OR 18.27, 95% CI 5.71–58.52). Secondary infection developed in 4 patients with chikungunya (1 case each of pneumonia, dysentery, herpetic recurrence, and gingivitis with oral candidiasis). Among

<b>Table 1.</b> Chikungunya cases confirm disease, Djibouti*	ed by RT-PCR (n = 57/58) of blo	od samples, WB or BP, amo	ng 114 confirmed cases	of arboviral
Results	Positive on BP, no. (%)	Negative on BP, no. (%)	NA for BP, no. (%)	Total

Results	Positive on BP, no. (%)	Negative on BP, no. (%)	NA for BP, no. (%)	Total
Positive on WB	10 (72)	2 (14)	2 (14)	14
Negative on WB	Ó	39 (85)	7 (15)	46
NA for WB	43 (80)	11 (20)	0	54
Total	53 (46)	52 (46)	9 (8)	114

\*RT-PCR tests were performed from October 2019 on dried blood spots stored on BP at the French National Reference Center for arboviruses in France. From January 2020, RT-PCR tests were also locally performed on WB samples at the French military medical center in Djibouti. BP, blotting paper; NA, not available (samples or result missing); RT-PCR, reverse transcription PCR; WB, whole blood.

disease, Djibouti"						
Results	Positive on BP, no. (%)	Negative on BP, no. (%)	NA for BP, no. (%)	Total		
Positive on WB	37 (81)	2 (4)	7 (15)	46		
Negative on WB	0	12 (86)	2 (14)	14		
NA for WB	9 (17)	45 (83)	0	54		
Total	46 (40)	59 (52)	9 (8)	114		
*RT-PCR tests were performed from October 2019 on dried blood spots stored on BP at the French National Reference Center for arboviruses in France. From January 2020, RT-PCR tests were also locally performed on WB samples at the French military medical center in Djibouti. BP, blotting paper; NA,						

Table 2. Dengue cases confirmed by RT-PCR (n = 55/56) of blood samples, WB or BP, among 114 confirmed cases of arboviral disease, Djibouti\*

dengue patients, 4 had hepatic cytolysis (maximum transaminases elevation 12 times the upper limit), and 3 had secondary infections including acute pneumonia, Escherichia coli pyelonephritis, and intestinal amoebiasis. No patient met criteria for having severe dengue. No ALD patient required intensive care. All malaria patients recovered after a 3-day course of artenimol/piperaquine and secondary treatment with primaguine treatment for the patient with P. vivax infection. Treatment of arboviral disease relied essentially on analgesics, antihistamines, and hydration. The prescription of nonsteroidal anti-inflammatory drugs, aspirin, or corticosteroids was formally contraindicated during the first days of any infection. For patients with confirmed chikungunya, we carefully assessed the

benefit-risk balance of introducing nonsteroidal

not available (samples or result missing; RT-PCR, reverse transcription PCR; WB, whole blood.

# Conclusions

anti-inflammatory drugs.

Despite recent improvement in diagnostic tools, chikungunya outbreaks in Africa are probably underreported (11). During 2019–2020, a large-scale chikungunva outbreak occurred in Diibouti City (12). However, because of lack of diagnostic tests and dedicated reporting, no data are available to estimate its extent. The chikungunya outbreak remained limited (attack rate 2.1%) in the FDC but was followed by a dengue outbreak. We found that clinical features are helpful but not sufficient to discriminate between chikungunya and dengue (13,14). Biological confirmation remains necessary for determining appropriate care. The use of blood samples on blotting paper has been described as a field method for detecting arboviruses (4,5), routinely used in the French Armed Forces when deployed in Africa (15). In this study, we used blood samples on blotting paper to detect emergence of CHIKV and monitor the course of the outbreaks. Blotting paper provided a robust method for blood sampling and transport to a reference laboratory, making it possible to confirm 90% of the arboviral diagnoses. We recommend blotting paper as a field tool to detect and monitor arboviral epidemics remotely.

# Acknowledgments

We thank Patrick Gravier, David Fery, Pierre Blanco de Torre, Christophe Bodelot, Sandrine Duron, Olivier Cabre, Olivier Merle, Madjid Mokrane, Christelle Tong, Marion Fossier, Diane Houssin, and Jérôme Desplans for their help with this study.

# About the Author

Dr. Javelle is a military physician and infectious diseases specialist at the Laveran Military Teaching Hospital and conducts research at the French Armed Forces Biomedical Research Institute and at the University Hospital Institute Méditerranée-Infection, in Marseille, France. She has clinical and scientific experience in vector-borne diseases and travel medicine.

# References

- Geleta D, Tesfaye N, Ayigegn H, Waldetensai A, Gemechu F, Amare H. Epidemiological description of chikungunya virus outbreak in Dire Dawa Administrative City, western Ethiopia, 2019. Int J Clin Exp Med Sci. 2020;6:41. https://doi.org/10.11648/j.ijcems.20200603.13
- Andayi F, Charrel RN, Kieffer A, Richet H, Pastorino B, Leparc-Goffart I, et al. A sero-epidemiological study of arboviral fevers in Djibouti, Horn of Africa. PLoS Negl Trop Dis. 2014;8:e3299. https://doi.org/10.1371/ journal.pntd.0003299
- de Santi VP, Khaireh BA, Chiniard T, Pradines B, Taudon N, Larréché S, et al. Role of *Anopheles stephensi* mosquitoes in malaria outbreak, Djibouti, 2019. Emerg Infect Dis. 2021;27:1697–700. PubMed https://doi.org/10.3201/ eid2706.204557
- Andriamandimby SF, Heraud JM, Randrianasolo L, Rafisandratantsoa JT, Andriamamonjy S, Richard V. Dried-blood spots: a cost-effective field method for the detection of chikungunya virus circulation in remote areas. PLoS Negl Trop Dis. 2013;7:e2339. https://doi.org/10.1371/ journal.pntd.0002339
- Matheus S, Huc P, Labeau B, Bremand L, Enfissi A, Merle O, et al. The use of serum spotted onto filter paper for diagnosing and monitoring chikungunya virus infection. J Clin Virol. 2015;71:89–92. https://doi.org/10.1016/ j.jcv.2015.08.008
- Pastorino B, Bessaud M, Grandadam M, Murri S, Tolou HJ, Peyrefitte CN. Development of a TaqMan RT-PCR assay without RNA extraction step for the detection and quantification of African chikungunya viruses. J Virol Methods. 2005;124:65–71. https://doi.org/10.1016/ j.jviromet.2004.11.002

## DISPATCHES

- Leparc-Goffart I, Baragatti M, Temmam S, Tuiskunen A, Moureau G, Charrel R, et al. Development and validation of real-time one-step reverse transcription-PCR for the detection and typing of dengue viruses. J Clin Virol. 2009;45:61–6. https://doi.org/10.1016/j.jcv.2009.02.010
- Simon F, Javelle E, Cabie A, Bouquillard E, Troisgros O, Gentile G, et al. French guidelines for the management of chikungunya (acute and persistent presentations). November 2014. Med Mal Infect. 2015;45:243–63. https://doi.org/10.1016/j.medmal.2015.05.007
- World Health Organization. Dengue: guidelines for diagnosis, treatment, prevention and control: new edition. Geneva: The Organization; 2009 [cited 2022 Nov 5]. https://apps.who.int/iris/handle/10665/44188
- Fourié T, Dia A, Savreux Q, Pommier de Santi V, de Lamballerie X, Leparc-Goffart I, et al. Emergence of Indian lineage of ECSA chikungunya virus in Djibouti, 2019. Int J Infect Dis. 2021;108:198–201. https://doi.org/10.1016/ j.ijid.2021.03.090
- Bettis AA, L'Azou Jackson M, Yoon IK, Breugelmans JG, Goios A, Gubler DJ, et al. The global epidemiology of chikungunya from 1999 to 2020: a systematic literature review to inform the development and introduction of vaccines. PLoS Negl Trop Dis. 2022;16:e0010069. https://doi.org/10.1371/journal.pntd.0010069

- News Desk. Chikungunya epidemic in Djibouti: "Unprecedented", according to media report. Outbreak News Today. 2020 Jan 18. [cited 2022 Jan 25]. http://outbreaknewstoday.com/chikungunya-epidemic-in-djibouti-unprecedentedaccording-to-media-report-32763
- Bonifay T, Vesin G, Bidaud B, Bonnefoy C, Dueymes M, Nacher M, et al. Clinical characteristics and predictive score of dengue vs. chikungunya virus infections. Med Mal Infect. 2019;49:250–6. https://doi.org/10.1016/ j.medmal.2018.09.010
- 14. Thiberville S-D, Boisson V, Gaudart J, Simon F, Flahault A, de Lamballerie X. Chikungunya fever: a clinical and virological investigation of outpatients on Reunion Island, South-West Indian Ocean. PLoS Negl Trop Dis. 2013;7:e2004. https://doi.org/10.1371/journal.pntd.0002004
- Tong C, Javelle E, Grard G, Dia A, Lacrosse C, Fourié T, et al. Tracking Rift Valley fever: from Mali to Europe and other countries, 2016. Euro Surveill. 2019;24:1800213. https://doi.org/10.2807/1560-7917.ES.2019.24.8.1800213

Address for correspondence: Vincent Pommier de Santi, Centre d'épidémiologie et de santé publique des armées, GSBdD Marseille Aubagne – CESPA – BP 40029, Marseille 13568, France; email: v.pommierdesanti@gmail.com

# EID Podcast A Worm's Eye View

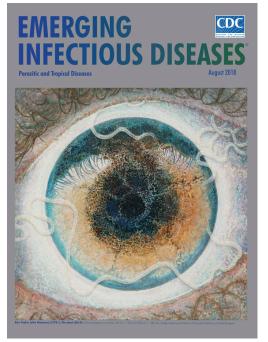

Seeing a several-centimeters-long worm traversing the conjunctiva of an eye is often the moment when many people realize they are infected with *Loa loa*, commonly called the African eyeworm, a parasitic nematode that migrates throughout the subcutaneous and connective tissues of infected persons. Infection with this worm is called loiasis and is typically diagnosed either by the worm's appearance in the eye or by a history of localized Calabar swellings, named for the coastal Nigerian town where that symptom was initially observed among infected persons. Endemic to a large region of the western and central African rainforests, the *Loa loa* microfilariae are passed to humans primarily from bites by flies from two species of the genus *Chrysops, C. silacea* and *C. dimidiate.* The more than 29 million people who live in affected areas of Central and West Africa are potentially at risk of loiasis.

Ben Taylor, cover artist for the August 2018 issue of EID, discusses how his personal experience with the *Loa loa* parasite influenced this painting.

Visit our website to listen: https://tools.cdc.gov/ medialibrary/index.aspx#/ media/id/392605

# EMERGING INFECTIOUS DISEASES<sup>®</sup>