Article DOI: http://doi.org/10.3201/eid3001.230858

EID cannot ensure accessibility for supplementary materials supplied by authors. Readers who have difficulty accessing supplementary content should contact the authors for assistance.

## Rare Spiroplasma Bloodstream Infection in Patient after Surgery, China, 2022

## **Appendix**

Appendix Table. Blood test results of a postsurgery patient, China, 2022\*

	Leukocyte (10 <sup>9</sup> /L)	NEUT%	PCT (ng/mL)	CRP (mg/L)	IL-6 (pg/mL)	Lac (mmol/L)
Date	(3.5–9.5)	(40%-70%)	(0-0.046)	(0-10)	(0-7)	(0.5–2)
June 2nd	12.13	91.2	NT	NT	NT	1.1
June 3rd	18.2	86.8	23.61	NT	NT	1.1
June 4th	7.67	95.0	33.29	144.72	NT	7.4
June 5th	16.92	89.5	27.68	161.35	NT	3.2
June 6th	14.88	93.6	14.73	89.86	NT	1.8
June 7th	14.61	93.8	7.25	48.7	NT	2.9
June 8th	17.21	92.1	3.75	24.13	NT	3.2
June 9th	21.03	87.8	2.26	34.52	NT	NT
June 10th	20.77	89.9	1.34	>200	NT	NT
June 11th	22.04	89.7	1.37	>200	NT	NT
June 12th	21.51	91.5	1.25	>200	NT	NT
June 13th	23.28	94.8	1.25	>200	NT	1.9
June 14th	23.77	96.7	1.45	>200	NT	2.2
June 15th	18.10	97.5	3.51	>200	1097	2.0
June 16th	19.43	98.4	4.35	>200	205.1	5.4
June 17th	19.40	98.5	4.35	>200	232.9	6.3
June 18th	9.08	97.0	6.74	119.53	550.6	4.0
June 19th	5.71	98.0	10.23	178.67	1558	3.2
June 20th	4.10	95.9	8.04	>200	975.5	3.2
June 21st	2.66	95.9	6.15	>200	4120	2.9
June 22nd	9.19	77.7	8.49	>200	1360	7.4
June 23rd	10.71	94.9	NT	>200	4465	10.2

<sup>\*</sup> CRP, C-reactive protein; IL-6, interleukin-6; Lac, lactic acid; NEUT, Neutrophils; NT: not tested; PCT, Procalcitonin.

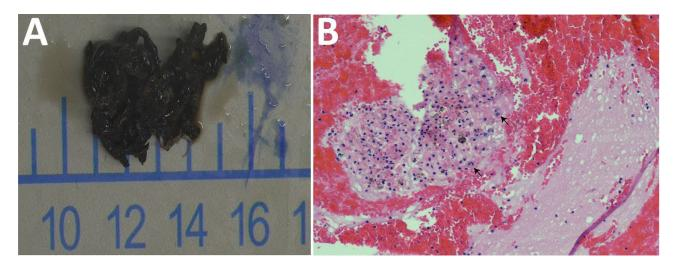

**Appendix Figure**. Images of bronchial embolism from a postsurgery patient, China, 2022. A) Size of the bronchial embolism: 3×3cm. B) Pathological images of bronchial embolism (10×100).