References

- Dick T. Diphyllobothriasis: the *Diphyllobothrium latum* human infection conundrum and reconciliation with a worldwide zoonosis. In: Murrell KD, Fried B, editors. World Class Parasites, vol. 11. Boston: Springer; 2008. p. 151–184.
- Scholz T, Kuchta R. Fish-borne, zoonotic cestodes (*Diphyllobothrium* and relatives) in cold climates: a neverending story of neglected and (re)-emergent parasites. Food Waterborne Parasitol. 2016;4:23–28.
- Scholz T, Kuchta R, Brabec J. Broad tapeworms (Diphyllobothriidae), parasites of wildlife and humans: recent progress and future challenges. Int J Parasitol Parasites Wildl. 2019;9:359–69. https://doi.org/10.1016/ j.ijppaw.2019.02.001
- Králová-Hromadová I, Radačovská A, Čisovská Bazsalovicsová E, Kuchta R. Ups and downs of infections with the broad fish tapeworm *Dibothriocephalus latus* in Europe from 1900 to 2020: Part I. Adv Parasitol. 2021; 114:75–166. https://doi.org/10.1016/bs.apar.2021.08.008
- Gustinelli A, Menconi V, Prearo M, Caffara M, Righetti M, Scanzio T, et al. Prevalence of *Diphyllobothrium latum* (Cestoda: Diphyllobothriidae) plerocercoids in fish species from four Italian lakes and risk for the consumers. Int J

Food Microbiol. 2016;235:109-12. https://doi.org/10.1016/ j.ijfoodmicro.2016.06.033

- Moravec F. Checklist of the Metazoan Parasites of Fishes of the Czech Republic and the Slovak Republic (1873–2000). Prague: Academia; 2001.
- Konecny R, Sattmann H, Schabuss M, Jütte M, Lewis JW. A review of research studies on helminth parasites of fish from Austria. Acta ZooBot Austria. 2020;157:41–62.
- Kuchta R, Radačovská A, Čisovská Bazsalovicsová E, Králová-Hromadová I. Ups and downs of infections with the broad fish tapeworm *Dibothriocephalus latus* in Europe (Part II) and Asia from 1900 to 2020. Adv Parasitol. 2023;122:1–69. https://doi.org/10.1016/bs.apar.2023.05.001
- 9. Ergens R. Results of parasitological investigation on the health of *Esox lucius* L. in the Lipno reservoir. Folia Parasitol. 1966;13:222–36.
- Čatár G, Sobota K, Kvasz L, Hrúzik J. The 1st nonimported case of diphyllobothriasis in Czechoslovakia [in Slovak]. Bratisl Lék Listy. 1967;47:241–4.

Address for correspondence: Tomáš Scholz, Institute of Parasitology, Biology Centre of the Czech Academy of Sciences, Branišovská 31, 370 05 České Budějovice, Czech Republic; email: tscholz@paru.cas.cz

COMMENT LETTER

Sporotrichosis in Domestic Cat and Zoonotic Transmission

Sunil More, Timothy A. Snider, Akhilesh Ramachandran

Author affiliations: Oklahoma State University College of Veterinary Medicine, Stillwater, Oklahoma, USA (S. More, A. Ramachandran); University of Missouri College of Veterinary Medicine, Columbia, Missouri, USA (T.A. Snider)

DOI: https://doi.org/10.3201/eid3012.240864

To the Editor: Recent cases of feline sporotrichosis with zoonotic human infection have been highlighted in Kansas, USA (1). We describe a challenging feline sporotrichosis case in Oklahoma, USA, that emphasizes the critical need for early diagnostic strategies to mitigate the risk of further zoonotic transmission. Of note, the cat also scratched the veterinarian and owner and severe skin lesions subsequently developed on both of them; lesions resolved within 2 weeks (M. Carver, unpub. data, telephone report).

A 4-year-old domestic short-haired cat was taken for veterinary care with a raised, nodular, ulcerated mass on its right front foot. The mass was unresponsive to antibacterial treatment and progressively necrosed; the leg was subsequently amputated. A similar lesion developed on the left front foot. Skin biopsy samples from the cat's left front foot were submitted for analysis. Histopathology revealed dermal infiltrates of neutrophils and macrophages with edema, fibrin, and karyorrhectic debris. We observed numerous intrahistiocytic and extracellular round to oval, faint basophilic 4 to 10-µm diameter yeasts surrounded by a clear halo (Figure 1, panel A, black arrowhead). Gram and Grocott methenamine silver stains showed yeasts with occasional cigarshaped morphology (Figure 1, panel B, magenta arrow). We identified the fungal culture colonies as Sporothrix schenckii by using matrix-assisted laser desorption/ionization time-of-flight (MALDI-TOF) mass spectrometry. We cultured and identified a large number of secondary bacterial contaminants from the lesions.

Sporotrichosis caused by dimorphic fungus of the genus *Sporothrix* presents potential diagnostic challenges because it can manifest in various clinical forms in human patients (2). The differential diagnoses for sporotrichosis in cats, because of overlapping clinical features, include feline leprosy, bartonellosis, atypical mycobacterial infections, *Staphylococcus* spp. pyoderma, dermatophytosis (ringworm), cutaneous lymphoma, deep mycoses (cryptococcosis,

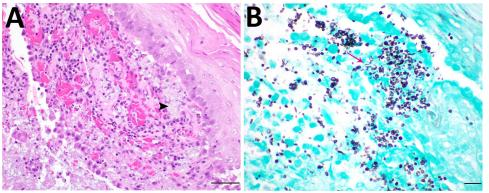

Figure. Skin lesions of sporotrichosis in a cat, Oklahoma, USA. A) Suppurative dermatitis with numerous 4 to 10-μm diameter intralesional yeasts (black arrowhead). Hematoxylin and eosin stain; scale bar indicates 50 μm. B) Occasional cigar-shaped morphology of *Sporothrix schenckii* (magenta arrow). Grocott methenamine silver stain; scale bar indicates 20 μm.

histoplasmosis, blastomycosis), and hypersensitivity reactions. Selecting appropriate diagnostic tests is crucial for accurately diagnosing sporotrichosis. Those multiple differential diagnoses emphasize the importance of incorporating histopathology, followed by fungal culture or PCR, for accurate diagnosis. To obtain reliable samples, deep punch or wedge biopsy specimens from intact nondraining lesions are recommended. Considering the zoonotic potential of *Sporothrix schenckii* infections (1,3–5), taking a One Health approach incorporating collaboration between veterinary and human healthcare sectors is essential for effective diagnosis and treatment of sporotrichosis cases.

About the Author

Dr. More, a diplomate of the American College of Veterinary Pathologists, is an assistant professor at Oklahoma State University's College of Veterinary Medicine. His research focuses on respiratory viral diseases and veterinary pathology.

References

- Hennessee I, Barber E, Petro E, Lindemann S, Buss B, Santos A, et al. Sporotrichosis cluster in domestic cats and veterinary technician, Kansas, USA, 2022. Emerg Infect Dis. 2024;30:1053–5. https://doi.org/10.3201/eid3005.231563
- Gutierrez-Galhardo MC, Freitas DFS, do Valle ACF. Clinical forms of human sporotrichosis and host immunocompetence. In: Zeppone Carlos I, editor. Sporotrichosis. Berlin: Springer International Publishing; 2015. p. 73–82.
- 3. Gallo S, Arias-Rodriguez C, Sánchez-Cifuentes EA, Santa-Vélez C, Larrañaga-Piñeres I, Gaviria-Barrera ME, et al. First three cases of cat-associated zoonotic cutaneous sporotrichosis in Colombia. Int J Dermatol. 2022;61:1276–9. https://doi.org/10.1111/ijd.16377
- Gremião ID, Miranda LH, Reis EG, Rodrigues AM, Pereira SA. Zoonotic epidemic of sporotrichosis: cat to human transmission. PLoS Pathog. 2017;13:e1006077. https://doi.org/10.1371/journal.ppat.1006077
- Rachman R, Ligaj M, Chinthapalli S, Serafino Wani R. Zoonotic acquisition of cutaneous *Sporothrix braziliensis* infection in the UK. BMJ Case Rep. 2022;15:e248418. https://doi.org/10.1136/bcr-2021-248418

Address for correspondence: Sunil More, Department of Veterinary Pathobiology, 250 McElroy Hall, Stillwater, OK 74078-1010, USA; email: sunil.more@okstate.edu