Article DOI: https://doi.org/10.3201/eid3006.231568

EID cannot ensure accessibility for supplementary materials supplied by authors. Readers who have difficulty accessing supplementary content should contact the authors for assistance.

Lack of Transmission of Chronic Wasting Disease Prions to Human Cerebral Organoids

Appendix



Targeting region – exon 2 in transcript PRNP-203 ENST00000430350.2

		Sequence	PAM	Exon	Activity		Off-target
C2013-g1		GCTTCGGGCGCTTCTTGCAG	AGG	2	51		89
Guide Details	\$	OFF-TARGET ANALYSIS					
Cut site		Mismatches	0	1	2	3	Total
GC % Activity	65 51	Coding	0	0	0	0	0
Activity	51						
Off-target	89	Non-coding	0	0	0	2	2
		Sequence	0	0 Exon	0 		
Off-target						ity	2 Off-target 93
C2013-	.g2	Sequence	PAM	Exon	Activ	ity	Off-target
C2013- Guide Details Cut site	-g2	Sequence CTGGGGGCAGCCGATACCCG	PAM	Exon	Activ	ity	Off-target
Off-target C2013- Guide Details Cut site GC % Activity	.g2	Sequence CTGGGGGCAGCCGATACCCG OFF-TARGET ANALYSIS	PAM GGG	Exon 2	Activ 61	ity	Off-target 93

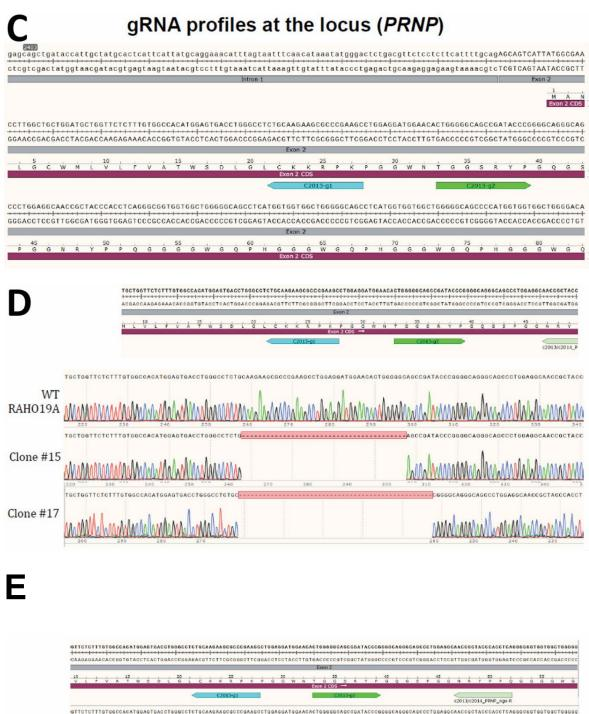

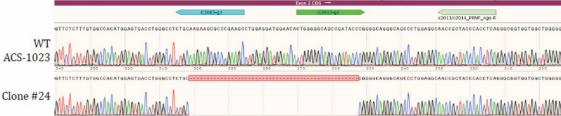

Appendix Figure 1. Generation of PRNP KO iPSCs. **A.** *PRNP* region targeted for frameshift mutation. **B.** gRNA design, activity and off-target activity and mismatch. **C.** gRNA locations with the prion protein coding region of exon 2. Sequencing of the clones from the 129MM (**D**) and 129M/V (**E**) iPSC lines.

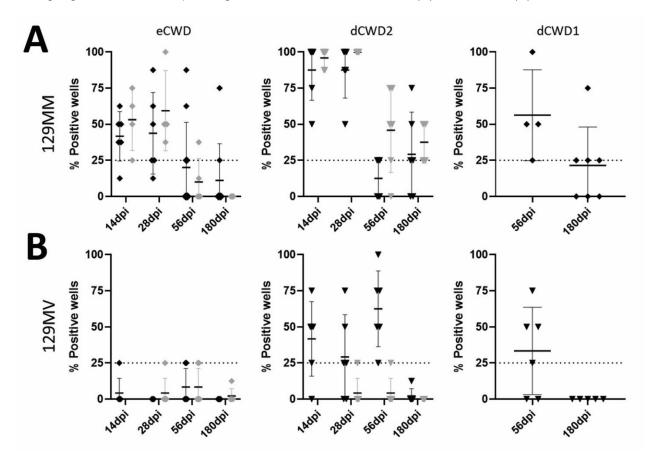

Appendix Figure 2. Loss of input seeding activity over time. RT-QuIC positive wells showing the decline of the residual inoculum over time. Dots show the percentage positive wells of a single organoid with WT shown in black and PRNP knockout in gray, bars show the mean and standard deviation.

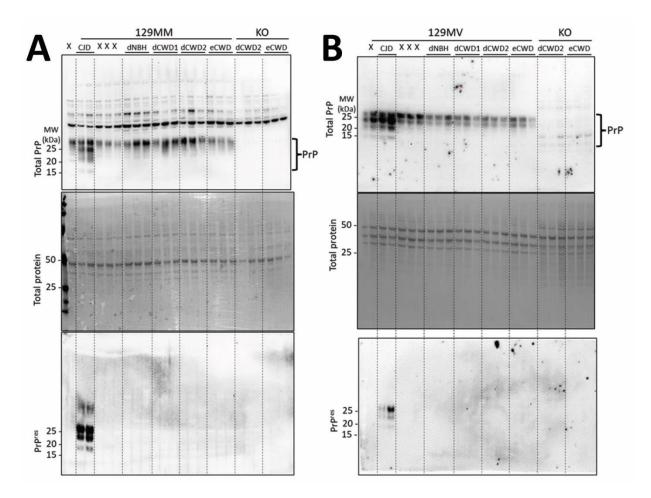

Appendix Figure 3. Uncropped western blots. Uncropped, full sized western blots shown in Figure 4. "X" indicates lanes that were cropped from Figure 4 as they were not pertinent to this study.

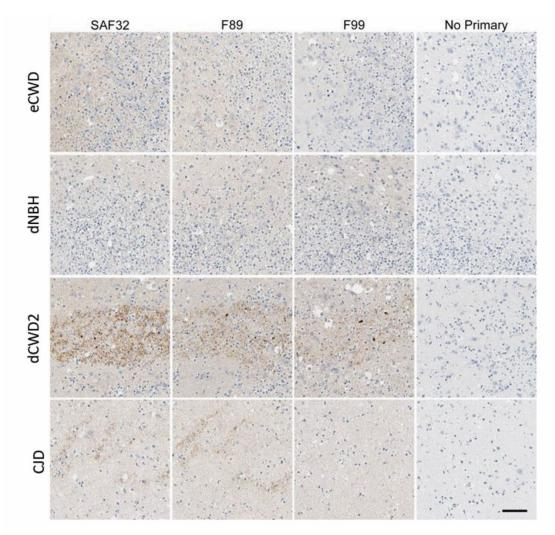

Appendix Figure 4. CWD inoculum persists in organoids. Immunohistochemistry staining for PrP (brown) using the antibodies indicated and showing that detected PrP deposits are residual cervid PrP.