Case Reports of Human Monkeypox Virus Infections, Uganda, 2024

Nicholas Bbosa, Stella E. Nabirye, Hamidah S. Namagembe, Ronald Kiiza, Alfred Ssekagiri, Mary Munyagwa, Arafat Bwambale, Stephen Bagonza, Henry Kyobe Bosa, Robert Downing, Julius Lutwama, Pontiano Kaleebu, Deogratius Ssemwanga

Mpox is a zoonotic disease caused by the monkeypox virus. We report on human mpox cases in Uganda identified by PCR and confirmed by deep sequencing. Phylogenetic analysis revealed clustering with other clade Ib sequences associated with recent outbreaks in the Democratic Republic of the Congo.

pox is a zoonotic disease caused by the monkeypox virus (MPXV), 1 of the 4 orthopoxvirus species that are pathogenic to humans; others include variola virus (the causative agent of smallpox), cowpox virus, and vaccinia virus (1). MPXV was initially discovered in monkeys in a Denmark laboratory in 1958 (2). Human mpox was identified in 1970 in the Democratic Republic of the Congo (DRC) and is endemic to west and central Africa (3). Human-to-human transmission mostly occurs through close contact with infected persons through direct contact with skin lesions, respiratory droplets, contaminated fomites, and sexual contact (4). MPXV consists of 2 clades that are subdivided into sublineages: clade I (formerly the Central African or Congo Basin clade) and clade II (formerly the West African clade) (5). Clades I and II show ≈0.5% genomic sequence difference (5). Clade Ib, a

Author affiliations: Uganda Virus Research Institute, Entebbe,
Uganda (N. Bbosa, S.E. Nabirye, A. Ssekagiri, R. Downing,
J. Lutwama, P. Kaleebu, D. Ssemwanga); Medical Research
Council/Uganda Virus Research Institute and London School of
Hygiene and Tropical Medicine Uganda Research Unit, Entebbe
(N. Bbosa, H.S. Namagembe, R. Kiiza, P. Kaleebu,
D. Ssemwanga); Bwera General Hospital, Bwera, Uganda
(M. Munyagwa); Kasese District Local Government, Kasese,
Uganda (A. Bwambale, S. Bagonza); Ministry of Health of
Uganda, Kampala, Uganda (H.K. Bosa); Uganda Peoples'
Defence Forces, Kampala (H.K. Bosa); Makerere University Lung
Institute, Kampala (H.K. Bosa)

DOI: https://doi.org/10.3201/eid3101.241269

sublineage of clade I, has been associated with recent mpox outbreaks in the DRC and causes more severe disease than clade II (6).

The Africa Centres for Disease Control and Prevention and the World Health Organization have declared mpox a Public Health Emergency of Continental Security and of International Concern (7,8). Since early May 2022, cases of mpox have been reported in countries where the disease is not endemic (9). In Africa, Burundi, Cameroon, Central African Republic, Congo, Cote d'Ivoire, DRC, Kenya, Liberia, Nigeria, Rwanda, South Africa, and Uganda have reported new cases in 2024. In light of ongoing MPXV transmission and an increasing number of cases reported in DRC (9), we heightened surveillance for MPXV infections at the Uganda Virus Research Institute (UVRI) sentinel surveillance site in Bwera, Kasese District, and at the Mpondwe border point-of-entry in western Uganda. The rationale was to enhance MPXV surveillance through a deliberate and targeted approach to mitigate public health risk for cross-border spillover in areas bordering DRC and Uganda. The study was done as part of the Viral Pathogen Surveillance and Discovery study approved by the UVRI Research Ethics Committee (ref. no. GC/127/908) and the Uganda National Council of Science and Technology (ref. no. HS2543ES).

The Study

We set up an observatory at Bwera Hospital, a large health facility serving communities in Uganda and the neighboring DRC (Figure 1). Furthermore, we trained health screening teams at the Mpondwe border (Figure 1) in case definition and sample collection. We performed community sensitization to help identify and report suspected cases to strengthen preparedness and response.

During late June–July 2024, we identified 6 suspected mpox cases; patients had signs and symptoms

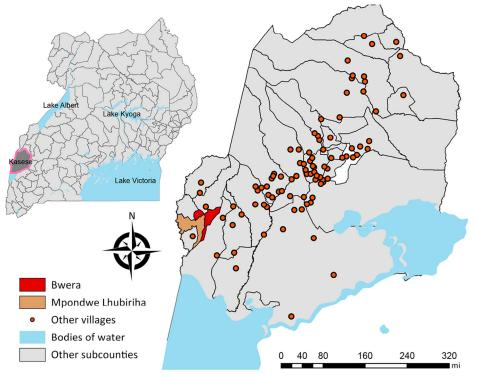

Figure 1. Geography of sampling sites in study of human monkeypox virus infections, Uganda, 2024. Larger map shows sampling sites of Bwera and Mpondwe Lhubiriha in Kasese District. Inset map shows location of Kasese District in western Uganda.

such as skin rash, lymphadenopathy, general malaise, and fever. We collected lesion swab samples in viral transport media and obtained whole-blood specimens from suspected case-patients. Lesion swabs and blood samples were collected from 3 clinically suspected persons (6 specimens); for the other 3 persons, only swabs were collected, for a total of 9 specimens (Table). Samples were transported to UVRI laboratories under cold chain for testing. Skin lesion swab samples are the recommended sample type for laboratory confirmation of MPXV by nucleic acid amplification-based methods. We performed real-time MPXV-specific PCR using Creative-Biogene (https:// www.creative-biogene.com) and Roche LightMix Modular (https://www.roche.com) PCR tests on the QuantStudio 7 Real-Time PCR system (Thermo Fisher Scientific, https://www.thermofisher.com).

Samples collected from 2 of 6 clinically suspected patients tested positive for MPXV by PCR; in 1 patient, 2 swab specimens tested positive on both tests,

					PCR	mpox			Dragen
			Date of sample				-		Microbial
Case		Sample	reception at the			Creative	Date of	UVRI	Enrichment
no.	Age/sex	type	laboratory	Date of qPCR	Roche	Biogene	NGS	Metagenomics	Plus
1	37 y/F	Blood	2024 Jul 20	2024 Jul 21	ND	ND		ND	ND
	-	Swab	2024 Jul 20	2024 Jul 21	Positive	Positive	2024 Jul 22	MPXV	MPXV
					(Ct 18.29)	(Ct 21.18)			
2	22 y/F	Blood	2024 Jul 20	2024 Jul 21	ND	ND	ND	ND	ND
	-	Swab	2024 Jul 20	2024 Jul 21	Positive	Negative	2024 Jul 22	MPXV	MPXV
					(Ct 35.4)	•			
3	1 y/F	Blood	2024 Jul 20	2024 Jul 21	` ND ´	ND	ND	ND	ND
		Swab	2024 Jul 20	2024 Jul 21	Negative	Negative	ND	ND	ND
4	11 mo/M	Swab	2024 Jul 20	2024 Jul 21	Negative	Negative	ND	ND	ND
5	35 y/F	Swab	2024 Jul 20	2024 Jul 21	Negative	Negative	ND	ND	ND
6	Unknown/F	Swab	2024 Jul 20	2024 Jul 21	Negative	Negative	ND	ND	ND

*Case definitions: Clinical criteria for a suspected case are new characteristic rash on the skin, ano-genital or elsewhere on the body, which may include single or multiple lesions or meets one of the epidemiologic criteria and has a high clinical suspicion for mpox. Criteria for probably case: no suspicion of other recent *Orthopoxvirus* exposure and demonstration of the presence of *Orthopoxvirus* DNA by PCR of a clinical specimen. Laboratory criteria: detection of MPXV-specific DNA sequences by PCR and /or sequencing of a clinical specimen. Epidemiologic criteria: <u>>1</u> of the following epidemiologic links in the last 21 d before symptom onset: reports having contact with a person or persons with a similar appearing rash or who received a diagnosis of confirmed or probable mpox or traveled outside Uganda to a country with confirmed cases of mpox or where MPXV is endemic like the Democratic Republic of Congo or had close or intimate in-person contact with persons in a social network currently experiencing MPXV activity. Ct, cycle threshold; MPXV, monkeypox virus; NGS, next-generation sequencing; ND, not done; qPCR, quantitative PCR.

and in the other patient, a swab specimen tested positive on 1 test (Table). One MPXV-positive patient was a 37-year-old female market vendor and saloon owner who was married to a man from DRC and resided in Mpondwe Lhubiriha, Kasese District. She traveled frequently to DRC. The patient had swollen lymph nodes and a skin rash that included nonpruritic generalized papular-vesicular skin eruptions; the rash initially involved the hands but rapidly spread to the rest of the body by day 2 of onset. Onset of symptoms was July 8, 2024, and she visited Bwera Hospital on July 15. The other positive case was in a 22-year-old pregnant woman from DRC who resided in Kamukumbi Village and sought antenatal care at Bwera Hospital. She worked as a hairdresser in Bwera. Symptoms began on July 11 with the sudden onset of pruritic small vesicular eruptions on her skin, which initially involved her hands but spread rapidly to the rest of the body by day 2 of onset. Symptoms resolved within 4 days of onset, and her baby was delivered by caesarean on July 18. She had been exposed to persons with skin rash in her work and to sick poultry but had no recent travel history to the DRC. She also experienced mild fever and lymphadenopathy and had sought care at

DQ011157.1

K.1642616.1

Clade IIa

Bwera Hospital on July 14, where a sample was collected and tested for MPXV. The patient tested positive for MPXV on the Roche PCR but negative on the Creative-Biogene PCR (Table). Both real-time PCRs are developed to detect MPXV clade 1b strains. The other 4 patients tested negative for MPXV on both assays. For positive samples, we performed target enrichment next-generation sequencing using the Viral Surveillance Panel on the MiSeq platform (Illumina, https://www.illumina.com). We analyzed deep sequence reads using UVRI in-house metagenomics analysis (https://github.com/UVRI-BCB/ Metagenomics) and DRAGEN Microbial Enrichment Plus (Illumina). High-quality MPXV genomic reads were generated in both samples with >95% genome coverage (99.4% for case 1 and 96.7% for case 2 relative to GenBank accession no. NC_003310.1) (Table).

We further characterized the viruses as belonging to clade Ib (Figure 2), associated with recent MPXV outbreaks in DRC. Phylogenetic analysis demonstrated that MPXV sequences sampled from Bwera were closely genetically related to other clade Ib sequences from DRC. Findings suggest that the MPXV sequences detected in this report are similar to those associated with the South Kivu outbreak (6).



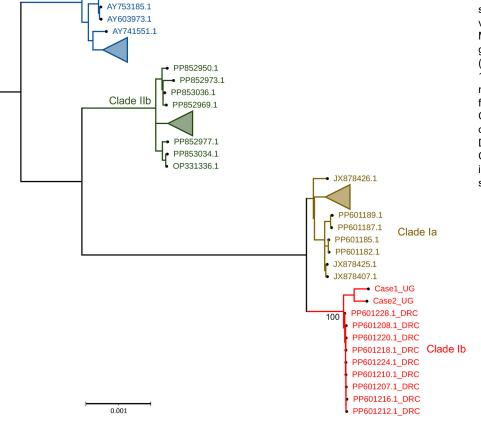

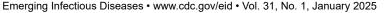

Mutation analysis showed that the most mutated genes were OPG164, OPG210, OPG015, and OPG015_dup but also included a D14L (OPG032) gene deletion (Appendix, https://wwwnc.cdc.gov/EID/article/31/1/24-1269-App1.pdf). We deposited the 2 MPXV sequences from Uganda were deposited in the GISAID public database (https://www.gisaid.org; under EpiPox; accession nos. EPI_ISL_19305614 and EPI_ISL_19305615).

PCR is currently the laboratory standard for diagnosing MPXV infection (10). Although no viral load results were available for the 2 cases in Uganda, the cycle threshold value for case-patient 2 (who tested positive by 1 PCR) was 35.4. The number of MPXV sequence reads generated by NGS for casepatient 2 (≈6,000) was comparatively lower than those for case-patient 1 (\approx 12,000), who tested positive on both assays. This finding could have resulted from low-level viremia in the case-patient 2 sample, which correlated with a higher cycle threshold value, depicting a lower concentration of viral genetic material (11). In addition to viral loads, differences in detection could be related to the primer target regions of the virus; the Roche assay targets conserved regions but target regions for the Creative Biogene assay are not disclosed.

Conclusions

Laboratory testing by PCR and genomic sequencing confirmed the presence of MPXV in 2 patient samples collected from Bwera, western Uganda, associated with outbreaks in DRC. Mpox is no longer a rare disease limited to only endemic countries. Kenya reported its index case in July 2024 from a longdistance trucker who traveled from Uganda (S.K. Langat et al., unpub. data, https://www.biorxiv.org/ content/10.1101/2024.08.20.608891v1). In Uganda, surveillance and response is ongoing in Bwera and at sites across the country to identify transmission chains and implement control and prevention measures. Efforts are underway to conduct serosurveys to estimate MPXV prevalence and acquire vaccines. Genomic surveillance is critical to monitor MPXV variants to foster improvements in diagnostics, vaccines, and patient management.

Acknowledgments

We thank the Uganda Ministry of Health, the Medical Superintendent and hospital team at Bwera General Hospital, the Mpondwe point-of-entry team (Mpondwe port Health), the District Health Officer Kasese District, and the Public Health Emergency Operation Center. We also thank the staff at the Uganda Virus Research Institute for collecting field samples and the staff of the Medical Research Council/Uganda Virus Research Institute and the London School of Hygiene and Tropical Medicine Uganda Research Unit Sequencing Platform for carrying out the genomic sequencing.

This study was supported by the Africa Centres for Disease Control and Prevention, World Health Organization, and the Global Fund.

About the Author

Dr. Bbosa is an Assistant Professor at the London School of Hygiene and Tropical Medicine, senior scientist at the Medical Research Council/Uganda Virus Research Institute and the London School of Hygiene and Tropical Medicine Uganda Research Unit, and a project investigator at the Uganda Virus Research Institute. His primary research interests are viral genomics, molecular epidemiology, pathogen phylodynamics, and infectious disease pandemic preparedness and response.

References

- Mitjà O, Ogoina D, Titanji BK, Galvan C, Muyembe JJ, Marks M, et al. Monkeypox. Lancet. 2023;401:60–74. https://doi.org/10.1016/S0140-6736(22)02075-X
- von Magnus P, Andersen EK, Petersen KB, Birch-Andersen A. A pox-like disease in cynomolgus monkeys. Acta Pathol Microbiol Scand. 1959;46:156–76. https://doi.org/10.1111/j.1699-0463.1959.tb00328.x
- Khaity A, Hasan H, Albakri K, Elsayed H, H Abdelgawad HA, Islam F, et al. Monkeypox from Congo 1970 to Europe 2022; is there a difference? Int J Surg. 2022;104:106827. https://doi.org/10.1016/j.ijsu.2022.106827
- Patel A, Bilinska J, Tam JCH, Da Silva Fontoura D, Mason CY, Daunt A, et al. Clinical features and novel presentations of human monkeypox in a central London centre during the 2022 outbreak: descriptive case series. BMJ. 2022;378:e072410. https://doi.org/10.1136/bmj-2022-072410
- Forni D, Cagliani R, Molteni C, Clerici M, Sironi M. Monkeypox virus: the changing facets of a zoonotic pathogen. Infect Genet Evol. 2022;105:105372. https://doi.org/10.1016/j.meegid.2022.105372
- Masirika LM, Udahemuka JC, Schuele L, Ndishimye P, Otani S, Mbiribindi JB, et al. Ongoing mpox outbreak in Kamituga, South Kivu province, associated with monkeypox virus of a novel Clade I sub-lineage, Democratic Republic of the Congo, 2024. Euro Surveill. 2024;29:2400106. https://doi.org/10.2807/1560-7917.ES.2024.29.11.2400106
- 7. Africa Centres for Disease Control and Prevention. Africa CDC declares mpox a public health emergency of continental security, mobilizing resources across the continent [cited 2024 Aug 14]. https://africacdc.org/ news-item/africa-cdc-declares-mpox-a-public-healthemergency-of-continental-security-mobilizing-resourcesacross-the-continent
- World Health Organization. WHO Director-General declares mpox outbreak a public health emergency of international concern [cited 2024 Aug 16]. https://www.who.int/news/ item/14-08-2024-who-director-general-declares-mpoxoutbreak-a-public-health-emergency-of-international-concern

- 9. World Health Organization. 2022-24 mpox (monkeypox) outbreak: global trends [cited 2024 Aug 8] https://worldhealthorg.shinyapps.io/mpx_global
- 10. Fan G, Kuang J, Zhang S, Yang Y, Liu Y, Lu H. Diagnostic approaches for monkeypox virus. iLABMED. 2024;2(1):6-13.
- 11. Sarkar B, Sinha RN, Sarkar K. Initial viral load of a COVID-19-infected case indicated by its cycle threshold value of polymerase chain reaction could be used as a predictor of its transmissibility - an experience from Gujarat,

India. Indian J Community Med. 2020;45:278-82. https://doi.org/10.4103/ijcm.IJCM_593_20

Address for correspondence: Deogratius Ssemwanga, Medical Research Council/Uganda Virus Research Institute and London School of Hygiene and Tropical Medicine Uganda Research Unit, Plot 51-59 Nakiwogo Rd, Entebbe, Uganda; email: deogratius.ssemwanga@mrcuganda.org

— December 2024 – **Zoonotic Infections**

- Homelessness and Organ Donor-Derived Bartonella quintana Infection
- Bartonella quintana Infection in Kidney Transplant Recipients from Donor Experiencing Homelessness, United States, 2022
- Increase in Adult Patients with Varicella Zoster Virus-Related Central Nervous System Infections, Japan
- · Historical Assessment and Mapping of Human Plague, Kazakhstan, 1926–2003
- Bartonella guintana Endocarditis in Persons Experiencing Homelessness, New York, New York, USA, 2020-2023
- Ophthalmic Sequelae of Ebola Virus Disease in Survivors, Sierra Leone
- Highly Pathogenic Avian Influenza A(H5N1) Virus Infection in Cats, South Korea, 2023
- Human Circovirus in Patients with Hepatitis, Hong Kong
- Rio Mamore Hantavirus Endemicity, Peruvian Amazon, 2020
- Novel Mastadenovirus Infection as Cause of Pneumonia in Imported Black-and-White Colobuses (Colobus guereza), Thailand
- Effect of Sexual Partnerships on Zika Virus Transmission in Virus-Endemic Region, Northeast Brazil
- Concurrent Rabies and Canine Distemper **Outbreaks and Infection in Endangered Ethiopian Wolves**
- Clinical Manifestations, Antifungal Drug Susceptibility, and Treatment Outcomes for Emerging Zoonotic Cutaneous Sporotrichosis, Thailand

EMERGING



- Canine Multidrug-Resistant Pseudomonas aeruginosa Cases Linked to Human Artificial Tears-Related Outbreak
- Autochthonous Blastomyces dermatitidis, India
- Cost-effectiveness Analysis of Japanese **Encephalitis Vaccination for Children** <15 Years of Age, Bangladesh
- Dogs as Reservoirs for Leishmania donovani, Bihar, India, 2018-2022
- Mpox Vaccine Acceptance, Democratic Republic of the Congo
- Incursion of Novel Eurasian Low Pathogenicity Avian Influenza H5 Virus, Australia, 2023
- Heartland Virus Infection in Elderly Patient Initially Suspected of Having Ehrlichiosis, North Carolina, USA
- · Lobomycosis in Amazon Region, Bolivia, 2022

• Mycobacterium leprae in Nine-Banded Armadillos (Dasypus novemcinctus), Ecuador

- Human and Canine Blastomycosis Cases Associated with Riverside Neighborhood, Wisconsin, USA, December 2021-March 2022
- Lack of Lloviu Virus Disease Development in Ferret Model
- Umatilla Virus in Zoo-Dwelling Cape Penguins with Hepatitis, Germany
- Influenza A Virus Antibodies in Ducks and Introduction of Highly Pathogenic Influenza A(H5N1) Virus, Tennessee, USA
- Ehrlichia canis in Human and Tick, Italy, 2023
- Feline Panleukopenia Virus in a Marsican Brown Bear and Crested Porcupine, Italy, 2022-2023
- Experimental Infection of Reindeer with Jamestown Canyon Virus
- Transmission of Swine Influenza A Viruses along Pig Value Chains, Cambodia, 2020-2022
- Transboundary Movement of Yezo Virus via Ticks on Migratory Birds, Japan, 2020-2021
- Chikungunya Outbreak Risks after the 2014 Outbreak, Dominican Republic [
- Replication-Competent Oropouche Virus in Semen of Traveler Returning to Italy from Cuba, 2024
- Bacteriologic and Genomic Investigation of Bacillus anthracis Isolated from World War II Site, China
- Zoonotic Potential of Chronic Wasting Disease after Adaptation in Intermediate Species

To revisit the December 2024 issue, go to: INFECTIOUS DISEASES https://wwwnc.cdc.gov/eid/articles/issue/30/12/table-of-contents