RESEARCH LETTERS

become the predominant cause of tinea corporis in the United Kingdom. Clinicians and microbiology laboratorians should recognize this fungus as a predominant cause of tinea corporis.

Acknowledgments

We thank Elizabeth Johnson for her interest in this work. We are also grateful to Johanna Rhodes for analyzing the whole-genome sequencing data, Daniel Kibbey for help with LIMS database searches, Sue McLachlan for assistance with isolate identification, and Sue McLachlan, Cheryl Yung, and Patricia Coll-Gutierrez for performing antifungal drug susceptibility testing of *Trichophyton indotineae* isolates.

About the Author

Dr. Abdolrasouli is a clinical scientist in medical mycology at King's College Hospital, London, United Kingdom. His primary research interests include emerging pathogens, antifungal resistance, and laboratory diagnosis of fungal infections.

References

- Singh A, Masih A, Monroy-Nieto J, Singh PK, Bowers J, Travis J, et al. A unique multidrug-resistant clonal Trichophyton population distinct from Trichophyton mentagrophytes/Trichophyton interdigitale complex causing an ongoing alarming dermatophytosis outbreak in India: genomic insights and resistance profile. Fungal Genet Biol. 2019;133:103266. https://doi.org/10.1016/j.fgb.2019.103266
- Kano R, Kimura U, Kakurai M, Hiruma J, Kamata H, Suga Y, et al. *Trichophyton indotineae* sp. nov.: a new highly terbinafine-resistant anthropophilic dermatophyte species. Mycopathologia. 2020;185:947–58. https://doi.org/10.1007/ s11046-020-00455-8
- Chowdhary A, Singh A, Kaur A, Khurana A. The emergence and worldwide spread of the species *Trichophyton indotineae* causing difficult-to-treat dermatophytosis: a new challenge in the management of dermatophytosis. PLoS Pathog. 2022; 18:e1010795. https://doi.org/10.1371/journal.ppat.1010795
- Dellière S, Jabet A, Abdolrasouli A. Current and emerging issues in dermatophyte infections. PLoS Pathog. 2024;20:e1012258. https://doi.org/10.1371/ journal.ppat.1012258
- Brasch J, Gräser Y, Beck-Jendroscheck V, Voss K, Torz K, Walther G, et al. "Indian" strains of *Trichophyton* mentagrophytes with reduced itraconazole susceptibility in Germany. J Dtsch Dermatol Ges. 2021;19:1723–7. https://doi.org/10.1111/ddg.14626
- Dellière S, Joannard B, Benderdouche M, Mingui A, Gits-Muselli M, Hamane S, et al. Emergence of difficult-totreat tinea corporis caused by *Trichophyton mentagrophytes* complex isolates, Paris, France. Emerg Infect Dis. 2022;28:224–8. https://doi.org/10.3201/eid2801.210810
- Siopi M, Efstathiou I, Theodoropoulos K, Pournaras S, Meletiadis J. Molecular epidemiology and antifungal susceptibility of *Trichophyton* isolates in Greece: emergence of terbinafine-resistant *Trichophyton mentagrophytes* type VIII locally and globally. J Fungi (Basel). 2021;7:419. https://doi.org/10.3390/jof7060419

- 8. Posso-De Los Rios CJ, Tadros E, Summerbell RC, Scott JA. Terbinafine resistant *Trichophyton indotineae* isolated in patients with superficial dermatophyte infection in Canadian patients. J Cutan Med Surg. 2022;26:371–6. https://doi.org/10.1177/12034754221077891
- Spivack S, Gold JAW, Lockhart SR, Anand P, Quilter LAS, Smith DJ, et al. Potential sexual transmission of antifungalresistant *Trichophyton indotineae*. Emerg Infect Dis. 2024;30:807–9. https://doi.org/10.3201/eid3004.240115
- Abdolrasouli A, Borman AM, Johnson EM, Hay RJ, Arias M. Terbinafine-resistant *Trichophyton indotineae* causing extensive dermatophytosis in a returning traveller, London, UK. Clin Exp Dermatol. 2024;49:635–7. https://doi.org/10.1093/ced/llae042

Correspondence: Andrew M. Borman, Mycology Reference Laboratory, UK Health Security, Science Quarter, Southmead Hospital, Bristol BS10 5NB, UK; email: andy.borman@nbt.nhs.uk

Identification and Characterization of Vancomycin-Resistant Staphylococcus aureus CC45/USA600, North Carolina, USA, 2021

Jennifer K. MacFarquhar, Anumita Bajpai, Teresa Fisher, Chad Barr, Alyssa G. Kent, Susannah L. McKay, Davina Campbell, Amy S. Gargis, Rocio Balbuena, David Lonsway, Maria Karlsson, Maroya Spalding Walters, D. Cal Ham, William A. Glover

Author affiliations: Centers for Disease Control and Prevention, Atlanta, Georgia, USA (J.K. MacFarquhar, A.G. Kent, S.L. McKay, D. Campbell, A.S. Gargis, R. Balbuena, D. Lonsway, M. Karlsson, M.S. Walters, D.C. Ham); North Carolina Department of Health and Human Services, Raleigh, North Carolina, USA (A. Bajpai, T. Fisher, W.A. Glover); Caldwell County Health Department, Lenoir, North Carolina, USA (C. Barr)

Vancomycin-resistant *Staphylococcus aureus* (VRSA) is a rare but serious public health concern. We describe a VRSA case in North Carolina, USA. The isolate from the case belonged to the USA600 lineage and clonal complex 45. No transmission was identified. Confirmed VRSA cases should include a thorough investigation and public health response.

n December 3, 2021, the Centers for Disease Control and Prevention (CDC) confirmed a vancomycin-resistant *Staphylococcus aureus* (VRSA) isolate from a resident of North Carolina, USA. That isolate represented the 16th confirmed VRSA case identified in the United States (1,2). Although no transmission was identified in previous cases, CDC recommends a public health response to each confirmed case because of the potential for transmission and the serious clinical implications of widespread vancomycin resistance in *S. aureus* (3).

The patient was a 55-year-old man with a history of diabetes mellitus, hypertension, arthritis, pulmonary disease, peripheral vascular disease, methicillinresistant S. aureus (MRSA), and vancomycin-resistant enterococci (VRE). The patient resided in a skilled nursing facility (SNF) for the 28 days before the incident specimen was collected. In the 60 days before specimen collection, the patient had acute care hospital (ACH) and SNF admissions, received care for a nonhealing foot wound at a wound care clinic (WCC), and received 5 antimicrobial agents, including vancomycin. The patient was in a private room and on contact precautions during all facility admissions for the 12 months before the positive VRSA identification. Cultures from the patient's nonhealing foot wound, which was suspected of being infected, yielded the incident specimen.

The suspect isolate underwent species confirmation, vancomycin resistance screening, and antimicrobial susceptibility testing (4) by the North Carolina State Laboratory for Public Health (Appendix, https://wwwnc.cdc.gov/EID/article/31/1/24-

1573-App1.pdf). CDC performed short-read whole-genome sequencing and genome assembly, staphylococcal cassette chromosome *mec* and protein A (*spa*) typing, multilocus sequence typing, and whole-genome multilocus sequence typing.

The confirmed VRSA isolate demonstrated resistance to vancomycin (MIC 64 μg/mL by gradient diffusion, 128 μg/mL by broth microdilution) (4). Whole-genome sequencing analysis identified the presence of *mecA* and *vanA* genes. The *vanA* gene is likely plasma-encoded on the basis of the similarity of its genomic context to other plasmid-encoded *vanA* genes in publicly available data. Typing results indicated the isolate was *spa* type t1081, staphylococcal cassette chromosome *mec* type V, and sequence type 45, belonging to the USA600 lineage and clonal complex 45 (CC45/USA600) (5) (Figure).

We conducted site visits to the ACH, WCC, and SNF that provided care to the patient during the 60 days before collection of the positive specimen. We identified minimal infection prevention and control gaps at the ACH and WCC; at the SNF, we observed inappropriate use or absence of personal protection equipment, low adherence to hand hygiene, poor wound care technique, inability to outline cleaning and disinfection protocols, and crowded/cramped spaces with minimal access to hand hygiene stations (e.g., lack of handwashing sinks and alcohol-based hand sanitizers). The SNF had no dedicated infection preventionist.

We defined contacts as persons having extensive or moderate interaction (3) with the patient or the patient's environment during the 60 days before the spec-

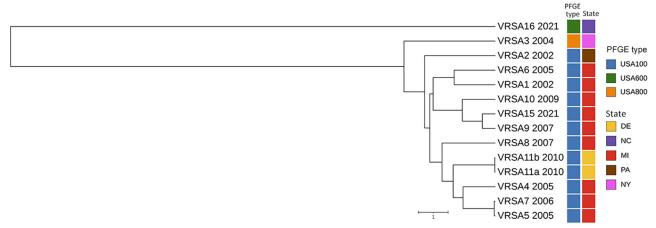

Figure. Whole-genome multilocus sequence typing for identification and characterization of VRSA, North Carolina, USA, 2021. Unweighted pair group method with arithmetic mean dendrogram shows the relationship of VRSA16 and previously sequenced VRSA genomes from US patients; sequence data for VRSA 12 (CC5/PFGE type unknown), VRSA 13 (CC30/USA1100), and VRSA 14 (CC5/USA100) were not available. Date of isolation (year), PFGE type (also known as USA type), and geographic location of each VRSA isolate are indicated. Scale bar indicates the whole-genome multilocus sequence typing allelic distance. PFGE, pulsed-field gel electrophoresis; VRSA, vancomycin-resistant *Staphylococcus aureus*.

imen collection date. We collected screening specimens from the nares, axilla, groin, and wounds (if present) of contacts using 1 ESwab (COPAN, https://www.copanusa.com) per site, with the exception of the axilla and groin, which could be combined. We identified 115 contacts: 83 staff from the ACH and WCC, 12 SNF staff, 16 SNF residents, and 4 patient household members. No ACH or WCC patient contacts were identified. We collected 228 specimens from 110 contacts: 83 ACH and WCC staff, 23 from the SNF (9 staff and 14 residents), and 4 household members. Among 224 screening specimens (109 nares, 109 axilla/groin, and 6 wound) that met acceptance criteria from 109 contacts, no VRSA was isolated. After 49 days in the ACH and beginning 1 week after completion of treatment for VRSA with meropenem and daptomycin, the patient had negative serial cultures over the next 3 weeks collected from the nares, axilla, groin, and wound and was discharged back to the SNF.

Since VRSA was identified in the United States in 2002, confirmed cases are uncommon. The case reported here is notable for its location in the southern United States and belonging to the globally distributed CC45. In contrast to prior VRSA cases (1,6) with strains primarily associated with healthcare (5), CC45 circulates in both healthcare facilities and community settings (7). Similar to prior cases (2), this patient had multiple underlying conditions and a history of MRSA and VRE, supporting the hypothesis that VRSA resulted from conjugal transfer of the *vanA* gene from VRE to MRSA (8).

As for other VRSA investigations (6), we did not identify transmission, which is notable here given the identified infection prevention and control gaps. One possible explanation for the lack of transmission is that MRSA isolates harboring the *vanA* gene (VRSA) may be less fit or less transmissible. At least 1 laboratory study showed reduced fitness of VRSA isolates after vancomycin exposure (9), which might have contributed to the lack of transmission here.

In conclusion, emergence of this unique VRSA strain highlights the potential for emergence of other novel transmissible strains. Although the lack of transmission is reassuring, continued vigilance and investigation for all confirmed cases is paramount given the potential for vancomycin resistance to emerge in different *S. aureus* lineages, thereby resulting in novel strains that are more fit and thus more transmissible.

Acknowledgments

We thank those who provided laboratory support, including Monica Jarvis, Thomas O. Ewing, Nadine Wilmott,

Thao Masters, Gillian A. McAllister, Stephen P. LaVoie, Alison Laufer Halpin, and the Genomic Sequencing Laboratory of the Biotechnology Core Facility Branch, Division of Core Laboratory Services and Response, Office of Laboratory Systems and Response, Centers for Disease Control and Prevention.

About the Author

Ms. MacFarquhar is a supervisory epidemiologist in the Career Epidemiology Field Officer Program with Centers for Disease Control and Prevention's Office of Readiness and Response. Her interests include surveillance and prevention of antimicrobial-resistant pathogens.

References

- Limbago BM, Kallen AJ, Zhu W, Eggers P, McDougal LK, Albrecht VS. Report of the 13th vancomycin-resistant Staphylococcus aureus isolate from the United States. J Clin Microbiol. 2014;52:998–1002. https://doi.org/10.1128/ JCM.02187-13
- US Centers for Disease Control and Prevention. Clinician brief: clinical laboratories' and infection preventionists' roles in the search for and containment of vancomycin-resistant Staphylococcus aureus [cited 2023 Oct 19]. https://www.cdc. gov/staphylococcus-aureus/hcp/clinical-overview
- Walters M, Lonsway D, Rasheed K, Albrecht V, McAllister S, Limbago B, et al. Investigation and control of vancomycinresistant Staphylococcus aureus: a guide for health departments and infection control personnel, 2015 update [cited 2023 Oct 19]. https://www.cdc.gov/staphylococcus-aureus/media/ pdfs/vrsa-investigation-guide-p.pdf
- Clinical and Laboratory Standards Institute. Performance standards for antimicrobial susceptibility testing, 33rd edition (M100-S33). Wayne (PA): The Institute; 2023.
- McDougal LK, Steward CD, Killgore GE, Chaitram JM, McAllister SK, Tenover FC. Pulsed-field gel electrophoresis typing of oxacillin-resistant *Staphylococcus aureus* isolates from the United States: establishing a national database. J Clin Microbiol. 2003;41:5113–20. https://doi.org/10.1128/ JCM.41.11.5113-5120.2003
- Cong Y, Yang S, Rao X. Vancomycin resistant *Staphylococcus aureus* infections: a review of case updating and clinical features. J Adv Res. 2019;21:169–76. https://doi.org/10.1016/j.jare.2019.10.005
- Effelsberg N, Stegger M, Peitzmann L, Altinok O, Coombs GW, Pichon B, et al. Global epidemiology and evolutionary history of *Staphylococcus aureus* ST45. J Clin Microbiol. 2020;59:e02198–20. https://doi.org/10.1128/JCM.02198-20
- Zhu W, Clark N, Patel JB. pSK41-like plasmid is necessary for Inc18-like vanA plasmid transfer from Enterococcus faecalis to Staphylococcus aureus in vitro. Antimicrob Agents Chemother. 2013;57:212-9. https://doi.org/10.1128/AAC.01587-12
- Foucault ML, Courvalin P, Grillot-Courvalin C. Fitness cost of VanA-type vancomycin resistance in methicillin-resistant *Staphylococcus aureus*. Antimicrob Agents Chemother. 2009;53:2354–9. https://doi.org/10.1128/AAC.01702-08

Address for correspondence: Jennifer K. MacFarquhar, Centers for Disease Control and Prevention, 1600 Clifton Rd NE, Mailstop H21-5, Atlanta, GA 30329-4018, USA; email: ghe0@cdc.gov