Article DOI: https://doi.org/10.3201/eid3102.240870

EID cannot ensure accessibility for supplementary materials supplied by authors.

Readers who have difficulty accessing supplementary content should contact the authors for assistance.

Infection by Tickborne Bacterium Candidatus Midichloria Associated with First Trimester Pregnancy Loss, Tennessee, USA

Appendix

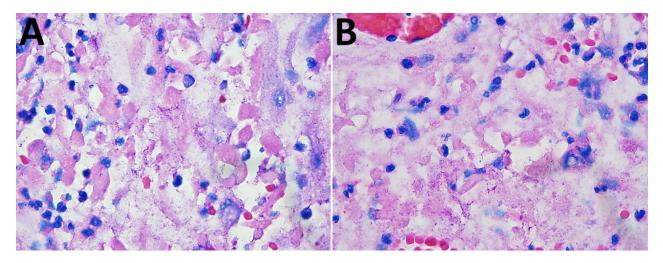

Appendix Figure. Giemsa special staining reveals darkly stained, small, intracellular rod-shaped structures within stromal fibroblasts and macrophages (A-B, 1000X under immersion oil).